Cytogenetic, Hematobiochemical, and Histopathological Assessment of Albino Rats (*Rattus norvegicus*) Fed on Gluten Extracts

Tajudeen Yahaya^{1*}, Esther Oladele², Ufuoma Shemishere³, Daniel Anyebe⁴, Haliru Abdullahi⁵, Maryam Lawal⁶, and Rufa³i Ahmad⁷

¹Department of Biological Sciences, Federal University Birnin Kebbi, Nigeria

²Biology Unit, Distance Learning Institute, University of Lagos, Nigeria

³Department of Biochemistry and Molecular Biology, Federal University Birnin Kebbi, Nigeria

⁴Department of Biochemistry and Molecular Biology, Federal University Birnin Kebbi, Nigeria

⁵Department of Biological Sciences, Federal University Birnin Kebbi, Nigeria

⁶Department of Biological Sciences, Federal University Birnin Kebbi, Nigeria

⁷Department of Biological Sciences, Federal University Birnin Kebbi, Nigeria

Abstract

Background: Literature shows that most of the information on the toxicity of gluten is generated from survey and observational studies, resulting in inconsistent outcomes and a decrease in the acceptability of gluten-rich foods. To determine gluten's safety, an in-depth *in vitro* and in *vivo* toxicological examination is required. This enables scientists to come up with ameliorative strategies if it turns out to have side effects, and consumers' trust can be restored.

Objectives: The objective of this study was to assess the toxicity of gluten extracts on albino rats (*Rattus norvegicus*).

Materials and Methods: twenty-four rats were randomly selected and divided into four groups, each comprising six rats. Group 1 (control) rats were fed on pellet feeds and groups 2, 3, and 4 were fed on daily dosages of 0.5, 1.0, and 1.5 g gluten extracts, respectively. The rats' body weights and reactions were observed for 90 days before blood samples were collected for hematobiochemical and micronucleus tests. Histopathological examinations of the liver and kidneys were also performed.

Results: There was no difference (P > 0.05) in body weight, blood glucose level, or micronuclei between the control and treated rats. The lymphocytes, alkaline phosphatase, alanine transaminase, total protein, and calcium ions of the test rats were all significantly (P < 0.05) altered but remained within the normal ranges. Other hematobiochemical parameters, including packed cell volume, hemoglobin, white and red blood cells, aspartate transaminase, albumin, sodium ions, potassium ions, chloride ions, and urea, revealed no marked changes. The treated rats' livers and kidneys showed no histopathological changes.

Conclusion: Gluten had no adverse effects on body weight, blood glucose level, genetic constitution, or histopathology in the treated rats. However, it altered hematobiochemical parameters, particularly the lymphocytes, alkaline phosphatase, alanine transaminase, total protein, and calcium ions. This suggests that prolonged consumption of gluten-containing diets can affect hematobiochemical parameters.

Keywords: Alkaline phosphatase; Gluten; Lymphocytes; Micronuclei; Sodium ion

1. Introduction

Gluten is a mixture of seed storage proteins present in grains such as wheat, rye, barley, and oats (Biesiekierski, 2017). It is composed mainly of gliadin (prolamin) and glutenin (glutelin), which are collectively called prolamins (Biesiekierski, 2017). Gliadin is soluble in alcohol, but glutenin is insoluble and plays an important role in baking (Yeonjae *et al.*, 2018). When properly hydrated and mixed, gluten in flour forms a threedimensional protein network that is used in baking to create viscoelastic dough and bread products (Laszkowska *et al.*, 2018; Niland and Cash, 2018). Gluten is also used as a food additive in desserts, pastas, and sauces, among other things (Laszkowska et al., 2018; Sfgates, 2018).

Cereals containing gluten such as wheat, barley, and oats, are staple foods all over the world (Shewry, 2009). Wheat, in particular, is the main source of food for about 40% of the people in the world (Giraldo *et al.*, 2019; Grote *et al.*, 2021). In some parts of the world, people prefer wheat to rice (Yeonjae *et al.*, 2018). In Nigeria, wheat is the third most consumed grain after corn and rice (Lyddon, 2022). Global annual wheat production is about 750 million tons (OECD/FAO, 2019). In 2019, world cereal production was over 2700 million tons, of which wheat, maize, and barley accounted for the majority of the harvests (FAO, 2019).

Licensed under a Creative Commons	*Corresponding Author: yahayatajudeen@gmail.com
Attribution-NonCommercial 4.0 International License	©Haramaya University, 2024
	ISSN 1993-8195 (Online), ISSN 1992-0407(Print)

Wheat and other cereals have several dietary components that can help alleviate undernutrition, micronutrient malnutrition, and overnutrition (Poole *et al.*, 2020). Cereals are important sources of carbohydrates, protein, vitamins, and phytochemicals (Shewry and Hey, 2015). There is a proven link between the fiber content of cereals and reduced risks of heart disease, diabetes, and cancer (Shewry and Hey, 2015).

Unfortunately, there is an age-old controversy concerning the safety of gluten. According to Navarro et al. (2017), Giménez et al. (2019), Tanveer and Ahmed (2019), and Antvorskov et al. (2018), the gliadins and glutenins in gluten are immunogenic and can cause allergies as well as intestinal and coeliac disease and type 1 diabetes in susceptible people. In contrast, some studies, including Nevrinck et al. (2012), Lebwohl et al. (2017), and Yahaya et al. (2020a), have reported the nontoxicity of gluten. In addition, a few studies, including Sapone et al. (2016) and Freeman (2018), cautioned that nutritional plans lacking gluten-rich foods may cause malnutrition and exposure to heavy metals. These contrasting results show that the safety of gluten has not been ascertained, and this is fast eroding the confidence of consumers.

In Nigeria, over 100 thousand cases of gluten intolerance are recorded annually, which has resulted in the reduced acceptability of gluten containing foods such as bread and a popular local food called amala (NIFST, 2023). However, there is scarcity of documented information in the country to suggest that consumption of wheat causes gluten intolerance. Thus, in-depth toxicological examinations (both in vivo and in vitro) of gluten are imperative in order to create ameliorative strategies if it is discovered to have harmful effects. This will go a long way towards restoring consumers' trust in gluten-containing diets and, by extension, boosting the production and marketing of gluten-containing cereals. This study, therefore, was conducted to investigate the effects of gluten on body weight, hematobiochemical parameters, cytogenetics, and histopathology in albino rats (Rattus norvegicus). Hematobiochemical parameters are sensitive to various stressors and thus are good indicators of health (Abdullah et al., 2022). Cytogenetic aberrations are a biomarker for early effects that indicate the cell or organism has undergone chromosomal damage as a result of exposure to an external mutagenic or carcinogenic agent (García Sagredo, 2011). Histopathology is an important part of animal model studies because it gives morphologic context to in vivo, molecular, and biochemical data (Knoblaugh et al., 2018).

2. Materials and Methods

2.1 Description of Study Site

This study was carried out in Birnin Kebbi, the capital city of Kebbi State, northwestern Nigeria. The state can be located on latitude 12°21 'N and longitude 4°36'E (Ajala *et al.*, 2019). The neigbouring states to Kebbi State are Katsina and Zamfara States on the west, Sokoto State on the northern part, and Niger State on the south. The eastern parts of the state are bordered by the Niger and Benin Republics. The indigenous people of the state comprises of Hausa, Fulani, and Zuru and has setlers like Yoruba, Igbo, Nupe, and some other tribes. The indigenous people of the state are predominantly farmers and animal breeders and are known in the country for cereal production. Wheat, corn, and rice are among the cereals that are planted and consumed in large quantities by the residents of the state. Considering the controversy surrounding the safety of gluten-rich foods such as wheat, it is imperative to evaluate the toxicity of gluten so as to advise consumers in the state appropriately.

2.2. Source and Management of Experimental Animals

The guidelines for the care and use of animals in research and teaching issued by the Animal Ethics Committee of the Federal University Birnin Kebbi, Nigeria, were followed in this study. Twenty-four (24) mixed-sex albino rats (*Rattus norvegicus*) aged 55 days, with a mean weight of 195 ± 2 g, were purchased from the Department of Biological Sciences, Federal University Birnin Kebbi, in October 2021. The rats were kept in metal cages and had free access to water and commercial pellet rat chow from the Vital Feed Industry, Lagos. Normal weather conditions were maintained at an ambient temperature of 28 ± 4 °C. Before starting the experiment, the rats were given a two-week acclimatization period.

2.3. Source and Extraction of Gluten

The procedures of Bathula *et al.* (2018) were followed to extract gluten from wheat purchased in June 2021 from Birnin Kebbi Central Market. The wheat grains were milled into powder using a mortar and pestle. One hundred grams (100 g) of the wheat flour were scooped into 70 ml of water and left to stand for one hour. The dough was washed under running water to remove starch and impurities in order to obtain pure gluten, characterized by its viscoelasticity. The extracted gluten was broken into small fragments with a mortal and pestle, air-dried, ground, and kept in a desiccator prior to use.

2.4. Treatments and Experimental Design

The twenty-four (24) rats were randomly divided into four groups of six (6) each. The control rats in group one were fed only pellet feed, while groups two, three, and four were daily administered (orally) 0.5, 1.0, and 1.5 g of gluten extract, respectively. The rats' body weights, blood glucose levels, and overall reactions were tracked for 90 days before blood samples were obtained for hematological, hepatic, and renal functions and cytogenetic tests. Histopathological examinations of the rats' liver and kidney tissues were also performed.

2.5. Blood and Tissue Sample Collection

Office pins were used to hold each rat to a work bench. A 5-ml syringe and a 20-gauge needle were used to draw 2.5 ml of blood through a cardiac puncture into ethylenediamine tetraacetic acid (EDTA) bottles. The rats were thereafter sacrificed by cervical dislocation to collect their livers and kidneys for histopathological examinations. The liver and kidneys are selected because they are the primary target of toxins as they process all substances ingested, especially the liver.

2.6. Body Weight Measurement

A digital weighing balance [KERN (EMB), Germany] was used to measure the rats' body weights at the beginning of the experiment. Throughout the experiment, measurements were taken in the morning at five-day intervals.

2.7. Blood Glucose Level Measurement

The fasting blood glucose of the rats was measured using the Fantastik-Accu Glucose Meter (IVD version 180705-1), as described by Yahaya (2017). A drop of blood was drawn from each rat and placed on a test strip. The strip was put into the glucose meter, which displayed the reading in milligrams per deciliter (mg dL⁻¹).

2.8. Hematological Tests

The hematological tests were carried out following the procedures used by Yahaya *et al.* (2020b). A blood analyzer (Sysmex auto-analyzer model XP-300) was used to measure blood parameters like the packed cell volume (PCV), hemoglobin (Hb), white blood cells (WBC), red blood cells (RBC), and lymphocytes (LYM).

2.9. Hepatic Function Tests

The hepatic (liver) function tests were conducted as detailed by Yahaya et al. (2020b). The blood samples were left to clot at room temperature, after which the clots were removed by centrifuging the sample for 10 minutes at 2000 x g. The supernatant (serum) obtained was poured into a pre-washed polypropylene tube and used to determine the liver enzymes, including alanine transaminase (ALT), aspartate transaminase (AST), alkaline phosphatase (ALP), albumin (ALB), and proteins. Alanine transaminase, AST, and ALP were estimated ultraviolet, colorimetric. bv and spectrophotometric methods at 546 nm, respectively, while the biuret method and bichromatic digital endpoints were used to estimate total proteins and ALB, respectively.

2.10. Renal Function Tests

The renal (kidney) function tests were determined from the blood serum, as outlined by Yahaya *et al.* (2019). The serum sodium (Na⁺), potassium (K⁺), chlorine (Cl⁻¹), calcium (Ca²⁺), and urea levels were measured using an autoanalyzer (SKU: SM100).

2.11. Micronucleus Assay

The micronucleus test was conducted in accordance with the OECD Guidelines (2007). Two (2) mL of saline solution were used to collect bone marrow from the femur of each rat. The bone marrow was centrifugated for 7 minutes after which 10 μ L of bone marrow or blood was placed on three slides per rat. The slides were fixed in absolute methanol for 15 minutes, airdried, and stained with 10% Giemsa. The slides were washed with distilled water and allowed to dry. A digital microscope was used to view the slides for nuclear abnormalities (NAs) at a magnification of 1000. A total of 3000 erythrocytes were scored per rat (1000 erythrocytes per slide).

2.12. Histopathological Analysis

The histopathogical examinations were done as conducted by Yahaya *et al.* (2020a). Liver and kidney tissue samples (5 mm thick) were fixed in 10% formal saline for 8 hours. After dehydration in different alcohol concentrations (100%, 85%, and 65%), the tissues were hardened in molten wax. Remaining alcohol and wax were removed using various xylene concentrations. The embedded tissues were attached to a wooden block and sections were detached with a 20% alcohol solution. Following warm water treatment, the sections adhered to microscopic slides. The slides were stained with hematoxylin and eosin for examination under a light microscope.

2.13. Statistical data analysis

All analyses were conducted using the Statistical Package for Social Science (SPSS) version 21 for Windows. For the micronucleus test, data were presented as mean \pm standard error, and for the blood glucose level, body weight, hematological, hepatic, and renal function tests, data were presented as mean \pm standard deviation. The differences between the treated and control groups were determined using analysis of variance (ANOVA). A probability level at P \leq 0.05 was chosen as the statistical significance level.

3. Results

3.1. Effects of Gluten on Body Weight, Blood Glucose Levels, and Hematological Parameters

The body weights, blood glucose levels, and hematological parameters of rats administered gluten extracts are shown in Table 1. There were no significant ($P \ge 0.05$) differences between the treated and control groups regarding body weights and blood glucose levels. With the exception of lymphocytes (LYM), there were no significant ($P \ge 0.05$) differences between the blood parameters of the control and treated groups (see also supplementary Tables 1–3).

Conc (g)	Body weight (g)		Blood glucos	e (mmol L ⁻¹)	Haematological	Parameters			
	Initial	Final	Initial	Final	PCV (L L ⁻¹)	Hb (g dL ⁻¹)	WBC (mc mm ⁻³)	RBC (mc mm ⁻³)	LYM (c μ L ⁻¹)
Control	199.33±6.86	207.41±3.86	5.05 ± 0.08	5.02 ± 0.03	0.26 ± 0.01	11.22 ± 2.19	14.23 ± 6.30	5.20 ± 0.98	63.32 ± 5.41
0.5	198.33±6.09	210.51 ± 5.41	5.22 ± 0.12	5.13 ± 0.07	0.27 ± 0.03	12.87 ± 0.57	14.57 ± 6.17	5.76 ± 0.51	$71.62 \pm 2.24^{*}$
1.0	197.00±3.29	209.32±4.26	5.17 ± 0.05	5.22 ± 0.09	0.27 ± 0.03	12.08 ± 0.98	14.00 ± 4.08	5.63 ± 0.56	$72.98 \pm 3.95^*$
1.5	198.15±3.54	208.43±3.71	5.22 ± 0.17	5.14 ± 0.08	0.26 ± 0.02	11.15 ± 1.53	13.72 ± 2.84	5.57 ± 0.67	$72.18 \pm 3.17^*$

Table 1. Body weights, blood glucose levels, and hematological parameters of rats treated with gluten extracts.

Note: The values were expressed as mean \pm standard deviation (n = 6); values with an asterisk (*) in the row are statistically different from the control at P \leq 0.05 (ANOVA); PCV Stands for packed cell volume; Hb represents hemoglobin; WBC indicates white blood cells; RBC denotes red blood cells; and LYM is short for lymphocytes.

Table 2. Hepatic and renal function parameters of rats treated with gluten extracts.

Conc (g)	Liver Function	n Parameters				Renal Function I	Parameters			
	ALP (U L-1)	AST (U L-1)	ALT (U L-1)	TP (g dL-1)	ALB (g dL-1)	Na+ (mEq -1)	K+ (mmol -1)	Cl- (mEq -1)	Urea (mg dl-1)	$Ca^{2+}(mmol^{-1})$
Control (0)	21.00±1.00	11.71±1.4	13.00±1.02	7.00 ± 1.00	4.07±1.3	140.17±1.2	4.15±0.2	102± 1.4	3.05 ± 0.2	76.5 ± 6.5
0.5	17.67±2.52*	12.69±2.52	$07.67 \pm 3.06^{*}$	8.43±2.41*	4.13±1.15	140.17 ± 1.47	4.05 ± 0.34	102.83 ± 1.47	3.03 ± 0.53	71.67 ± 8.64
1.0	15.33±2.43*	11.65±1.53	07.33±1.53*	$7.80 \pm 1.72^{*}$	4.06±1.23	136.17 ± 11.20	4.05 ± 0.33	103.00 ± 1.41	2.93 ± 0.47	82.50 ± 8.12
1.5	15.81±2.61*	11.81±1.31	$07.45 \pm 1.01^*$	$8.02 \pm 1.20^{*}$	4.10±1.11	142.33 ± 2.07	4.07 ± 0.23	102.83 ± 1.17	3.02 ± 0.37	$66.50 \pm 7.87^*$

Note: The values were expressed as mean \pm standard deviation (n = 6); values with an asterisk (*) in the columns are statistically different from the control at $p \leq 0.05$ (ANOVA); ALP = Alkaline phosphatase; AST = Aspartate transaminase; ALT = Alanine transaminase; TP = Total protein; ALB = Albumin; Na⁺ = Sodium ion; K⁺ = Potassium ion; Cl = Chloride ion; Ca²⁺ = Calcium.

3.2. Effects of Gluten on Hepatic and Renal Functions

Table 2 reveals the hepatic and renal function parameters of gluten-fed and control rats. Regarding the hepatic function, the treated groups' alkaline phosphatase (ALP) and alanine transaminase (ALT) levels were significantly ($P \le 0.05$) lower; total protein (TP) levels were significantly ($P \le 0.05$) higher; and aspartate transaminase (AST) and albumin (ALB) levels were unaffected ($P \ge 0.05$). There were no significant ($P \ge 0.05$) changes in the renal functions of the treated rats, except for the Ca^{2+} of the rats treated with 1.5 g of the extract. For more details, see supplementary Tables 4 and 5.

3.3. Genotoxic Effects of Gluten

Table 3 and supplementary Table 6 depict the micronuclei and nuclear abnormalities observed in the gluten-treated and control rats. There were no significant differences (P > 0.05) between the rats that were treated and the rats that were not. All groups had micronuclei and nuclear abnormalities (Figure 1a–d).

Table 3. Micronuclei and nuclear aberrations in the rats treated with gluten extracts.

Conc (g)	Total cell examined	micronucleus	Nuclear aberration
Control	3000	5.33±0.84	6.50±3.21
0.5	3000	5.33 ± 0.88	6.44±3.20
1.0	3000	6.67 ± 0.67	6.33±5.96
1.5	3000	6.33±1.45	6.40 ± 4.09

Note: The values were expressed as mean \pm standard errors (n = 6); values without an asterisk (*) in the columns are statistically not different from the control at $P \leq 0.05$ (ANOVA).

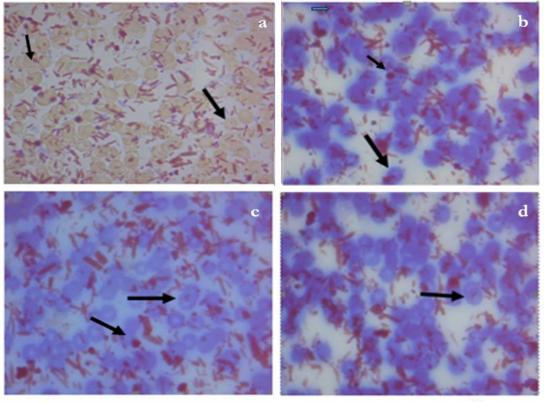

🔶 20 μm 🗲

Figure 1. Photomicrograph of blood cells of rats treated with gluten extracts. Control rats showing micronuclei (a), rats fed 0.5 g of gluten extract showing micronuclei (b), rats fed 1.0 g of gluten extract showing micronuclei (c), and rats fed 1.5 g of gluten extract showing micronuclei (d) x 100.

3.4. Histopathological Effects of Gluten

Figure 2a-h show the effects of gluten extracts on the kidney and liver tissues of the treated rats. Compared

to the kidneys and livers of the control rats, the kidneys and livers of the treated rats did not show any changes in histology.

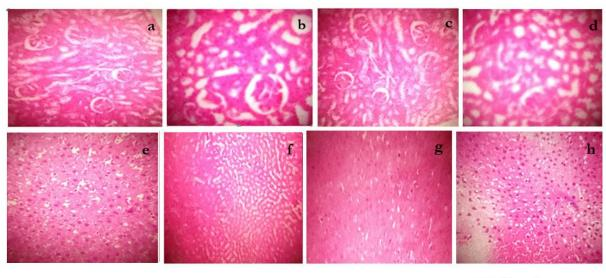

→ 4.0 µm ┥

Figure 2. Photomicrographs of kidney and liver tissues of rats fed gluten extracts (x100). Kidneys of control rats showing normal glomeruli (a), kidneys of rats fed 0.5 g of gluten extract showing normal glomeruli (b), kidneys of rats fed 1.0 g of gluten extract showing normal glomeruli (c), kidneys of rats fed 1.5 g of gluten extract showing normal glomeruli (d), livers of control rats showing normal hepatocytes (e), liver of rats fed 0.5 g of gluten extract showing normal hepatocytes (g), livers of rats fed 1.5 g of gluten extract showing normal hepatocytes (g), livers of rats fed 1.5 g of gluten extract showing normal hepatocytes (g), livers of rats fed 1.5 g of gluten extract showing normal hepatocytes (h).

4. Discussion

The non-significant body weight change of the treated rats compared to the control rats suggests that gluten may not have an adverse effect on body weight. Gluten is a protein compound that is low in carbohydrates, and documented evidence suggests that low-carbohydrate diets can reduce fat mass for up to six months (Wylie-Rosett et al., 2013; Barber et al., 2021). The rats in the current study were treated for three months, a duration that falls within the stated period during which lowcarbohydrate diets are effective against weight gain. Consistent with Silva et al. (2020), our findings align with their cross-sectional study, which demonstrated no impact of gluten on body weight. Metwally and Farahat (2015) also found no difference in body weight between birds fed different gluten diets and the control group. However, the result contrasts with that of Freire et al. (2016), who found that gluten increases adiposity and, as a result, body weight in some gluten-fed animals. Furthermore, You et al. (2020) discovered a link between gluten consumption and obesity in a cross-sectional study involving 28 countries from both developed and developing countries. After 6 months, the efficacy of low-carbohydrate diets in maintaining body weight declines, and gluten may contribute to body weight gain by disrupting metabolism and providing excess energy (Barber et al., 2020; You et al., 2020). Therefore, studies that report weight gain may have a longer duration. It is important to consider additional factors that have been highlighted in relevant studies. For instance, the study by Jonson et al. (2015) indicates that gluten inhibits the binding of leptin to its receptor, which could potentially impact body weight.

Furthermore, Zong *et al.* (2020) suggest that glutencontaining foods often have a high carbohydrate content, which can also influence weight. Therefore, it is crucial to take into account these facts and their potential effects when examining the relationship between gluten consumption and body weight.

The non-significant differences in blood glucose levels between the control and treated rats further demonstrate gluten's non-toxicity. Gluten prolamin fraction regulates blood glucose by enhancing insulin synthesis or sensitivity in various organs (Nishizawa et al., 2009). It also raises the expression of the adiponectin gene and thus its concentration, which prevents the accumulation of glucose in the blood by increasing fat metabolism in tissues (Nishizawa et al., 2009). The findings of the current study are consistent with Hansen et al. (2018), who found no variations in blood glucose levels between gluten-free and glutencontaining diets. In addition, Shetty et al. (2020) found no influence on blood glucose levels in mice fed a gluten-containing diet. Furthermore, Metwally and Farahat (2015) found no significant changes in blood glucose levels in birds fed on maize, wheat, or rice gluten. In a meta-analysis of gluten's effects, those who consumed the most gluten-containing foods had reduced incidences of type 2 diabetes and mortality (Mellen et al., 2008). This implies that gluten has no negative impact on blood glucose levels.

Although the lymphocytes (a hematological parameter) and ALP, ALT, and TP (liver enzymes) of the treated rats were significantly altered, their values remained within normal limits. Generally, a low-calorie diet like that of a gluten-rich diet may cause transient

changes in the liver enzymes observed in the current study (Gasteyger et al., 2008). The increase observed in the lymphocytes of the treated rats suggests immune cells' reaction to an infection or inflammation (Hamad and Mangla, 2021). Gluten may act as a probiotic, according to Neyrinck et al. (2012) and Tojo et al. (2014), promoting the growth of beneficial gut bacteria such as bifidobacteria. This suggests that the treated rats' elevated lymphocyte numbers could represent a reaction to the increased gut bacteria. Protein levels that were elevated in the treated rats could indicate malnutrition or mineral deficiencies (NHS, 2018). Malnutrition can also be indicated by a rise in ALT and a reduction in ALP (Ray et al., 2017; Karajibani et al., 2021). This suggests that gluten consumption may result in mineral or nutrient malabsorption. However, a study is needed to ascertain this claim. The current study's findings are consistent with those of Yahaya et al. (2020a), who reported insignificant changes in hematological parameters and changes in liver enzymes within normal ranges in some gluten-fed rats. Metwally and Farahat (2015) also reported changes within normal ranges of some liver enzymes, total protein, albumin, and globulin in birds fed on rice, corn, or wheat gluten diets. Furthermore, Dinani et al. (2020) found that rice gluten had no negative effect on the hemato-biochemical profile of broiler chicks.

The micronuclei test revealed that both the control and treated rats had some micronuclei abnormalities, with no significant difference between both groups of rats. This shows that gluten consumption was not the cause of the cytogenetic abnormalities identified in the treated groups. Unfortunately, there is a paucity of documented studies available for comparison to the current study in terms of cytogenetic effects. Meanwhile, the histopathological examinations of the rats further demonstrate that gluten may be harmless, as the treated rats' kidneys and livers exhibit no histological alterations when compared to the control rats. Gluten is a protein that also contains some quantities of vitamins and minerals that protect and repair tissues (Kumar, 2011; Rosell, 2012). This finding is consistent with that of Yahaya et al. (2020a), who found no histological changes in the livers and kidneys of rats fed gluten-containing diets. Lebwohl et al. (2017) also reported that long-term consumption of gluten by some adult humans did not induce any cardiac tissue damage. Also, neither Viljamaa et al. (2005) nor Guidetti et al. (2001) found a link between a gluten diet and a higher risk of autoimmune diseases.

5. Conclusion and Recommendations

The results of this study have demonstrated that gluten has no significant adverse effects on body weight, blood glucose levels, hematological, hepatic, and renal function parameters, as well as the histology of rats. The lymphocytes, alkaline phosphatase, alanine transaminase, total protein, and calcium ions of the test rats were all altered (P < 0.05) but remained within the normal ranges. This implies that gluten-rich diets may not have toxic effects on human systems. However, the altered proteins, alkaline phosphatase, and alanine transaminase are signs of mineral or nutrient deficiency. This suggests that long-term gluten consumption may result in mineral and vitamin malabsorption; however, further studies are required to verify this assertion. The results also imply that prolonged consumption of gluten-containing diets without breaks should be avoided.

6. Acknowledgements

We would like to acknowledge the contributions of the staff of the Department of Biological Sciences, Federal University Birnin Kebbi, Nigeria.

Ethical Statement

This study was conducted in accordance with the ethical standards of the European and German Animal Welfare legislation, declaration principles set out by Helsinki and the National Institutes of Health guidelines for care and use of animals in research. All protocols were approved by the local ethics committee of the Federal University Birnin Kebbi, Nigeria (regulation CEE 86/609).

6. References

- Abdullah, S., Naguib, M., Salah El-Din, A.E., Alaa El-Din, H. and Sayed, A.E. 2024. Hematobiochemical and histopathological alterations in Nile Tilapia (*Oreochromis niloticus*) exposed to ethidium bromide: The protective role of Spirulina platensis. *Aquaculture and Fisheries*, 9(1): 93–103. https://doi.org/10.1016/j.aaf.2022.01.006.
- Antvorskov, J.C., Halldorsson, T.I., Josefsen, K., Svensson, J., Granström, C., Roep, B.O., Olesen, T.H., Hrolfsdottir, L., Buschard, K. and Olsen, S.F. 2018. Association between maternal gluten intake and type 1 diabetes in offspring: National prospective cohort study in Denmark. *British Medical Journal*, 362: 35– 47. https://doi.org/10.1136/bmj.k3547.
- Barber, T.M., Hanson, P., Kabisch, S., Pfeiffer, A. and Weickert, M.O. 2021. The low-carbohydrate diet: Short-term metabolic efficacy versus longer-term limitations. *Nutrients*, 13(4): 1187. https://doi.org/10.3390/nu13041187.
- Bathula, S.R., Ravishankar, B.V. and Gullaya, P.B. 2018. Extraction of gluten from food material. *Medcrave Online Journal of Proteomics* and Bioinformatics, **7**(3): 199–204. http://dx.doi.org/10.15406/mojpb.2018.07. 00234.
- Biesiekierski, J.R. 2017. What is gluten? Journal of Gastroenterology and Hepatology, 1: 7881. https://doi.org/10.12691/ijcd-6-2-2.

- Dinani, O.P., Tyagi, P.K., Tyagi, J.S., Bhanja, S.K. and Rokade, J.J. 2020. Effect of feeding rice gluten meal with and without enzymes on hematobiochemical profile of broiler chickens. *Veterinary World*, 13(10): 2062–2069. https://doi.org/10.14202/vetworld.2020.20 62-2069.
- FAO (Food and Agricutural Organization) 2019. World food situation: FAO cereal supply and demand brief. Available at http://www.fao.org/worldfoodsituation/csd b/en/. Accessed on 26/09/2021.
- Freeman, H.J. 2018. Adverse effects of gluten-free diets. *International Journal of Celiac Disease*, 6(3): 71–73. http://dx.doi.org/10.12691/ijcd-6-3-7.
- Freire, R.H., Fernandes, L.R., Silva, R.B., Coelho, B.S., de Araújo, L.P. and Ribeiro, L.S. 2016. Wheat gluten intake increases weight gain and adiposity associated with reduced thermogenesis and energy expenditure in an animal model of obesity. *International Journal of Obesity*, 40(3): 479–486. https://doi.org/10.1038/ijo.2015.204.
- García Sagredo, J.M. 2011. Biomarcadores citogenéticos como indicadores de la salud [Cytogenetic biomarkers and health status]. Anales de la Real Academia Nacional de Medicina, 128(4): 705–721. https://pubmed.ncbi.nlm.nih.gov/23350312 /.
- Gasteyger, C., Larsen, T.M., Vercruysse, F. and Astrup, A. 2008. Effect of a dietaryinduced weight loss on liver enzymes in obese subjects. *American Journal of Clinical Nutrition*, 87(5): 1141–1147.

https://doi.org/10.1093/ajcn/87.5.1141.

- Giménez, E., Solano, C., Piñana, J.L., Poch, M., Mateo, E., Albert, E., Hernández-Boluda, J.C., Amat, P., Remigia, M.J., Pérez, A. and Navarro, D. 2019. Failure of cytomegalovirus-specific CD8+ T cell levels at viral DNAemia onset to predict the eventual need for preemptive antiviral therapy in allogeneic hematopoietic stem cell transplant recipients. *Journal of Infectious Diseases*, 219(9): 1510–1512. https://doi.org/10.1093/infdis/jiy746.
- Giraldo, P., Benavente, E. and Manzano-Agugliaro, F. 2019. Worldwide research trends on wheat and barley: A bibliometric comparative analysis. *Agronomy*, 9: 352–370. https://doi.org/10.3390/agronomy9070352.
- Guidetti, C.S., Solerio, E., Scaglione N., Aimo G. and Mengozzi, G. 2011. Duration of gluten exposure in adult coeliac disease does not correlate with the risk for autoimmune disorders. *Gut*, 49: 502–505. http://dx.doi.org/10.1136/gut.49.4.502.

- Hamad, H. and Mangla, A. 2021. Lymphocytosis. Pp 1. In: StatPearls [Internet]. Treasure island (FL): StatPearls publishing; 2021. Available at https://www.ncbi.nlm.nih.gov/books/NBK 549819/.
- Hansen, D.V., Hanson, J.E. and Sheng, M. 2018. Microglia in Alzheimer's disease. The *Journal* of *Cell Biology*, 217(2): 459–472. https://doi.org/10.1083/jcb.201709069.
- Jönsson, T., Memon, A.A., Sundquist, K., Sundquist, J., Olsson, S., Nalla, A., Bauer, M. and Linse, S. 2015. Digested wheat gluten inhibits binding between leptin and its receptor. *BMC Biochemistry*, 16: 148–159. https://doi.org/10.1186/s12858-015-0032-y.
- Karajibani, M., Montazerifar, F., Hosseini, R., Suni, F., Dashipour, A.R. and Fadaaeimokhtarkanlo, M. 2021. The relationship between malnutrition and liver enzymes in hospitalized children in Zahedan: A case-control study. *Journal of Research in Medical Science*, 23(1): e102994.

http://dx.doi.org/10.5812/zjrms.102994.

- Knoblaugh, S.E., Hohl, T.M. and La Perle, K. 2018. pathology principles and practices for analysis of animal models. *ILAR Journal*, 59(1): 40–50. https://doi.org/10.1093/ilar/ilz001.
- Kumar, P., Yadava, R.K., Gollen, B., Kumar, S., Verma, R.K. and Yadav, S. 2011. Nutritional contents and medicinal properties of wheat: A review. *Life Sciences and Medicine Research*, 22: 1– 10. http://astonjournals.com/manuscripts/Vol2 011/LSMR-22_Vol2011.pdf.
- Laszkowska, M., Mahadev, S., Sundström, J., Lebwohl, B., Green, P., Michaelsson, K. and Ludvigsson, J.F. 2018. Systematic review with meta-analysis: The prevalence of coeliac disease in patients with osteoporosis. *Alimentary Pharmacology and Therapeutics*, 48(6): 590–597.

https://doi.org/10.1111/apt.14911.

- Lebwohl, B., Cao, Y., Zong, G., Hu, F.B., Green, P.H.R., Neugut, A.I., Rimm, E.B., Sampson, L., Dougherty, L.W., Giovannucci, E., Willett, W.C., Sun, Q. and Chan, A.T. 2017. Long term gluten consumption in adults without celiac disease and risk of coronary heart disease: prospective cohort study. *British Medical Journal*, 357: 1892–1899. https://doi.org/10.1136/bmj.j1892.
- Lyddon, C. 2022. Focus on Nigeria. Available at https://www.worldgrain.com/articles/17302-focus-on-nigeria. Accessed on 15 May 2023.
- Mellen, P.B, Walsh, T.F. and Herrington, D.M. 2008. Whole grain intake and cardiovascular disease: a meta-analysis. *Nutrition, Metabolism* and Cardiovascular Disease, 18: 283–290.

https://doi.org/10.1016/j.numecd.2006.12.0 08.

- Metwally, A. and Farahat, M. 2015. Nutritive value and feeding of rice gluten meal in broiler chickens. *Research Opinion in Animal and Veterinary Sciences*, 5(11): 443–451. http://www.roavs.com/.../443-451.pdf.
- Navarro, R., Pérez, C.E., Mora-Rodríguez, R., de la Cruz-Sánchez, E., González-Badillo, J.J., Sánchez-Medina, L. and Pallarés, J.G. 2017. Time course of recovery following resistance training leading or not to failure. *European Journal of Applied Physiology*, 117(12): 2387– 2399. https://doi.org/10.1007/s00421-017-3725-7.
- Neyrinck, A.M., Van Hée, V.F., Piront, N., De Backer, F., Toussaint, O., Cani, P.D. and Delzenne, N.M. 2012. Wheat-derived arabinoxylan oligosaccharides with prebiotic effect increase satietogenic gut peptides and reduce metabolic endotoxemia in diet-induced obese mice. *Nutrition and Diabetes*, 2(1): e28. https://doi.org/10.1038/nutd.2011.24.
- NHS (National Health Services) 2018. Total protein test. Available at https://www.nhs.uk/conditions/totalprotein-test/. Accessed on 02/10/2021.
- NIFST (Nigerian Institute of Food Science and Technology). 2023. On the growing concern about gluten intolerance among Nigerians vs the interest of local farmers and processors; Don't miss the point. Available at https://nifst.org/on-the-growing-concernabout-gluten-intolerance-among-nigeriansvs-the-interest-of-local-farmers-andprocessors-dont-miss-the-point/. Accessed on 15/05/2023.
- Niland, B. and Cash, B.D. 2018. Health benefits and adverse effects of a gluten-free diet in nonceliac disease patients. *Gastroenterology and Hepatology*, 14(2): 82–91. https://www.ncbi.nlm.nih.gov/pmc/articles /PMC5866307/.
- Nishizawa, N., Togawa, T., Park, K.O., Sato, D., Miyakoshi, Y., Inagaki, K., Ohmori, N., Ito, Y. and Nagasawa, T. 2009. Dietary Japanese millet protein ameliorates plasma levels of adiponectin, glucose, and lipids in type 2 diabetic mice. *Bioscience, Biotechnology, and Biochemistry*, 73(2): 351–360. https://doi.org/10.1271/bbb.80589.
- OECD (Organisation for Economic Co-operation and Development) (2007). OECD principles and guidelines for access to research data. Available at https://www.oecd.org/sti/inno/38500813.p df. Accessed on 02/07/2021.
- OECD/FAO (Organisation for Economic Cooperation and Development/Food and

Agricultural Organization) 2019. OECD-FAO agricultural outlook. Paris: OECD agriculture statistics. Available at https://www.oecd.org/agriculture/oecd-faoagricultural-outlook-2019/. Accessed on 2 May 2022.

- Poole, N., Donovan, J. and Erenstein, O. 2020. Agrinutrition research: revisiting the contribution of maize and wheat to human nutrition and health. *Food Policy*, 10: 51–76. https://doi.org/10.1016/j.foodpol.2020.101 976.
- Ray, C.S., Singh, B., Jena, I., Behera, S. and Ray, S. 2017. Low alkaline phosphatase (ALP) in adult population an indicator of zinc (Zn) and magnesium (Mg) deficiency. *Current Research in Nutrition and Food Science*, 5(3): 347–352. https://dx.doi.org/10.12944/CRNFSJ.5.3.2 0.
- Rosell, C.M. 2012. Breadmaking. 2nd ed. Woodhead publishing. Cambridge, UK. Pp. 687–710.
- Sapone, A., Bai, J.C., Ciacci, C., Dolinsek, J., Green, P.H.R. and Hadjivassiliou, M. 2012. Spectrum of gluten-related disorders: consensus on new nomenclature and classification. BMC Medicine, 10: 13. https://doi.org/10.1186/1741-7015-10-13.
- Sfgate 2018. Additives that have gluten. Available at https://healthyeating.sfgate.com/additives-gluten-8660.html. Accessed on 02/02/2021.
- Shetty, R., Rai, M., Chandrashekar, R. and Kalal, B.S. 2020. Diabetogenic effect of gluten in Wistar albino rats: A preliminary preclinical screening. *Medicine and Pharmacy Reports*, 93(1): 47–52. https://doi.org/10.15386/mpr-1373.
- Shewry, P.R. 2009. Wheat. Journal of Experimental Botany, 60(6): 1537–1553. https://doi.org/10.1093/jxb/erp058.
- Shewry, P.R. and Hey, S.J. 2015. The contribution of wheat to human diet and health. *Food and Energy Security*, 4(3): 178–202. https://doi.org/10.1002/fes3.64.
- Silva, R.B., Rodrigues, E., Coelho, B.S., Andrade, K., Fonseca, L. and Fernandes-Braga, W. 2020. Inconsistent effects of gluten on obesity: Is there a role for the haptoglobin isoforms? *Clinical Nutrition*, 40: 269–276. https://doi.org/10.1016/j.clnesp.2020.09.00 8.
- Tanveer, M. and Ahmed, A. 2019. Non-celiac gluten sensitivity: a systematic review. *Journal of College of Physicians and Surgeons Pakistan*, 29(1): 51–57.

https://doi.org/10.29271/jcpsp.2019.01.51.

Tojo, R., Suárez, A., Clemente, M.G., de los Reyes-Gavilán, C.G., Margolles, A., Gueimonde, M. and Ruas-Madiedo, P. 2014. Intestinal microbiota in health and disease: role of bifidobacteria in gut homeostasis. *World* Journal of Gastroenterology, 20(41): 15163–15176. https://doi.org/10.3748/wjg.v20.i41.15163.

- Viljamaa, M., Kaukinen, K., Huhtala, H., Kyrönpalo, S., Rasmussen, M. and Collin, P. 2005. Coeliac disease, autoimmune diseases and gluten exposure. *Scandinavian Journal of Gastroenterology*, 40: 437–443. http://dx.doi.org/10.1080/00365520510012 181.
- Wylie-Rosett, J., Aebersold, K., Conlon, B., Isasi, C.R. and Ostrovsky, N.W. 2013. Health effects of low-carbohydrate diets: where should new research go? *Current Diabetes Reports*, 13(2): 271–278. https://doi.org/10.1007/s11892-012-0357-5.
- Yahaya, T. 2017. The seven risk factors of diabetes mellitus. 1st edition. Editions Universitaires Europeennes, Germany. Pp. 10.
- Yahaya, T.O., Oladele, E.O., Salisu, T.F., Ayoola, Z.O. and Ayodeji, S.O. 2020a. Toxicological evaluation of selected gluten-rich diets on rats (*Rattus norvegicus*). Nigerian Journal of Pure and Applied Sciences, 33(1): 3547–3554. http://dx.doi.org/10.19240/njpas.2019.B29.
- Yahaya, T., Oladele, E., Obaroh, I., Bala, J., Jubril, A. and Muhammad, A. 2020b. Effects of telecommunication mast electromagnetic

radiation (EMR) on exposed rats (*Rattus norvegicus*). *East African Journal of Science*, 14(2): 131–140.

- Yahaya, T., Shehu, K., Isah, H., Oladele, E. and Shemishere, U. 2019. Toxicological of evaluation the leaves of Guiera senegalensis (J.F. Gme), Cassia occidentalis (Linn), mauritiana (Lam). Beni-Suef and Ziziphus Universal Journal of Basic Applied Sciences, 8: 14https://doi.org/10.1186/s43088-019-25 0015-y.
- Yeonjae, L., Junghyun, P. and Jeong-Sang, L. 2018. Gluten-free diet: A review focusing on wise food choices. *EC Nutrition*, 13(11): 676–681.
- You, W., Rühli, F., Eppenberger, P., Galassi, F.M., Diao, P. and Henneberg, M. 2020. Gluten consumption may contribute to worldwide obesity prevalence. *Anthropological Review*, 83 (3): 327–348. https://doi.org/10.2478/anre-2020-0023.
- Zong, G., Lebwohl, B., Hu, F.B., Sampson, L., Dougherty, L.W., Willett, W.C., Chan, A.T. and Sun, Q. 2018. Gluten intake and risk of type 2 diabetes in three large prospective cohort studies of US men and women. *Diabetologia*, 61(10): 2164–2173. https://doi.org/10.1007/s00125-018-4697-9.

Supplementary Table 1. Hematological parameters of rats treated with gluten extracts.

Groups	PCV	Hb	WBC	RBC	Lym
Control	0.26±0.01ª	11.22±0.11°	14.23±0.02 ^b	5.20 ± 0.04^{d}	63.32±0.03 ^d
0.5	0.27 ± 0.03^{a}	12.87 ± 0.05^{a}	14.57 ± 0.04^{a}	5.76 ± 0.02^{a}	71.62±0.04°
1	0.27 ± 0.01^{a}	12.08 ± 0.04^{b}	14.00±0.04 ^c	5.63±0.02b	72.98±0.01ª
1.5	0.26 ± 0.03^{a}	11.15±0.02°	13.72 ± 0.03^{d}	5.57±0.04 ^c	72.18±0.04 ^b
Mean	0.27 ± 0.02	11.83 ± 0.74	14.13±0.33	5.54 ± 0.22	70.03 ± 4.07
Mean square	0.000	1.979	0.389	0.173	60.877
p Value	0.894 ^{ns}	< 0.001*	< 0.001*	< 0.001*	< 0.001*

Supplementary Table 2. Body weight parameters of rats treated with gluten extracts.

Groups	Initial body weight	Final body weight	Change in body weight	p value
Control	199.33±0.03	207.41 ± 0.20	-82.323	< 0.001*
0.5	198.33±0.34	210.51 ± 0.20	-39.067	0.001^{*}
1	197.00 ± 0.45	209.32±0.19	-82.073	< 0.001*
1.5	198.15±0.23	208.43±0.19	-445.137	< 0.001*
Mean square	2.736	5.208		
Mean	198.20 ± 0.90	208.92 ± 1.20		

Supplementary Table 3. Blood glucose levels in rats treated with gluten extracts.

	0	8		
Groups	Initial blood glucose	Final blood glucose	t	p value
Control	5.05±0.03	5.02±0.05	0.65	0.583 ^{ns}
0.5	5.22 ± 0.04	5.13 ± 0.03	2.227	0.156 ^{ns}
1	5.17 ± 0.04	5.22 ± 0.01	-2.887	0.102 ^{ns}
1.5	5.22 ± 0.01	5.14 ± 0.05	3.464	0.074 ^{ns}
Mean square	0.019	0.02		
Mean	5.17 ± 0.08	5.13 ± 0.08		

Supplementary Table 4. Hepatic parameters of rats treated with gluten extracts.

Groups	ALP	AST	ALT	TP	ALB
Control	21.00±0.20ª	11.71±0.01°	13.00±0.02ª	7.00 ± 0.04^{d}	4.07±0.01 ^b
0.5	17.67 ± 0.02^{b}	12.69±0.02ª	7.67 ± 0.02^{b}	8.43 ± 0.04^{a}	4.13±0.01ª
1	15.33 ± 0.01^{d}	11.65 ± 0.02^{d}	7.33 ± 0.02^{d}	7.80±0.02°	4.06 ± 0.03^{b}
1.5	15.81±0.02 ^c	11.81 ± 0.03^{b}	7.45±0.00°	8.02 ± 0.02^{b}	4.10±0.03 ^{ab}
Mean	17.45±2.33	11.97 ± 0.44	8.86±2.50	7.81 ± 0.54	4.09±0.03
Mean square	19.835	0.714	22.885	1.085	0.003
p Value	< 0.001*	< 0.001*	< 0.001*	< 0.001*	0.019^{*}

Supplementary Table 5. Renal function parameters of rats treated with gluten extracts.

Groups	Na	K	Cl	Urea	Са
Control	140.17±0.01 ^b	4.15±0.03ª	102.14±0.04°	3.05±0.01ª	76.50±0.40 ^b
0.5	140.17 ± 0.02^{b}	4.05±0.04b	102.83 ± 0.02^{b}	3.03±0.02ª	71.67±0.01°
1	136.17±0.01°	4.05±0.03b	103.03±0.06ª	2.93±0.03b	82.50±0.30ª
1.5	142.33±0.06ª	4.07 ± 0.04^{b}	102.83 ± 0.04^{b}	3.02 ± 0.03^{a}	66.50 ± 0.20^{d}
Mean	139.71±2.33	4.08 ± 0.05	102.71 ± 0.35	3.01 ± 0.05	74.29 ± 6.18
Mean square	19.819	0.007	0.456	0.008	139.837
p Value	< 0.001*	0.025*	< 0.001*	0.001^{*}	< 0.001*

Supplementary Table 6. Micronuclei and nuclear aberrations in the rats treated with gluten extracts.

Groups	Micronucleus	Nuclear aberration
Control	5.33±0.01°	6.50±0.40 ^a
0.5	5.33±0.01°	6.44±0.02ª
1	6.67 ± 0.04^{a}	6.33±0.04ª
1.5	6.33±0.01 ^b	6.40±0.10 ^a
Mean	5.92 ± 0.62	6.42±0.19
Mean square	1.427	0.015
p Value	< 0.001*	0.787 ^{ns}

Tajudeen et al.