

# **Trends, Challenges, and Future Directions in Deep Learning for Glaucoma: A Systematic Review**

**Authors:** Mahtab Faraji<sup>123</sup>, Homa Rashidisabet<sup>123</sup>, George R. Nahass<sup>123</sup>, RV Paul Chan<sup>13</sup>,  
Thasarat S Vajaranant<sup>13</sup>, Darvin Yi<sup>13\*</sup>

<sup>1</sup> *Illinois Eye and Ear Infirmary, Department of Ophthalmology and Visual Sciences, University of Illinois Chicago, Chicago, Illinois, United States*

<sup>2</sup> *Richard and Loan Hill Department of Biomedical Engineering, University of Illinois at Chicago*

<sup>3</sup> *Artificial Intelligence in Ophthalmology (Ai-O) Center, University of Illinois Chicago*

**Corresponding author:** Darvin Yi<sup>13</sup> , Email: [dyi9@uic.edu](mailto:dyi9@uic.edu)

**Financial Support:** This work is supported by an Unrestricted Grant from Research to Prevent Blindness, Cless Family Foundation, NIH P30 EY001792 Core Grant.

## Abstract

Here, we examine the latest advances in glaucoma detection through Deep Learning (DL) algorithms using Preferred Reporting Items for Systematic Reviews and Meta-Analyses (PRISMA). This study focuses on three aspects of DL-based glaucoma detection frameworks: input data modalities, processing strategies, and model architectures and applications. Moreover, we analyze trends in employing each aspect since the onset of DL in this field. Finally, we address current challenges and suggest future research directions.

**Keywords:** *Glaucoma, ophthalmic images, artificial intelligence, convolutional neural networks, generative adversarial networks, attention-based methods*

## 1. Introduction

Glaucoma is the second most common cause of blindness worldwide and a significant contributor to vision impairment globally, expected to affect 112 million patients by 2040<sup>1,2</sup>. Glaucoma is a complex disease due to its lack of symptoms in the early disease stages, which leads to late detection and irreversible vision loss<sup>3</sup>. The various risk factors and complex genetics underlying glaucoma further complicate early diagnosis and effective treatment, thus underscoring the necessity of advanced and effective screening methods<sup>3</sup>. Since DL is becoming increasingly popular in the medical imaging field<sup>4,5</sup>, several studies<sup>6-10</sup> have attempted to address these challenges by developing computer-aided diagnostic systems based on DL algorithms. These systems utilize DL methods for early and automated disease detection.

In light of this, several review papers<sup>11-14</sup> have surveyed these studies to summarize recent developments and explore remaining challenges in the field. However, to the best of our

knowledge, no study has evaluated DL-based glaucoma detection literature concurrently on the following criteria:

1. Input data modalities: Color Fundus Photography (CFP), Optical Coherence Tomography (OCT), Visual Field (VF), and multi-modality.
2. Processing strategies: single- and two-step
3. Model architectures and applications: Convolutional Neural Networks (CNNs), Generative Adversarial Networks (GANs), and attention models, along with their applications in glaucoma detection, including classification, progression prediction, and image synthesis.
4. Trends in the utilization of 1, 2, and 3 since the DL onset in the field.

The structure of this paper is organized as follows: Section 2 details the methodology of our literature search methodology, and section 3 explores DL-based glaucoma detection frameworks as described by the taxonomy in [Fig 1](#). The challenges encountered and potential future research directions are discussed in section 4, and section 5 provides our main conclusions and final thoughts.

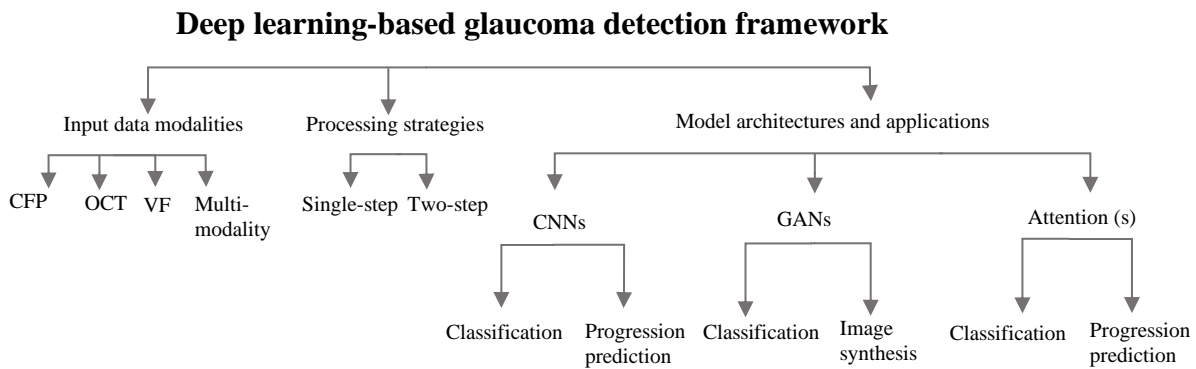

Fig 1 The taxonomy of the DL framework explored in this survey.

## 2. Literature search methodology

We conducted a systematic literature review following PRISMA guidelines ([Fig 2](#)), assessing different input data modalities, processing strategies, and model architectures and applications in glaucoma detection from 2016 to 2023.

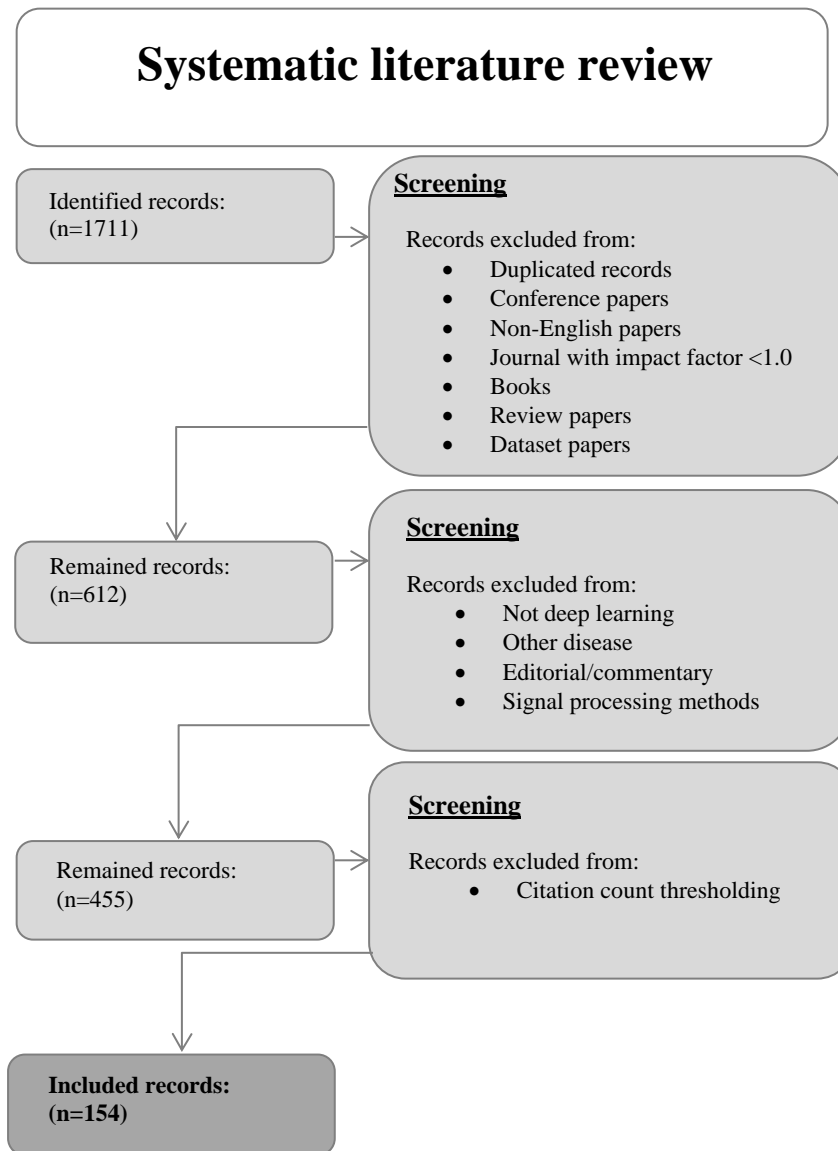

Fig 2: The overview of the PRISMA search methodology.

A comprehensive search of PubMed, Science Direct, and Scopus was performed using various search queries, including terms related to glaucoma and DL up to 2023. Our selection approach initially produced 1,711 records, then narrowed down to 455 records directly pertinent to DL in glaucoma detection. The remaining records were further filtered to include 154 final records by prioritizing studies with significant academic impact based on citation count thresholds, as shown in [Table 1](#).

Table 1. Thresholding criteria for including/excluding literature based on the mean citation counts.

<b>Year</b>	<b>Total (<math>N_y</math>)</b>	<b>Threshold (<math>T_y</math>)</b>	<b>Excluded literature</b>	<b>Included literature</b>
2016	<b>1</b>	-	-	1
2017	<b>3</b>	-	-	3
2018	<b>23</b>	166.68	17	6
2019	<b>51</b>	73.15	39	12
2020	<b>79</b>	32.39	60	19
2021	<b>119</b>	15.20	92	27
2022	<b>123</b>	4.5	93	30
2023	<b>56</b>	-	-	56
<b>Total</b>	<b>455</b>	-	<b>301</b>	<b>154</b>

The thresholds were determined by calculating the mean number of citations received by papers each year from 2018 to 2022 (See Eq.1).  $C_{y,i}$  is the number of citations for the paper "i" published in a year "y",  $N_y$  is the total number of papers published in a year "y," and,  $T_y$  is the mean citation threshold for a year "y." It is significant to note that we excluded the years 2016 and 2017 from our analysis due to the emerging stage of research in those initial years and 2023 because of the

recent status of publications. Studies with a citation count below the threshold value were excluded.

$$T_y = \frac{1}{N_y} \sum_{i=1}^{N_y} C_{y,i} \quad \text{for } y = 2018, 2019, 2020, 2021, 2022 \quad \text{Eq (1)}$$

The citation frequency by year for DL-based glaucoma detection studies reviewed in this survey is provided in [Appendix A \(Fig A.1\)](#). While we aimed to cover a comprehensive and representative collection of research, we acknowledge the potential accidental omission of some studies. As the concluding phase, we extracted relevant information from the 154 included records, encompassing details on input data modalities, processing strategies, model architectures, applications, and performance metrics.

### **3. Deep learning-based glaucoma detection framework**

#### **3.1. Input data modalities**

The primary input modalities used in the DL-based glaucoma detection studies were CFP, OCT, VF, and multimodal CFP and OCT images, which offer structural information about the retina, whereas VF data provide functional insights <sup>15</sup>. This section outlines these modalities, dataset availability, and usage trends.

**CFP:** A CFP image ([Fig 3\(a\)](#)) is an essential part of ophthalmic examinations, providing detailed images of the size, shape, and color of critical regions of the retina. It includes retinal structures such as the optic disc (OD), optic cup (OC), blood vessels, and the neuroretinal rim <sup>16</sup>. Glaucoma can enlarge OC due to nerve fiber loss. This results in an increased Cup-to-Disc Ratio (CDR), a hallmark diagnostic feature of glaucoma, illustrated in [Fig 3\(b\)](#).

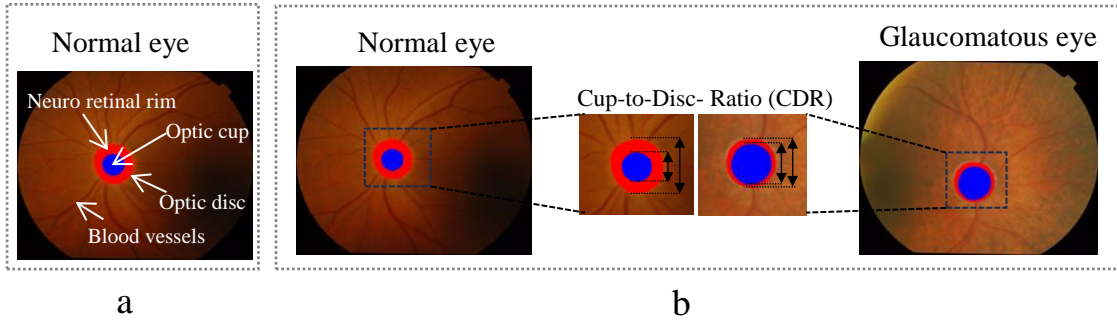

Fig 3. The comparative analysis of retinal structures in CFP image data. (a) A normal eye and detailed anatomical retinal structures; (b) A side-by-side representation of normal and glaucomatous eyes with CDR highlighted. The data is taken from the DRISHTI-GS publicly available dataset <sup>17,18</sup>

[Table 2](#) shows a growing trend in the utilization of CFP images for DL-based glaucoma detection in the literature, with the majority of studies relying on publicly available datasets, such as RIM-ONE <sup>19</sup>, MESSIDOR <sup>20</sup>, REFUGE <sup>21</sup>, RIGA <sup>22</sup>, HRF <sup>23</sup>, and ODIR <sup>24</sup>. A summary of some publicly available datasets for glaucoma detection is provided in [Appendix B \(Table B.1\)](#).

Table 2. Annual trend and data availability of different input data modalities in glaucoma detection studies.

	Annual trend								Data availability			
	2016	2017	2018	2019	2020	2021	2022	2023	Public	Private	Public and private	Total
<b>Modality</b>												
CFP	-	2	6	9	11	18	18	35	55	27	17	99
OCT	-	1	-	2	5	5	7	11	-	30	1	31
Multi-modality	-	-	-	1	3	3	2	7	-	16	-	16
VF	1	-	-	-	-	-	4	2	-	9	1	10

**OCT:** OCT imaging has significantly advanced glaucoma diagnosis through its ability to capture detailed, cross-sectional images of the retina that are not visible when using modalities such as CFPs <sup>25,26</sup>. In particular, OCT provides comprehensive 3D images and quantitative measurements of various retinal layers, such as the Retinal Nerve Fiber Layer (RNFL), Ganglion Cell Complex (GCC), Retinal Pigmented Epithelium (RPE), and Inner Limiting Membrane (ILM) <sup>27,28</sup>. ILM and RPE are used to calculate CDR for glaucoma diagnosis. The segmentation of these two layers in glaucoma and normal OCT B-scan cases can be seen in [Fig 4](#).

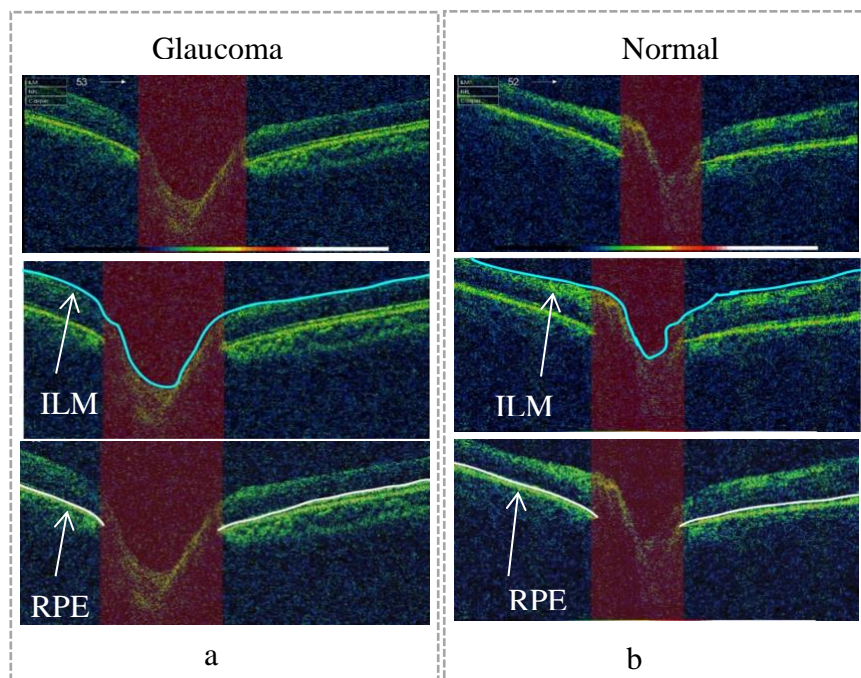

Fig 4. The comparative analysis of retinal structures in OCT image data <sup>29</sup>. (a) glaucomatous eye; (b) normal eye. The scans are taken from the publicly available Data on OCT and CFP Images <sup>1</sup>.

Various OCT sub-modalities, such as OCT 2D B-scans <sup>30,31</sup>, OCT 3D volumetric scans <sup>32</sup>, AS-OCT <sup>33,34</sup>, SS-OCT <sup>35,36</sup>, and OCTA <sup>37,38</sup>, have been used in glaucoma detection studies reviewed

<sup>1</sup> <https://data.mendeley.com/datasets/2rnnz5nz74/2>



in this survey. These studies indicate a growing trend, with most studies relying on private datasets (Table 2).

**VF data:** The VF data is vital for identifying glaucoma-related defects and assessing retinal sensitivity loss<sup>39-41</sup>. In the VF test, shown in Fig 5(a), a patient responds to visual stimuli at various locations. Specific VF deficits are consistent with loss of vision due to glaucoma, providing valuable information to clinicians for accurate diagnosis (Fig 5(b))<sup>42</sup>.

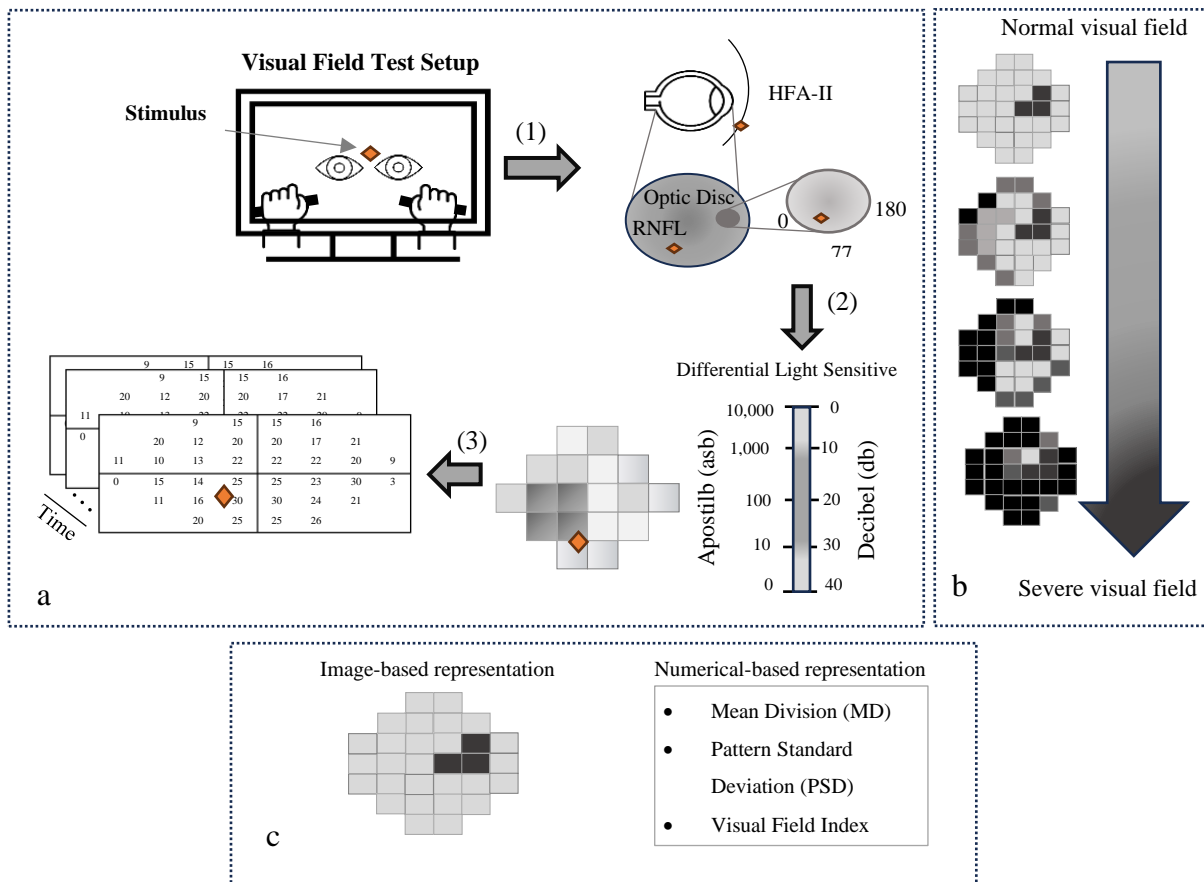

Fig 5. Visual field evaluation process<sup>43,44</sup>. (a) visual field-testing ;(b) VF patterns from normal eye to severe visual loss; (c) two types of VF inputs used in the DL-based glaucoma detection studies.

In glaucoma detection studies, the data from VF tests are presented in two main formats: image (e.g., gray-scale image)<sup>45,46</sup> and numerical representations (e.g., Mean Deviation (MD), Visual

Field Index (VFI) and Pattern Standard Deviation (PSD))<sup>47</sup> ([Fig 5\(c\)](#)). Studies performing glaucoma detection using VF indicate a subtle but growing trend, with most studies relying on private datasets ([Table 2](#)).

**Multi-Modality data:** Different types of ophthalmic data, such as CFP, OCT, and VF, provide unique information on retinal pathology. The combination of any or all of these modalities, termed multi-modality, allows the unique features intrinsic to each data modality to be leveraged, improving the understanding of structural and functional changes in glaucoma<sup>48</sup>. Multi-modality is also defined as the combination of ophthalmic images and clinical data, such as demographics and medical history.

MMultimodal approaches to glaucoma detection are becoming increasingly popular ([Table 2](#))<sup>42,49–51</sup> due to a growing awareness of the value of combining several diagnostic methods<sup>52</sup>. Furthermore, it is noted that the datasets used in these studies are mainly private.

Robust data fusion techniques are essential to advance multimodal DL approaches for glaucoma detection. Data fusion techniques, such as early and late fusion ([Fig 6](#)), incorporate information from various modalities. The early fusion process, also known as feature level fusion, involves combining multiple input modalities into a feature vector prior to being fed into a machine learning or DL model for training<sup>53</sup>. Conversely, late fusion refers to the process of using predictions from multiple models to reach a final decision<sup>53</sup>.

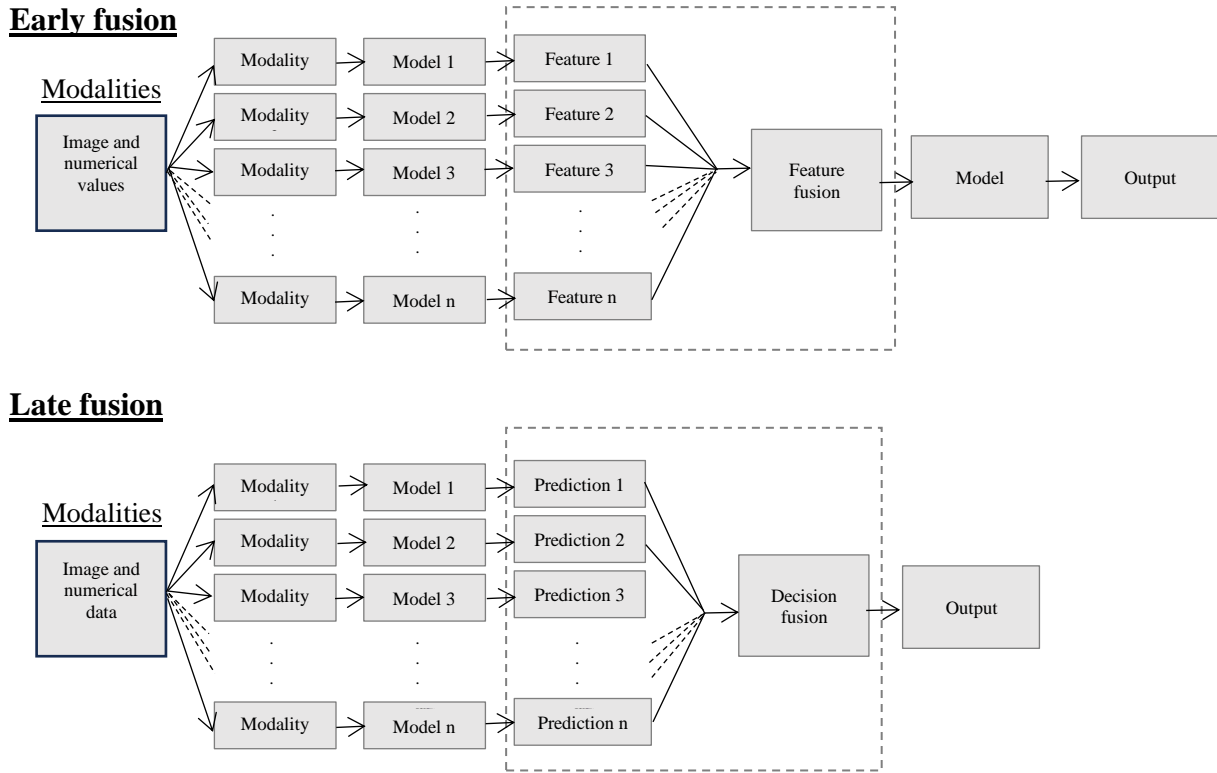

Fig 6. The general schematic of early and late fusion techniques in multi-modality methods.

Most studies<sup>50,54</sup> in this review have employed an early fusion approach, allowing DL models to learn from each modality independently before combining their outputs.

### 3.2. Processing strategies

Two main processing strategies are commonly used in DL-based glaucoma detection studies: single-step (end-to-end) and two-step approaches (Fig 7)<sup>11</sup>. The single-step strategy processes input from various data types to classify glaucoma directly. This approach integrates all necessary processes into one continuous operation, ignoring the need for intermediate steps.

Conversely, the two-step strategy employs a structured, hierarchical approach. It begins with the detailed segmentation of anatomical features, such as OD, OC, and retinal layers. Following the segmentation, the approach proceeds to the classification phase, where the segmented images are

analyzed for glaucoma classification. As a result of the latter method, each phase of the detection process can be divided into discrete steps within the DL pipeline.

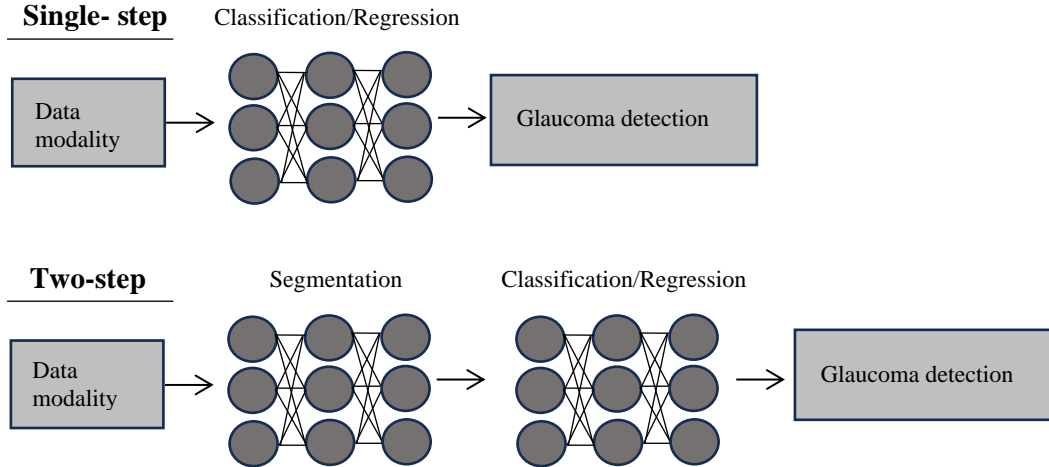

Fig 7. The processing strategies.

Reflecting on the evolution of these strategies, [Table 3](#) demonstrates a clear trend towards the increasing adoption of single-step strategy <sup>8,49,55-58</sup>. The overall count of studies using this strategy rose from one in 2016 to 40 in 2023. Despite the main role played by the single-step strategy, two-step studies <sup>59-63</sup> are still present in the field.

Table 3. Annual trend of different processing strategies in DL-based glaucoma detection studies.

Strategy	Year								Total
	2016	2017	2018	2019	2020	2021	2022	2023	
Single-step	1	2	5	8	13	19	19	40	<b>107</b>
Two-step	-	1	1	4	6	8	11	15	<b>46</b>
Total	1	3	6	12	19	27	30	55	<b>154</b>

### 3.3. Models

Traditional machine learning methods for glaucoma detection initially relied on the manual extraction of features from retinal images <sup>64-66</sup>. However, the introduction of DL models markedly enhanced the analysis of complex retinal structures for detecting glaucoma, transitioning from handcrafted to automatic feature extraction. The study by Asaoka et al. <sup>67</sup> marked a significant milestone by employing a deep feed-forward neural network using VF data to distinguish pre-perimetric open-angle glaucoma patients from healthy individuals. In subsequent studies, other DL models, such as CNNs, GANs, and attention-based models, were developed to improve glaucoma detection efficiency.

[Table 4](#) illustrates the application of these models to glaucoma detection, including classification, progression prediction, and image synthesis. As indicated in [Table 4](#), CNNs are the most widely used models for glaucoma prediction, having been used in 108 studies for classification and 20 studies for predicting progression. GANs were used to classify images in four studies and used to synthesize images in three studies. Attention-based models have been evaluated in a few studies, with 17 using them for glaucoma classification and two for glaucoma progression prediction.

Table 4 Comparative analysis of DL models in different applications.

Deep learning models	Application		
	Classification	Progression prediction	Image synthesis
CNNs	108	20	-
GANs	4	-	3
Attention(s)	17	2	-

#### 3.3.1. Convolutional Neural Networks (CNNs)

**Background and overview:** CNNs<sup>68</sup> have emerged as a leading approach in DL after their success in the ImageNet competition<sup>69</sup>. CNNs automatically and adaptively learn spatial hierarchies of features, from low- to high-level patterns<sup>70</sup>. A CNN architecture typically includes convolutional layers for feature extraction, pooling layers to reduce dimensionality, and fully connected layers for classification. [Fig 8\(a\)](#) illustrates a standard CNN architecture used in glaucoma classification.

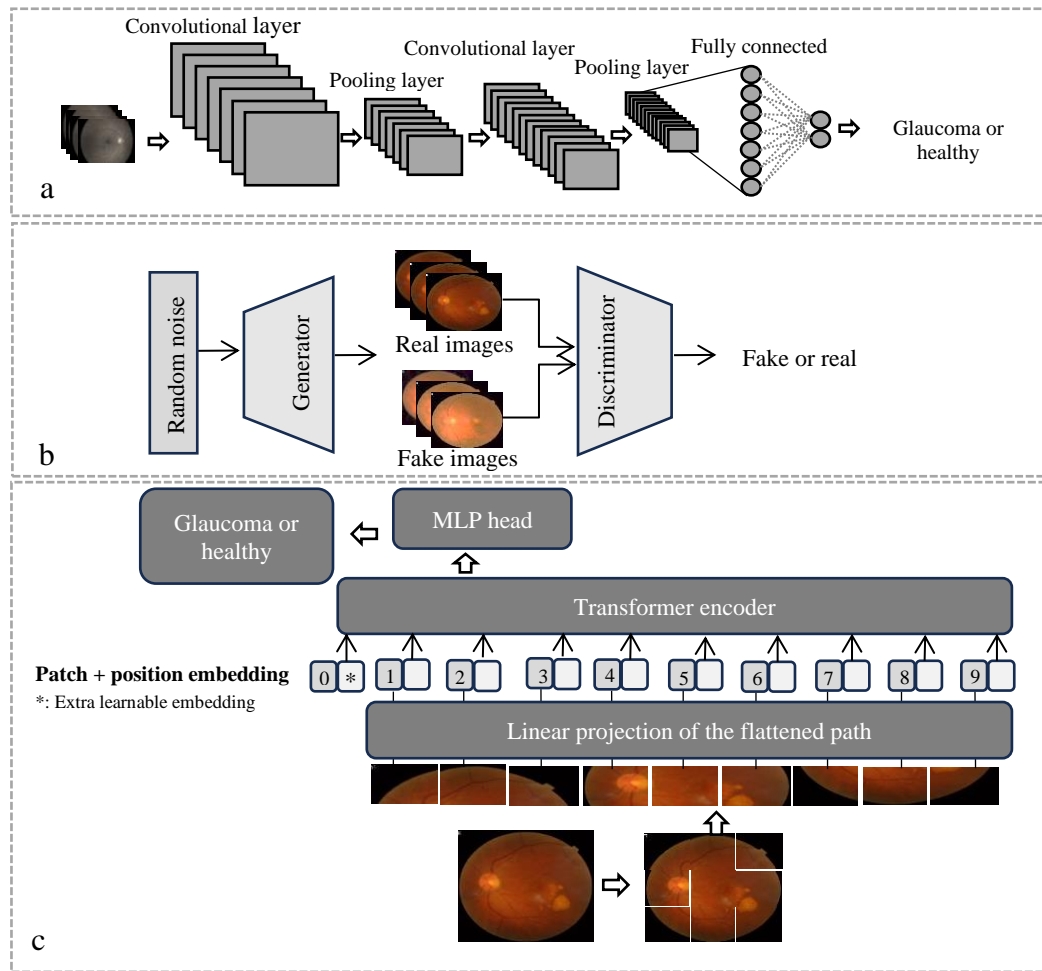

Fig 8. DL models architectures: (a) CNN, (b) GAN, (c) ViT.

**Classification:** CNNs have demonstrated remarkable performance in various single and two-step glaucoma classification tasks, including binary classification (e.g., glaucoma or normal)<sup>6–10,54,71,72</sup>,

multi-class classification of glaucoma stages (e.g., mild, moderate, severe) <sup>9,73–75</sup>, multi-class classification of glaucoma among other retinal diseases (e.g., diabetic retinopathy, macular degeneration, cataracts, and glaucoma) <sup>76–83</sup> and classification of glaucoma subtypes (e.g., open-angle and angle-closure) <sup>34,36,84</sup>.

Studies evaluating DL models for glaucoma classification are mostly based on single-step strategies. One notable example is MVGL-Net <sup>85</sup>, a multi-view learning framework for advanced angle-closure diagnosis. MVGL-Net achieved an AUC of 0.71 and demonstrated potential for real-world applications through its high performance on external datasets. In addition, the application of geometric DL techniques <sup>32,86</sup>, such as PointNet and dynamic graph CNN, in glaucoma classification has offered efficient representations of complex 3D structures like the ONH. Furthermore, multimodal models have also shown a large degree of promise for glaucoma classification <sup>73,87–90</sup>. For example, Mehta et al. <sup>87</sup> combined Densenet, InceptionResnetV4, and decision trees with OCT, color CFP photos, and clinical data, achieving an AUC of 0.97 for glaucoma classification. Demir et al. <sup>83</sup> developed an R-CNN and LSTM-based algorithm that achieved a high degree of accuracy, sensitivity, and specificity across eight ocular diseases, including glaucoma, using the ODIR dataset.

In some studies <sup>91–101</sup>, classification-based glaucoma detection involves a two-step strategy. Researchers first segment anatomical structures, such as OC, OD, and blood vessels, and then use the predicted segmentations in the classification task. Examples of segmentation masks for these anatomical structures are shown in [Appendix A \(Fig A.2\)](#). The state-of-the-art segmentation methods frequently used for OD, OC, and vessel segmentation in the glaucoma context are U-Net <sup>102</sup>, DeepLab <sup>103</sup>, and Segnet <sup>104</sup>. These two-step glaucoma classification studies <sup>105,106</sup> often incorporate additional preprocessing and post-processing steps to enhance the segmentation

accuracy. For instance, Fu et al. <sup>105</sup> used a modified U-Net (M-Net) with polar transformation as a post-processing step for improving OD/OC segmentation. Fu et al. achieved an AUC of 0.89, the highest of all studies evaluated here.

However, to mitigate the requirement for extensive pre- and post-processing steps and to address the high computational demands of DL models, in certain studies <sup>107,108</sup>, alternative methods have been proposed. Tabassum et al. <sup>108</sup> introduced the Cup Disc Encoder-Decoder Network (CDED-Net), a model characterized by a shallower network structure designed to reuse information at the decoder stage. This approach aimed to streamline the model and improve efficiency without compromising performance. CDED-Net achieved an average AUC of 0.96 for glaucoma classification.

In addition, several studies <sup>76,109–111</sup> have investigated other anatomical structure segmentation, such as blood vessels <sup>76,109</sup> and retinal layer <sup>111</sup>, followed by CNN-based classification. For instance, Panda et al. <sup>30</sup> developed a U-Net model to segment neural and connective tissues in the ONH using OCT images and achieved a glaucoma detection accuracy of 92.0%.

**Progression prediction:** Glaucoma, recognized as a progressive disease, necessitates continuous monitoring to manage it clinically. CNNs have emerged as pivotal tools in assessing glaucoma progression, offering detailed analyses through various indicators. These include VF sensitivity indices <sup>31,46,51,112,113</sup>, VF maps <sup>42</sup>, specific VF parameters (e.g., mean VF deviations, PSD) <sup>114–116</sup>, as well as RNFL thickness <sup>57,117–119</sup>. As such, much work has been devoted to developing CNN-based approaches using these modalities. Hashimoto et al. <sup>31</sup> utilized a pattern-based regularization CNN to predict VF threshold sensitivity. They trained their network on the thickness of specific macular layers and achieved an average absolute error of  $2.84 \pm 2.98$  dB across the entireMultimodal approaches have also shown bene resultsficial; Dixit et al. <sup>49</sup> assessed



glaucoma progression using a convolutional LSTM neural network with both VF and clinical data, achieving an AUC of 0.89. Similarly, Hussain et al.<sup>120</sup> developed a model for predicting glaucoma progression using a DL framework trained on OCT images, VF values, and demographic/clinical data, achieving an AUC of 0.83 for predicting glaucoma progression 6 months in advance.

### 3.3.1. Generative Adversarial Networks (GANs)

**Background and overview:** GANs are a deep neural network architecture type that can generate new samples from a given probability distribution ([Fig 8\(b\)](#))<sup>121</sup>. A GAN is comprised of two components: a generator and a discriminator. Using a random noise vector as input, the generator creates fake data to mimic a real data distribution. The discriminator, functioning as a binary classifier, attempts to differentiate real data from the generator's fake data. The algorithm converges when the discriminator can no longer distinguish between real and generated data<sup>122</sup>.

Additionally, GANs are used for domain adaptation to bridge the distribution gap between different datasets, enhancing model performance on new unknown data sources. We identified three studies<sup>120,123</sup> that used GANs to synthesize retinal images, while other studies have focused on employing GANs to tackle domain-related challenges in the segmentation of OC and OD for glaucoma classification<sup>124–126</sup>.

**Classification:** Studies on OD and OC segmentation using CNN models often face challenges with new datasets due to domain shift issues. GAN-based studies in glaucoma detection employ unsupervised domain adaptation methods to address this issue<sup>124–126</sup>. For instance, Wang et al.<sup>126</sup> developed a patch-based adversarial learning framework (pOSAL) for segmenting OD and OC from various CFP images using images from open-source datasets such as Drishti-GS, RIM-ONE-r3, and REFUGE. Wang et al.<sup>126</sup> assessed the effectiveness of their approach using Dice coefficients and CDRs for glaucoma screening. Similarly, Liu et al.<sup>125</sup> introduced an unsupervised

domain adaptation method, the Efficient Classification and Segmentation Network, based on Depth Domain Adaptation (ECSD). This approach was considered for simultaneous OD and OC segmentation and glaucoma classification. This method underwent testing on the Drishti-GS, RIM-ONer3, and REFUGE datasets and showed its efficiency in reducing the impact of domain shift on segmentation tasks while improving the accuracy of glaucoma screening.

**Image synthesis:** Diaz-Pinto et al. <sup>127</sup> developed a deep convolutional GAN to create a retinal fundus image synthesizer and semi-supervised learning method for glaucoma assessment using Deep Convolutional Generative Adversarial Network (DCGAN). The method accurately distinguished between glaucomatous and normal images, achieving an AUC of 0.90. Furthermore, in some studies <sup>120,123</sup>, GANs were used to synthesize OCT images from CFP data, facilitating early diagnosis without expensive OCT equipment. For example, Chang et al. <sup>123</sup> developed a glaucoma detection system using a GAN for generating OCT images from CFPs. Experimental results indicated a 97.8% similarity between generated and real OCT images, with the classification model achieving an 83.17% accuracy.

### 3.3.2. Attention (s)

**Background and overview:** The attention mechanism was first introduced in Natural Language Processing (NLP) tasks for machine translation tasks <sup>128,129</sup>. Attention has been adapted in computer vision and has become an important component of neural network architectures due to how it mimics the human mechanism for reasoning about visual stimuli by focusing on important parts of the input <sup>130</sup>.

The Vision Transformer (ViT) model <sup>131</sup> is an attention-based model commonly used in computer vision tasks. In ViTs, illustrated in [Fig 8\(c\)](#), input images (e.g., CFP images) are split into fixed-size patches, transformed into embeddings, and processed through a transformer encoder using

self-attention. This encoder enhances image understanding by contextualizing each patch's relation to others. The resulting aggregated embedding is fed into a Multi-Layer Perceptron (MLP) head for downstream classification <sup>132</sup>.

These attention-based methods have been applied in various aspects of glaucoma detection, including glaucoma classification and progression prediction. In the following sections, we explore how attention-based methods have contributed to each of these applications.

**Classification:** Studies on attention-based classification in glaucoma have primarily utilized single-step classification tasks <sup>133–142</sup>. For instance, Li et al., <sup>143</sup>, developed an Advanced Glaucoma Convolutional Neural Network (AG-CNN) model, incorporating three key components: an attention prediction subnet, a pathological area localization subnet, and a glaucoma classification subnet. This approach allowed the model to focus on critical areas within the images, enhance the localization of pathological features, and accurately classify the presence of glaucoma. The AG-CNN model introduced by Li et al. <sup>143</sup> achieved an AUC of 0.96. Similarly, Xu et al. <sup>134</sup> introduced the Transfer Induced Attention Network (TIA-Net) for glaucoma detection. This approach involved transferring knowledge from a related ophthalmic dataset to enhance the model's detection capabilities. Benefitting from transfer learning, TIA-Net effectively learned relevant features for glaucoma detection and achieved an AUC of 0.93.

Furthermore, Garcia Pardo et al. <sup>136</sup> developed a model combining a residual architecture and attention block for feature extraction, followed by a CNN and LSTM-based predictive model. Using SD-OCT volumes, they achieved an AUC of 0.88. Song et al. <sup>50</sup> developed the Deep Relation Transformer (DRT) model for glaucoma detection. DRT was a transformer-based multimodal approach combining VF and OCT data. It employed a global relationship module, a

guided regional relationship module, and an interaction transformer module for effective information extraction. The model achieved an accuracy of 88%.

The attention-based method has become increasingly popular in glaucoma detection when using a two-step strategy. These methods effectively address challenges like blurred boundaries between the OC and OD and overlapping blood vessels with the OC <sup>144</sup>. For example, Bhattacharya et al. <sup>145</sup> introduced PY-Net, an OD/OC segmentation method using an attention module. It combined receptive field blocks, attention modules, a densely connected spatial pyramid decoder, and multi-scale coarse segmentation maps to achieve a mean average error of 0.02 for disease identification. Furthermore, Zhou et al. <sup>146</sup> proposed EARDS, an EfficientNet-based model for OD and OC segmentation and vCDR calculation. EARDS used an EfficientNet-b0 encoder, attention gate, residual depth-wise separable convolution blocks, and a novel decoder network to achieve AUC scores of 0.97.

**Progression prediction:** Monitoring glaucoma progression is challenging due to performance variability and the absence of a standard method <sup>147</sup>. Glaucoma's progression is marked by subtle changes in the optic nerve and RNFL. Thus, attention-based methods are promising in this context, offering precise analysis of these subtle changes. A few studies, including Hou et al. <sup>148</sup>, used attention-based methods to predict glaucoma progression. Their Gated Transformer Network (GTN) analyzed OCT images to detect visual field deterioration, combining trend-based and event-based methods. With at least five OCT scans per case, the GTN achieved a 0.97 AUC. Furthermore, Hu et al. <sup>149</sup> developed GLIM-Net, a transformer model predicting glaucoma likelihood using irregularly sampled CFP images with an AUC of 0.93. Uniquely, they extended their model to predict specific future times, achieving an accuracy of 89.5%.

## 4. Discussion

To our knowledge, there has been no comprehensive review of DL-based glaucoma detection studies that simultaneously examine model architectures, applications, processing approaches, input data modalities, and the evolution of these aspects since the introduction of DL in this field. Expanding upon a comprehensive analysis of the progress in DL for glaucoma detection, our discussion will delve into these critical facets in greater detail. Moreover, we aim to highlight the prevailing challenges within these areas and propose potential avenues for future exploration and research.

### 4.1. Discovered patterns and trends

CFP imaging has gained significant popularity in DL-based glaucoma detection research, primarily because of its compatibility with DL algorithms<sup>150</sup> and the widespread availability of publicly accessible data that enable comprehensive training and testing of neural networks<sup>92,126,151,152</sup>. In addition, recent studies have shown an increased use of OCT in glaucoma detection, driven by OCT's ability to deliver high-resolution cross-sectional images of the retina. The commercial availability and clinical acceptance of OCT for diagnosing retinal diseases<sup>153</sup> further contribute to OCT's incorporation into research. The trend towards using VF testing in glaucoma studies aligns with its clinical importance for assessing glaucoma's functional impact. Research emphasis on VF data has evolved, initially favoring VF, then shifting towards imaging technologies like CFP and OCT for their detailed structural insights. This reflects a growing emphasis on integrating functional and structural data to enhance diagnostic precision, underscored by the increased trend in multimodal studies<sup>52</sup>.

Some studies have used private datasets for glaucoma detection. The utilization of the private dataset might be because 1) publicly available datasets fmultimodal imagingmultimodalimaging are

almost inaccessible, and 2) private datasets provide detailed analysis of glaucoma severity stages<sup>154,155</sup> and demographic<sup>87,120</sup> variations that public data may underrepresent. Utilizing both public and private datasets in model development may help improve generalizability to real clinical settings<sup>156,157</sup>.

Even though there is an increasing trend in using single-step and two-step strategies, there are several advantages and disadvantages to both these strategies in glaucoma detection. The single-step strategy is gaining popularity, likely due to advancements in DL that enable accurate classification from complex inputs without intermediary segmentation steps. These methods are less computationally expensive and well-suited for real-time clinical applications. Potentially, at the cost of increased resource requirements, the two-step strategy can offer a detailed analysis of ocular structures, allowing clinicians to identify minute changes indicating glaucoma progression. The two-step strategy benefits from incorporating domain-specific knowledge, like ONH anatomy, potentially enhancing detection accuracy and providing insights into the model's decision-making process. However, two-step strategies are complex and resource-intensive, and their sequential design can be challenging to implement and train. Furthermore, their effectiveness heavily relies on accurate initial segmentation. Inaccurate segmentation can lead to erroneous feature extraction, compromising the analysis' reliability and increasing the risk of misclassification.

## **4.2. Gaps and Future Directions**

The lack of publicly available datasets, especially for OCT, VF, and multimodal data, poses a significant difficulty in the development of DL-based glaucoma detection models. Although some recent datasets for OCT<sup>158–160</sup> and multi-modality<sup>161–163</sup> have been released, there remains a demand for additional contributions to gather and disseminate such data. Furthermore, given the substantial costs and expertise involved in data collection, investigating alternative training

methods such as zero or few-shot learning <sup>164</sup> could be beneficial in addressing the challenges posed by limited dataset availability.

Another challenge is the lack of standardized data labeling criteria. Glaucoma is a complex disease, and various structural and clinical evaluations are needed, including CDR, intraocular pressure levels, VF defects, and RNFL thickness. The reviewed studies used diverse parameters for glaucoma labeling, highlighting the need for standardized guidelines to ensure consistency and reduce ambiguity in glaucoma research. Ideally advanced by field experts, this standardization is critical for enhancing glaucoma detection methods and improving patient outcomes.

There are also challenges associated with datasets due to their intrinsic bias, which is a result of different protocols for data collection across institutions, differences in recording devices, and disparities among subpopulations with diverse demographic profiles. This intrinsic bias has the potential to undermine the generalizability of glaucoma detection with DL models due to domain shift issues. Thus, it highlights the importance of collaboration among institutions to train DL models using a variety of datasets. As a result, such collaborations should take into account concerns regarding patient privacy and data security. These concerns can be addressed through techniques such as de-identification and advanced algorithms such as Federated Learning (FL) <sup>165</sup>. It should be noted that only one study in this survey focused on data privacy <sup>166</sup>. Given the importance of this area, more research efforts should be devoted to this field in the future.

In addition to collaborative efforts aiming to improve the performance of DL-based glaucoma detection models, it is crucial to ensure their reliability, particularly when applied in new, unknown environments. The reliability of these models, sometimes called the confidence level, can be assessed through uncertainty estimation techniques <sup>167</sup>, such as Bayesian neural networks <sup>168</sup>, confidence calibration <sup>169</sup>, and ensemble methods <sup>170</sup>. Despite the importance of these evaluations,

only one study we reviewed has specifically assessed their reliability for glaucoma detection <sup>171</sup>. This gap highlights the need for further investigation into the robustness of DL models in the glaucoma detection field.

Moreover, standardized metrics are needed to evaluate the glaucoma detection model in the future. The studies reviewed here have used a range of metrics to evaluate DL-based glaucoma detection algorithms, making direct comparisons of these studies difficult. To compare the performance of studies surveyed in this review, we looked at those that reported AUROC. As detailed in [Appendix B \(Table B.2\)](#), mean Area Under the Receiver Operating Characteristics (AUROC) values for DL-based glaucoma detection studies have steadily risen from 2016 to 2020, remaining relatively steady through 2023. Additionally, [Appendix B \(Table B.3\)](#) emphasizes that some studies, such as Lee et al. <sup>172</sup> and Vijaya Kumar et al. <sup>74</sup>, have achieved AUROCs as high as 1.00. However, comparing these models remains challenging without a standardized evaluation system, underscoring the need for benchmarks in DL-based glaucoma detection.

## **5. Conclusion**

In conclusion, this review paper highlights significant developments in glaucoma detection using DL, guided by the PRISMA framework. We have investigated advancements in data modalities, processing techniques, model architectures, and applications. Despite these developments, there are still challenges, such as data diversity and the reliability of the models. Future research should focus on overcoming these hurdles.

### **Declaration of competing interest**

The authors declare that they have no known competing financial interests or personal relationships that could have appeared to influence the work reported in this paper.



## Appendix. A

**Fig A.1: Histogram of the citation frequency by year for DL-based glaucoma detection studies reviewed in this survey.**

This figure illustrates the distribution of citation counts for deep learning (DL)-based glaucoma detection studies, grouped by their publication year from 2018 to 2022. Due to the emerging stage of research in those initial years, we excluded the years 2016 and 2017 from this analysis, as well as 2023, due to its recent publication status.



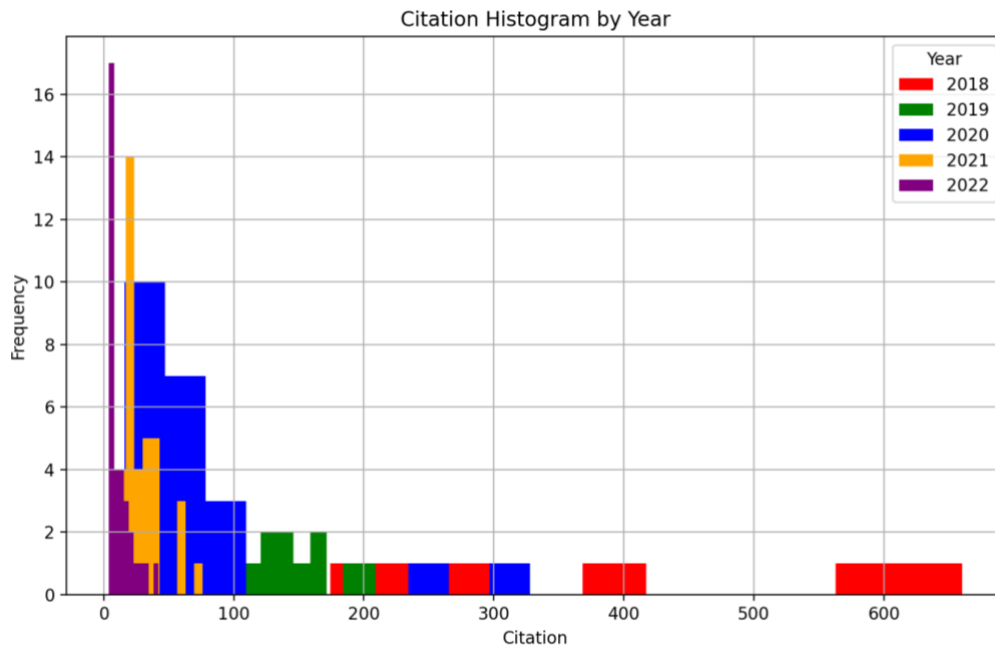

**Fig A.2: Segmentation masks for OC, OD, and blood vessels.**

Anatomical structure segmentation (a) blood vessel, and (b) OC and OD. The segmentation of blood vessels is sourced from the publicly accessible FIVES dataset <sup>173</sup>, while the segmentation of the OC and OD is derived from the Composite Retinal CFP and OCT Dataset <sup>174,175</sup>.



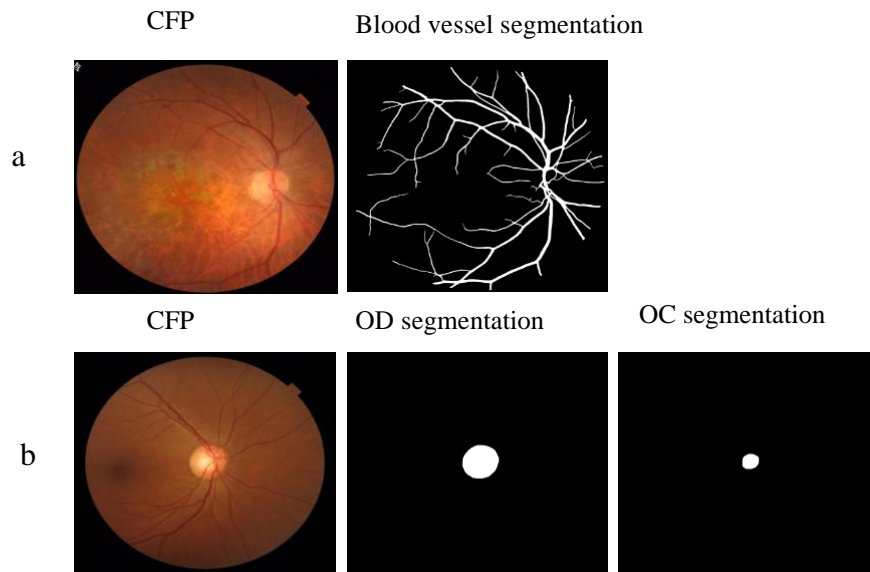

## Appendix. B

**Table B. 1** Glaucoma detection dataset: publicly accessible or available upon registration.

Dataset	Modality	Number of data	Application	Accessibility	Link
<b>ACRIMA</b>	Fundus	Total: 705 Glaucoma: 396 Normal: 309	Classification	Public	<a href="#">link</a>
<b>KEH (Kim's Eye Hospital)</b>	Fundus	Total: 1544 Advanced_glaucoma: 467 Early_glaucoma: 289 Normal: 788	Classification	Public	<a href="#">link</a>
<b>HRF</b>	Fundus	Total: 45 Glaucoma: 15 Normal: 15: DR: 15	Classification Segmentation of the field of view (FOV) Segmentation of the blood vessels	Public	<a href="#">link</a>
<b>FIVES</b>	Fundus	Total: 800 DR: 200 Glaucoma: 200 AMD: 200 Normal: 200	Classification Segmentation of the blood vessels Image quality assessment	Public	<a href="#">link</a>
<b>G1020</b>	Fundus	Total: 1020 Healthy: 724	Classification	Public	<a href="#">link</a>

		Glaucoma: 296	Segmentation of the OC and OD		
<b>DRISHTI-GS1</b>	Fundus	Total: 101 Normal: 31 Glaucoma: 70	Classification Segmentation of the OC and OD	Public	<a href="#">link</a>
<b>EyePACS</b> <b>AIROGS</b>	Fundus	Train set: Total: 101,442 Referable glaucoma: 3,270 No referable glaucoma: 98,172  Test set: Total: 11,290 Referable glaucoma: 1,602 No referable glaucoma: 8,134 Ungradable: 1,554	Classification	Public	<a href="#">link</a>
<b>BEH</b>	Fundus	Total: 634 Normal: 463 Glaucoma: 171	Classification	Public	<a href="#">link</a>
<b>DR-HAGIS</b>	Fundus	Total: 40 Glaucoma: 10 Hypertension: 10 DR: 10 AMD: 10	Classification Segmentation of the blood vessels	Public	<a href="#">link</a>

<b>Chaksu- IMAGE</b>	Fundus	Total: 1345	Segmentation of the OC and OD	Public	<a href="#">link</a>
<b>AGE</b>	AS-OCT	Total: 4800 Angle-closure: 960 Open-angle: 3840	Scleral spur localization Classification	Public upon registration	<a href="#">link</a>
<b>BIOMISA</b>	Funds and OCT	Total: 50  (normal, glaucoma, or suspect based on four different experts' opinion)	Classification	Public	<a href="#">link</a>
<b>GAMMA</b>	Fundus and OCT	Total: 300 Non-glaucoma: 100 Early- glaucoma:100 Progressive- glaucoma: 100	Classification Segmentation of the OC and OD Localization of the fovea	Public upon registration	<a href="#">link</a>
<b>CRFO</b>	Funds and OCT	9,268 OCT and 180 fundus scans	Classification	Public	<a href="#">link</a>
<b>GRAPE</b>	VFs, fundus, OCT measurement, and clinical information	Total: 263 Open-angle glaucoma (OAG): 254 Angle-closure glaucoma (ACG): 9	Classification Segmentation of the OD	Public	<a href="#">link</a>
<b>Harvard- GD500</b>	RNFLT maps and visual field mean deviation (MD)	Total: 500	Classification	Public upon registration	<a href="#">link</a>

**Table B. 2** Statistical analysis of the AUROC of the glaucoma detection studies surveyed in this study.

Year	2016	2017	2018	2019	2020	2021	2022	2023
<b>AUROC</b>								
<b>Range (min,max)</b>	0.92	(0.94,0.94)	(0.89, 0.98)	(0.85, 0.99)	(0.80, 1.00)	(0.80,0.99)	(0.84,0.99)	(0.86,1.00)
<b>Mean+STD</b>	0.92	0.94±0.002	0.94±0.036	0.94±0.042	0.95±0.050	0.93±0.057	0.94±0.052	0.95±0.036

**Table B. 3** Summary of top ten studies reported best AUROC.

Reference	Modality	Data	Dataset name or total number of data (if data is private)	Model	Performance AUC	Description
<b>Lee et al., 2020</b> <sup>172</sup>	SD-OCT	Private	282	NASNet	Total: 0.99 Early glaucoma: 0.98 Moderate-to-Severe glaucoma: 1.000	For each subject, 4 images were used as the input for the NASNet architecture, including (1) a GCIPL thickness map; (2) a GCIPL deviation map; (3) an RNFL thickness map; (4) an RNFL deviation map.
<b>Vijaya Kumar and Sharma, 2023</b> <sup>74</sup>	CFP	Public	ACRIMA	ResNet50	ACRIMA: 1.00	The output of different CNN model was fused to make the final decision
			RIM-ONE	AlexNet	RIM-ONE: 0.95	
			Harvard Dataverse (HVD)	VGG19	HVD: 0.93	
			Drishti	DenseNet-201	Drishti: 0.91	
				Inception-ResNet-v2		
<b>Z. Li et al., 2021</b> <sup>176</sup>	Ultra-widefield CFP (UWF)	Private	22,972	InceptionResNetV2	0.983–0.999	-
<b>Prabhakaran et al., 2022b</b> <sup>177</sup>	SD-OCT	Private	2,154	Depthwise Separable Convolution (DSC)	0.99	-
<b>Liu et al., 2019</b> <sup>9</sup>	CFP	Private	274,413	ResNet	0.99	-
<b>Ran et al., 2023</b> <sup>166</sup>	3D OCT	Private	9,326	3D DenseNet121	3D-DenseNet121: 0.794–0.991	Federated learning (FL) paradigm was used in this study.
				3D ResNet10	3D-ResNet10: 0.809–0.991	
				3D ResNet18	3D-ResNet18: 0.794–0.992	

**Table B. 3** Summary of top ten studies reported best AUROC (Continued).

Reference	Modality	Data	Dataset name or total number of data (if data is private)	Model	Performance	Description
<b>Hemelings et al., 2019</b> <sup>178</sup>	CFP	Private	8,433	ResNet-50	0.99	Active learning process was used in this study.
<b>Shamsan et al., 2023</b> <sup>179</sup>	CFP	Public	Ocular Recognition	DenseNet121	MobileNet: 0.93	The fusion of deep features of DL models were fused by handcrafted features.
			IDrID	MobileNet	DenseNet121: 0.94	
			HRF		Fused MobileNet and DenseNet121: 0.97	
<b>Feng Li et al., 2020</b> <sup>73</sup>	CFP+ medical history data	Private	26,585	ResNet101	Fused DenseNet121 and handcrafted: 0.99 0.992	
	OCT	Private	200	ResNet18 VGG16, A custom CNN with 24 layers	ResNet18: 0.99 VGG16: 0.99 A custom CNN with 24 layers: 0.99	
<b>Akter et al., 2022</b> <sup>110</sup>		Private				



## References

1. Bourne RRA, Steinmetz JD, Saylan M, et al. Causes of blindness and vision impairment in 2020 and trends over 30 years, and prevalence of avoidable blindness in relation to VISION 2020: The Right to Sight: An analysis for the Global Burden of Disease Study. *Lancet Glob Health*. 2021;9(2):e144-e160. doi:10.1016/S2214-109X(20)30489-7
2. Tham YC, Li X, Wong TY, Quigley HA, Aung T, Cheng CY. Global Prevalence of Glaucoma and Projections of Glaucoma Burden through 2040: A Systematic Review and Meta-Analysis. *Ophthalmology*. 2014;121(11):2081-2090. doi:10.1016/J.OPHTHA.2014.05.013
3. Lee SSY, Mackey DA. Glaucoma – risk factors and current challenges in the diagnosis of a leading cause of visual impairment. *Maturitas*. 2022;163:15-22. doi:https://doi.org/10.1016/j.maturitas.2022.05.002
4. Peivandi M, Zafarmandi S, Sheykhivand S, Danishvar S. Deep Learning for Detecting Multi-Level Driver Fatigue Using Physiological Signals: A Comprehensive Approach. *Sensors*. 2023;23:8171. doi:10.3390/s23198171
5. Dehghan Rouzi M, Moshiri B, Khoshnevisan M, et al. Breast Cancer Detection with an Ensemble of Deep Learning Networks Using a Consensus-Adaptive Weighting Method. *J Imaging*. 2023;9:247. doi:10.3390/jimaging9110247
6. Muhammad H, Fuchs TJ, Cuir N De, et al. Hybrid deep learning on single wide-field optical coherence tomography scans accurately classifies glaucoma suspects. *J Glaucoma*. 2017;26(12):1086.
7. Shibata N, Tanito M, Mitsuhashi K, et al. Development of a deep residual learning algorithm to screen for glaucoma from fundus photography. *Sci Rep*. 2018;8(1):14665. doi:10.1038/s41598-018-33013-w
8. Fu H, Cheng J, Xu Y, et al. Disc-Aware Ensemble Network for Glaucoma Screening From Fundus Image. *IEEE Trans Med Imaging*. 2018;PP:1. doi:10.1109/TMI.2018.2837012
9. Liu H, Liu, Wormstone I, et al. Development and Validation of a Deep Learning System to Detect Glaucomatous Optic Neuropathy Using Fundus Photographs. *JAMA Ophthalmol*. 2019;137:1353-1360. doi:10.1001/jamaophthalmol.2019.3501
10. Christopher M, Belghith A, Bowd C, et al. Performance of Deep Learning Architectures and Transfer Learning for Detecting Glaucomatous Optic Neuropathy in Fundus Photographs. *Sci Rep*. 2018;8(1):16685. doi:10.1038/s41598-018-35044-9
11. Coan LJ, Williams BM, Krishna Adithya V, et al. Automatic detection of glaucoma via fundus imaging and artificial intelligence: A review. *Surv Ophthalmol*. 2023;68(1):17-41. doi:10.1016/J.SURVOPHTHAL.2022.08.005
12. Zhang L, Tang L, Xia M, Cao G. The application of artificial intelligence in glaucoma diagnosis and prediction. *Front Cell Dev Biol*. 2023;11:1173094. doi:10.3389/FCELL.2023.1173094/BIBTEX
13. Guergueb T, Akhloufi MA. A Review of Deep Learning Techniques for Glaucoma Detection. *SN Comput Sci*. 2023;4(3):1-19. doi:10.1007/S42979-023-01734-Z/TABLES/10

14. Chen D, Anran E, Tan TF, et al. Applications of Artificial Intelligence and Deep Learning in Glaucoma. *Asia Pac J Ophthalmol (Phila)*. 2023;12(1):80-93. doi:10.1097/APO.0000000000000596
15. Scuderi GL, Cesareo M, Perdicchi A, Recupero SM. Standard automated perimetry and algorithms for monitoring glaucoma progression. *Prog Brain Res*. 2008;173:77-99. doi:10.1016/S0079-6123(08)01107-2
16. Zedan M, Zulkifley MA, Ibrahim A, M Moubark A, Mohamed Kamari NA, Abdani SR. Automated Glaucoma Screening and Diagnosis Based on Retinal Fundus Images Using Deep Learning Approaches: A Comprehensive Review. *Diagnostics*. 2023;13:2180. doi:10.3390/diagnostics13132180
17. Sivaswamy J, Krishnadas S, Chakravarty A, Joshi G, Ujjwal. A comprehensive retinal image dataset for the assessment of glaucoma from the optic nerve head analysis. *JSM Biomed Imaging Data Pap*. 2015;2.
18. Sivaswamy J, Krishnadas S, Joshi G, Jain M, Tabish A. *Drishti-GS: Retinal Image Dataset for Optic Nerve Head(ONH) Segmentation.*; 2014. doi:10.1109/ISBI.2014.6867807
19. Fumero F, Alayón S, Sanchez JL, Sigut J, Gonzalez-Hernandez M. *RIM-ONE: An Open Retinal Image Database for Optic Nerve Evaluation.*; 2011. doi:10.1109/CBMS.2011.5999143
20. Decencière E, Zhang X, Cazuguel G, et al. Feedback on a publicly distributed image database: The Messidor database. *Image Analysis & Stereology*. 2014;0. doi:10.5566/ias.1155
21. Orlando JI, Fu H, Barbosa Breda J, et al. REFUGE Challenge: A unified framework for evaluating automated methods for glaucoma assessment from fundus photographs. *Med Image Anal*. 2020;59:101570. doi:https://doi.org/10.1016/j.media.2019.101570
22. Almazroa A, Alodhayb S, Osman E, et al. Retinal fundus images for glaucoma analysis: the RIGA dataset. In: *Proc.SPIE*. Vol 10579. ; 2018:105790B. doi:10.1117/12.2293584
23. Budai A, Bock R, Maier A, Hornegger J, Michelson G. Robust Vessel Segmentation in Fundus Images. Wang Y, ed. *Int J Biomed Imaging*. 2013;2013:154860. doi:10.1155/2013/154860
24. Li N, Li T, Hu C, Wang K, Hong K. A Benchmark of Ocular Disease Intelligent Recognition: One Shot for Multi-disease Detection. In: ; 2021:177-193. doi:10.1007/978-3-030-71058-3\_11
25. Aumann S, Donner S, Fischer J, Müller F. Optical Coherence Tomography (OCT): Principle and Technical Realization. *High Resolution Imaging in Microscopy and Ophthalmology*. Published online August 14, 2019:59-85. doi:10.1007/978-3-030-16638-0\_3
26. Sethi A, Rashidisabet H, Hallak JA, Vajaranant TS. Which OCT parameters can best predict visual field progression in glaucoma? *Eye*. 2023;37(17):3523-3525. doi:10.1038/s41433-023-02547-3
27. Ran AR, Tham CC, Chan PP, et al. Deep learning in glaucoma with optical coherence tomography: a review. *Eye*. 2021;35(1):188. doi:10.1038/S41433-020-01191-5
28. Geevarghese A, Wollstein G, Ishikawa H, Schuman JS. Optical Coherence Tomography and Glaucoma. *Annu Rev Vis Sci*. 2021;7:693. doi:10.1146/ANNUREV-VISION-100419-111350

29. Raja H, Akram MU, Khawaja SG, Arslan M, Ramzan A, Nazir N. Data on OCT and fundus images for the detection of glaucoma. *Data Brief*. 2020;29:105342. doi:<https://doi.org/10.1016/j.dib.2020.105342>
30. Panda S, Cheong H, Tun T, et al. *Describing the Structural Phenotype of the Glaucomatous Optic Nerve Head Using Artificial Intelligence.*; 2020.
31. Hashimoto Y, Asaoka R, Kiwaki T, et al. Deep learning model to predict visual field in central 10° from optical coherence tomography measurement in glaucoma. *British Journal of Ophthalmology*. 2020;105:bjophthalmol-2019. doi:10.1136/bjophthalmol-2019-315600
32. Braeu F, Thiéry A, Tun T, et al. *Geometric Deep Learning to Identify the Critical 3D Structural Features of the Optic Nerve Head for Glaucoma Diagnosis.*; 2022.
33. Li F, Yang Y, Sun X, et al. Digital Gonioscopy Based on Three-dimensional Anterior-Segment OCT: An International Multicenter Study. *Ophthalmology*. 2022;129(1):45-53. doi:10.1016/J.OPHTHA.2021.09.018
34. Fu H, Baskaran M, Xu Y, et al. A Deep Learning System for Automated Angle-Closure Detection in Anterior Segment Optical Coherence Tomography Images. *Am J Ophthalmol*. 2019;203. doi:10.1016/j.ajo.2019.02.028
35. Yang Y, Wu Y, Guo C, et al. Diagnostic Performance of Deep Learning Classifiers in Measuring Peripheral Anterior Synchia Based on Swept Source Optical Coherence Tomography Images. *Front Med (Lausanne)*. 2022;8. doi:10.3389/FMED.2021.775711
36. Porporato N, Tun T, Baskaran M, et al. Towards ‘automated gonioscopy’: a deep learning algorithm for 360° angle assessment by swept-source optical coherence tomography. *British Journal of Ophthalmology*. 2021;106:bjophthalmol-2020. doi:10.1136/bjophthalmol-2020-318275
37. Richter GM, Wang RK. OCTA in Glaucoma. *Essentials in Ophthalmology*. Published online 2020:47-57. doi:10.1007/978-3-030-43847-0\_4
38. Bowd C, Belghith A, Zangwill L, et al. Deep Learning Image Analysis of Optical Coherence Tomography Angiography Measured Vessel Density Improves Classification of Healthy and Glaucoma Eyes. *Am J Ophthalmol*. 2021;236. doi:10.1016/j.ajo.2021.11.008
39. Lee SD, Lee JH, Choi YG, You HC, Kang JH, Jun CH. Machine learning models based on the dimensionality reduction of standard automated perimetry data for glaucoma diagnosis. *Artif Intell Med*. 2019;94:110-116. doi:10.1016/J.ARTMED.2019.02.006
40. Tékouabou SCK, Alaoui EAA, Chabbar I, Toulni H, Cherif W, Silkan H. Optimizing the early glaucoma detection from visual fields by combining preprocessing techniques and ensemble classifier with selection strategies. *Expert Syst Appl*. 2022;189:115975. doi:10.1016/J.ESWA.2021.115975
41. Li F, Song D, Chen H, et al. Development and clinical deployment of a smartphone-based visual field deep learning system for glaucoma detection. *npj Digital Medicine* 2020 3:1. 2020;3(1):1-8. doi:10.1038/s41746-020-00329-9
42. Pham QTM, Han JC, Park DY, Shin J. Multimodal Deep Learning Model of Predicting Future Visual Field for Glaucoma Patients. *IEEE Access*. 2023;11:19049-19058. doi:10.1109/ACCESS.2023.3248065
43. Berchuck SI, Mwanza JC, Warren JL. Diagnosing Glaucoma Progression With Visual Field Data Using a Spatiotemporal Boundary Detection Method. *J Am Stat Assoc*. 2019;114(527):1063-1074. doi:10.1080/01621459.2018.1537911

44. Berchuck SI, Mukherjee S, Medeiros FA. Estimating Rates of Progression and Predicting Future Visual Fields in Glaucoma Using a Deep Variational Autoencoder. *Scientific Reports* 2019 9:1. 2019;9(1):1-12. doi:10.1038/s41598-019-54653-6
45. Shon K, Sung KR, Shin JW. Can Artificial Intelligence Predict Glaucomatous Visual Field Progression? A Spatial–Ordinal Convolutional Neural Network Model. *Am J Ophthalmol*. 2022;233:124-134. doi:10.1016/J.AJO.2021.06.025
46. Xiong J, Li F, Song D, et al. Multimodal Machine Learning Using Visual Fields and Peripapillary Circular OCT Scans in Detection of Glaucomatous Optic Neuropathy. *Ophthalmology*. 2021;129. doi:10.1016/j.ophtha.2021.07.032
47. Wen JC, Lee CS, Keane PA, et al. Forecasting future Humphrey Visual Fields using deep learning. *PLoS One*. 2019;14(4). doi:10.1371/JOURNAL.PONE.0214875
48. Lim WS, Ho HY, Ho HC, et al. Use of multimodal dataset in AI for detecting glaucoma based on fundus photographs assessed with OCT: focus group study on high prevalence of myopia. *BMC Med Imaging*. 2022;22(1). doi:10.1186/S12880-022-00933-Z
49. Dixit A, Yohannan J, Boland M. Assessing Glaucoma Progression Using Machine Learning Trained on Longitudinal Visual Field and Clinical Data. *Ophthalmology*. 2020;128. doi:10.1016/j.ophtha.2020.12.020
50. Song D, Fu B, Li F, et al. Deep Relation Transformer for Diagnosing Glaucoma With Optical Coherence Tomography and Visual Field Function. *IEEE Trans Med Imaging*. 2021;PP. doi:10.1109/TMI.2021.3077484
51. Kihara Y, Montesano G, Chen A, et al. Policy-Driven, Multimodal Deep Learning for Predicting Visual Fields from the Optic Disc and Optical Coherence Tomography Imaging. *Ophthalmology*. 2022;129. doi:10.1016/j.ophtha.2022.02.017
52. Pei X, Zuo K, Li Y, Pang Z. A Review of the Application of Multi-modal Deep Learning in Medicine: Bibliometrics and Future Directions. *International Journal of Computational Intelligence Systems*. 2023;16(1):1-20. doi:10.1007/S44196-023-00225-6/FIGURES/13
53. Huang SC, Pareek A, Seyyedi S, Banerjee I, Lungren M. Fusion of medical imaging and electronic health records using deep learning: a systematic review and implementation guidelines. *NPJ Digit Med*. 2020;3. doi:10.1038/s41746-020-00341-z
54. An G, Omodaka K, Hashimoto K, et al. Glaucoma Diagnosis with Machine Learning Based on Optical Coherence Tomography and Color Fundus Images. *J Healthc Eng*. 2019;2019:1-9. doi:10.1155/2019/4061313
55. Yang HK, Kim YJ, Sung J, Kim DH, Kim K, Hwang JM. Efficacy for Differentiating Nonglaucomatous Versus Glaucomatous Optic Neuropathy Using Deep Learning Systems. *Am J Ophthalmol*. 2020;216. doi:10.1016/j.ajo.2020.03.035
56. Lee T, Jammal A, Mariottoni E, Medeiros F. Predicting Glaucoma Development With Longitudinal Deep Learning Predictions From Fundus Photographs. *Am J Ophthalmol*. 2021;225. doi:10.1016/j.ajo.2020.12.031
57. Medeiros F, Jammal A, Mariottoni E. Detection of Progressive Glaucomatous Optic Nerve Damage on Fundus Photographs with Deep Learning. *Ophthalmology*. 2020;128. doi:10.1016/j.ophtha.2020.07.045
58. Yoo TK, Ryu I, Kim J, Lee I, Kim HK. A deep learning approach for detection of shallow anterior chamber depth based on the hidden features of fundus photographs. *Comput Methods Programs Biomed*. 2022;219:106735. doi:10.1016/j.cmpb.2022.106735

59. Hao H, Zhao Y, Yan Q, et al. Angle-closure Assessment in Anterior Segment OCT Images via Deep Learning. *Med Image Anal.* 2021;69:101956. doi:10.1016/j.media.2021.101956
60. Imtiaz R, Khan T, Naqvi S, Arsalan M, Syed JN. Screening of Glaucoma Disease from Retinal Vessel Images using Semantic Segmentation. *Computers & Electrical Engineering.* 2020;91. doi:10.1016/j.compeleceng.2021.107036
61. N. V, .A M, Senthilkumaran T. A Novel Optic Disc and Optic Cup Segmentation Technique to Diagnose glaucoma using Deep Learning Convolutional Neural Network over Retinal Fundus Images. *Journal of King Saud University - Computer and Information Sciences.* 2021;34. doi:10.1016/j.jksuci.2021.02.003
62. Ali R, Sheng B, Li P, et al. Optic Disk and Cup Segmentation Through Fuzzy Broad Learning System for Glaucoma Screening. *IEEE Trans Industr Inform.* 2021;17(4):2476-2487. doi:10.1109/TII.2020.3000204
63. Shyla N S J, Emmanuel WRS. Glaucoma detection and classification using modified level set segmentation and pattern classification neural network. *Multimed Tools Appl.* 2022;82:1-19. doi:10.1007/s11042-022-13892-y
64. Noronha KP, Acharya UR, Nayak KP, Martis RJ, Bhandary S V. Automated classification of glaucoma stages using higher order cumulant features. *Biomed Signal Process Control.* 2014;10:174-183. doi:https://doi.org/10.1016/j.bspc.2013.11.006
65. Acharya UR, Ng EYK, Eugene LWJ, et al. Decision support system for the glaucoma using Gabor transformation. *Biomed Signal Process Control.* 2015;15:18-26. doi:https://doi.org/10.1016/j.bspc.2014.09.004
66. Issac A, Partha Sarathi M, Dutta MK. An adaptive threshold based image processing technique for improved glaucoma detection and classification. *Comput Methods Programs Biomed.* 2015;122(2):229-244. doi:https://doi.org/10.1016/j.cmpb.2015.08.002
67. Asaoka R, Murata H, Iwase A, Araie M. Detecting Preperimetric Glaucoma with Standard Automated Perimetry Using a Deep Learning Classifier. *Ophthalmology.* 2016;123. doi:10.1016/j.ophtha.2016.05.029
68. O'Shea K, Nash R. An Introduction to Convolutional Neural Networks. *Int J Res Appl Sci Eng Technol.* 2015;10(12):943-947. doi:10.22214/ijraset.2022.47789
69. Guo Y, Liu Y, Oerlemans A, Lao S, Wu S, Lew MS. Deep learning for visual understanding: A review. *Neurocomputing.* 2016;187:27-48. doi:10.1016/J.NEUCOM.2015.09.116
70. Yamashita R, Nishio M, Do RKG, Togashi K. Convolutional neural networks: an overview and application in radiology. *Insights Imaging.* 2018;9(4):611-629. doi:10.1007/s13244-018-0639-9
71. Diaz-Pinto A, Morales S, Naranjo V, Köhler T, Mossi J, Navea A. CNNs for automatic glaucoma assessment using fundus images: An extensive validation. *Biomed Eng Online.* 2019;18. doi:10.1186/s12938-019-0649-y
72. Shoukat A, Akbar S, Hassan SAE, Rehman A, Ayesha N. An Automated Deep Learning Approach to Diagnose glaucoma using Retinal Fundus Images. In: *2021 International Conference on Frontiers of Information Technology (FIT).* ; 2021:120-125. doi:10.1109/FIT53504.2021.00031
73. Li F, Yan L, Wang Y, et al. Deep learning-based automated detection of glaucomatous optic neuropathy on color fundus photographs. *Graefes Arch Clin Exp Ophthalmol.* 2020;258(4):851-867. doi:10.1007/S00417-020-04609-8

74. Vijaya Kumar V, Sharma L. Multi-stage glaucoma classification using pre-trained convolutional neural networks and voting-based classifier fusion. *Front Physiol.* 2023;14:1175881. doi:10.3389/fphys.2023.1175881
75. Zou Y, Wang Y, Kong X, Chen T, Chen J, Li Y. Deep Learner System Based on Focal Color Retinal Fundus Images to Assist in Diagnosis. *Diagnostics.* 2023;13:2985. doi:10.3390/diagnostics13182985
76. Mayya V, Kamath S S, Kulkarni U, Surya D, Acharya UR. An empirical study of preprocessing techniques with convolutional neural networks for accurate detection of chronic ocular diseases using fundus images. *Applied Intelligence.* 2022;53. doi:10.1007/s10489-022-03490-8
77. Subin P, Muthukannan P. Optimized convolution neural network based multiple eye disease detection. *Comput Biol Med.* 2022;146:105648. doi:10.1016/j.compbiomed.2022.105648
78. Zhu S, Lu B, Wang C, et al. Screening of Common Retinal Diseases Using Six-Category Models Based on EfficientNet. *Front Med (Lausanne).* 2022;9:808402. doi:10.3389/fmed.2022.808402
79. Han R, Cheng G, Zhang B, et al. Validating automated eye disease screening AI algorithm in community and in-hospital scenarios. *Front Public Health.* 2022;10:944967. doi:10.3389/fpubh.2022.944967
80. Dong L, He W, Zhang R, et al. Artificial Intelligence for Screening of Multiple Retinal and Optic Nerve Diseases. *JAMA Netw Open.* 2022;5(5):e229960-e229960. doi:10.1001/jamanetworkopen.2022.9960
81. Junjun H, Li C, Ye J, Qiao Y, Gu L. Multi-label ocular disease classification with a dense correlation deep neural network. *Biomed Signal Process Control.* 2021;63:102167. doi:10.1016/j.bspc.2020.102167
82. Gour N, Khanna P. Multi-class multi-label ophthalmological disease detection using transfer learning based convolutional neural network. *Biomed Signal Process Control.* 2020;66:102329. doi:10.1016/j.bspc.2020.102329
83. Demir F, Taşcı B. An Effective and Robust Approach Based on R-CNN+LSTM Model and NCAR Feature Selection for Ophthalmological Disease Detection from Fundus Images. *J Pers Med.* 2021;11. doi:10.3390/jpm11121276
84. Eslami Y, Mousavi Kouzahkanan Z, Farzinvash Z, et al. Deep Learning-Based Classification of Subtypes of Primary Angle-Closure Disease With Anterior Segment Optical Coherence Tomography. *J Glaucoma.* 2023;32(6):540-547. doi:10.1097/IJG.0000000000002194
85. Zhou R, Chuang A, Feldman R, Giancardo L. MVGL-Net: A generalizable multi-view convolutional network for anterior segment OCT. *Biomed Signal Process Control.* 2023;85:104778. doi:10.1016/j.bspc.2023.104778
86. Thiéry A, Braeu F, Tun T, Aung T, Girard M. Medical Application of Geometric Deep Learning for the Diagnosis of Glaucoma. *Transl Vis Sci Technol.* 2023;12:23. doi:10.1167/tvst.12.2.23
87. Mehta P, Petersen C, Wen J, et al. Automated Detection of Glaucoma With Interpretable Machine Learning Using Clinical Data and Multimodal Retinal Images. *Am J Ophthalmol.* 2021;231. doi:10.1016/j.ajo.2021.04.021

88. Kim JA, Yoon H, Lee D, et al. Development of a deep learning system to detect glaucoma using macular vertical optical coherence tomography scans of myopic eyes. *Sci Rep.* 2023;13. doi:10.1038/s41598-023-34794-5
89. Zang P, Hormel T, Hwang T, Bailey S, Huang D, Jia Y. Deep-learning-aided Diagnosis of DR, AMD, and Glaucoma based on Structural and Angiographic Optical Coherence Tomography. *Ophthalmology Science.* 2022;3:100245. doi:10.1016/j.xops.2022.100245
90. Jing G, Hsiao YT, Hsu WW, et al. A Study of the Interpretability of Fundus Analysis with Deep Learning-Based Approaches for Glaucoma Assessment. *Electronics (Basel).* 2023;12:2013. doi:10.3390/electronics12092013
91. Yu S, Xiao D, Frost S, Kanagasingam Y. Robust optic disc and cup segmentation with deep learning for glaucoma detection. *Computerized Medical Imaging and Graphics.* 2019;74:61-71. doi:https://doi.org/10.1016/j.compmedimag.2019.02.005
92. Civit-Masot J, Domínguez-Morales MJ, Vicente-Díaz S, Civit A. Dual Machine-Learning System to Aid Glaucoma Diagnosis Using Disc and Cup Feature Extraction. *IEEE Access.* 2020;8:127519-127529. doi:10.1109/ACCESS.2020.3008539
93. Juneja M, Singh S, Agarwal N, et al. Automated detection of glaucoma using deep learning convolution network (G-net). *Multimed Tools Appl.* 2020;79. doi:10.1007/s11042-019-7460-4
94. Hervella Á, Rouco J, Novo J, Ortega M. End-to-end multi-task learning for simultaneous optic disc and cup segmentation and glaucoma classification in eye fundus images. *Appl Soft Comput.* 2021;116:108347. doi:10.1016/j.asoc.2021.108347
95. M.B S, .M S, Raja S, et al. Segmentation and Classification of Glaucoma Using U-Net with Deep Learning Model. *J Healthc Eng.* 2022;2022:1-10. doi:10.1155/2022/1601354
96. Liu K, Zhang J. Cost-efficient and glaucoma-specific model by exploiting normal OCT images with knowledge transfer learning. *Biomed Opt Express.* 2023;14(12):6151-6171. doi:10.1364/BOE.500917
97. Qian X, Xian S, Yifei S, et al. External validation of a deep learning detection system for glaucomatous optic neuropathy: a real-world multicentre study. *Eye.* 2023;37. doi:10.1038/s41433-023-02622-9
98. Haider A, Arsalan M, Park C, Sultan H, Park KR. Exploring deep feature-blending capabilities to assist glaucoma screening. *Appl Soft Comput.* 2023;133:109918. doi:https://doi.org/10.1016/j.asoc.2022.109918
99. Vadduri M, Kuppusamy P. Enhancing Ocular Healthcare: Deep Learning-Based Multi-Class Diabetic Eye Disease Segmentation and Classification. *IEEE Access.* 2023;11:137881-137898. doi:10.1109/ACCESS.2023.3339574
100. Kumar VVNS, Harinath Reddy G, GiriPrasad MN. A novel glaucoma detection model using U-net++-based segmentation and ResNet with GRU-based optimized deep learning. *Biomed Signal Process Control.* 2023;86:105069. doi:https://doi.org/10.1016/j.bspc.2023.105069
101. Prananda A, Frannita E, Hutami A, Maarif M, Fitriyani NL, Syafrudin M. Retinal Nerve Fiber Layer Analysis Using Deep Learning to Improve Glaucoma Detection in Eye Disease Assessment. *Applied Sciences.* 2023;13:37. doi:10.3390/app13010037
102. Weng W, Zhu X. U-Net: Convolutional Networks for Biomedical Image Segmentation. *IEEE Access.* 2015;9:16591-16603. doi:10.1109/ACCESS.2021.3053408
103. Chen LC, Papandreou G, Kokkinos I, Murphy K, Yuille A. DeepLab: Semantic Image Segmentation with Deep Convolutional Nets, Atrous Convolution, and Fully Connected

- CRFs. *IEEE Trans Pattern Anal Mach Intell.* 2016;PP.  
doi:10.1109/TPAMI.2017.2699184
104. Badrinarayanan V, Kendall A, Cipolla R. SegNet: A Deep Convolutional Encoder-Decoder Architecture for Image Segmentation. *IEEE Trans Pattern Anal Mach Intell.* 2015;39(12):2481-2495. doi:10.1109/TPAMI.2016.2644615
  105. Fu H, Cheng J, Xu Y, Wong DWK, Liu J, Cao X. Joint Optic Disc and Cup Segmentation Based on Multi-Label Deep Network and Polar Transformation. *IEEE Trans Med Imaging.* 2018;37(7):1597-1605. doi:10.1109/TMI.2018.2791488
  106. Tulsani A, Kumar P, Pathan S. Automated segmentation of optic disc and optic cup for glaucoma assessment using improved UNET++ architecture. *Biocybern Biomed Eng.* 2021;41. doi:10.1016/j.bbe.2021.05.011
  107. Martins J, Cardoso JS, Soares F. Offline computer-aided diagnosis for Glaucoma detection using fundus images targeted at mobile devices. *Comput Methods Programs Biomed.* 2020;192:105341. doi:https://doi.org/10.1016/j.cmpb.2020.105341
  108. Tabassum M, Khan T, Arsalan M, et al. CDED-Net: Joint Segmentation of Optic Disc and Optic Cup for Glaucoma Screening. *IEEE Access.* 2020;PP.  
doi:10.1109/ACCESS.2020.2998635
  109. Panda S, Cheong H, Tun T, et al. The Three-Dimensional Structural Configuration of the Central Retinal Vessel Trunk and Branches as a Glaucoma Biomarker. *Am J Ophthalmol.* 2022;240. doi:10.1016/j.ajo.2022.02.020
  110. Akter N, Fletcher J, Perry S, Simunovic M, Briggs N, Roy M. Glaucoma diagnosis using multi-feature analysis and a deep learning technique. *Sci Rep.* 2022;12.  
doi:10.1038/s41598-022-12147-y
  111. Raja H, Akram MU, Shaukat A, et al. Extraction of Retinal Layers Through Convolution Neural Network (CNN) in an OCT Image for Glaucoma Diagnosis. *J Digit Imaging.* 2020;33(6):1428-1442. doi:10.1007/s10278-020-00383-5
  112. Asano S, Asaoka R, Murata H, et al. Predicting the central 10 degrees visual field in glaucoma by applying a deep learning algorithm to optical coherence tomography images. *Sci Rep.* 2021;11:2214. doi:10.1038/s41598-020-79494-6
  113. Kamalipour A, Moghimi S, Khosravi P, et al. Deep Learning Estimation of 10-2 Visual Field Map Based on Circumpapillary Retinal Nerve Fiber Layer Thickness Measurements. *Am J Ophthalmol.* 2022;246. doi:10.1016/j.ajo.2022.10.013
  114. Mariotoni E, Datta S, Dov D, et al. Artificial Intelligence Mapping of Structure to Function in Glaucoma. *Transl Vis Sci Technol.* 2020;9:19. doi:10.1167/tvst.9.2.19
  115. Christopher M, Bowd C, Belghith A, et al. Deep Learning Approaches Predict Glaucomatous Visual Field Damage from Optical Coherence Tomography Optic Nerve Head Enface Images and Retinal Nerve Fiber Layer Thickness Maps. *Ophthalmology.* 2019;127. doi:10.1016/j.ophtha.2019.09.036
  116. Wang X, Chen H, Ran AR, et al. Towards multi-center glaucoma OCT image screening with semi-supervised joint structure and function multi-task learning. *Med Image Anal.* 2020;63:101695. doi:https://doi.org/10.1016/j.media.2020.101695
  117. Thompson A, Jammal A, Berchuck S, Mariotoni E, Medeiros F. Assessment of a Segmentation-Free Deep Learning Algorithm for Diagnosing Glaucoma From Optical Coherence Tomography Scans. *JAMA Ophthalmol.* 2020;138.  
doi:10.1001/jamaophthalmol.2019.5983



118. Ran A, Cheung C, Wang X, et al. Detection of glaucomatous optic neuropathy with spectral-domain optical coherence tomography: a retrospective training and validation deep-learning analysis. *Lancet Digit Health*. 2019;1:e172-e182. doi:10.1016/S2589-7500(19)30085-8
119. Mariottoni EB, Datta S, Shigueoka LS, et al. Deep Learning–Assisted Detection of Glaucoma Progression in Spectral-Domain OCT. *Ophthalmol Glaucoma*. 2023;6(3):228-238. doi:https://doi.org/10.1016/j.ogla.2022.11.004
120. Hussain S, Chua J, Wong D, et al. Predicting glaucoma progression using deep learning framework guided by generative algorithm. *Sci Rep*. 2023;13. doi:10.1038/s41598-023-46253-2
121. Goodfellow I, Pouget-Abadie J, Mirza M, et al. Generative Adversarial Networks. *Commun ACM*. 2014;63(11):139-144. doi:10.1145/3422622
122. Pan Z, Yu W, Yi X, Khan A, Yuan F, Zheng Y. Recent Progress on Generative Adversarial Networks (GANs): A Survey. *IEEE Access*. 2019;7:36322-36333. doi:10.1109/ACCESS.2019.2905015
123. Chang CW, Chang CY, Lin YY, Su WW, Chen H. A Glaucoma Detection System Based on Generative Adversarial Network and Incremental Learning. *Applied Sciences*. 2023;13:2195. doi:10.3390/app13042195
124. Chen Z, Pan Y, Xia Y. Reconstruction-Driven Dynamic Refinement Based Unsupervised Domain Adaptation for Joint Optic Disc and Cup Segmentation. *IEEE J Biomed Health Inform*. 2023;27(7):3537-3548. doi:10.1109/JBHI.2023.3266576
125. Liu B, Pan D, Shuai Z, Song H. ECSD-Net: A joint optic disc and cup segmentation and glaucoma classification network based on unsupervised domain adaptation. *Comput Methods Programs Biomed*. 2021;213:106530. doi:10.1016/j.cmpb.2021.106530
126. Wang S, Yu L, Yang X, Fu CW, Heng PA. Patch-Based Output Space Adversarial Learning for Joint Optic Disc and Cup Segmentation. *IEEE Trans Med Imaging*. 2019;PP:1. doi:10.1109/TMI.2019.2899910
127. Diaz-Pinto A, Colomer A, Naranjo V, Morales S, Xu Y, Frangi AF. Retinal Image Synthesis and Semi-Supervised Learning for Glaucoma Assessment. *IEEE Trans Med Imaging*. 2019;38(9):2211-2218. doi:10.1109/TMI.2019.2903434
128. Galassi A, Lippi M, Torroni P. Attention in Natural Language Processing. *IEEE Trans Neural Netw Learn Syst*. 2021;32(10):4291-4308. doi:10.1109/TNNLS.2020.3019893
129. Bahdanau D, Cho K, Bengio Y. Neural Machine Translation by Jointly Learning to Align and Translate. *ArXiv*. 2014;1409.
130. Komal S, Ganesan A, Oates T. *Improving Visual Reasoning with Attention Alignment.*; 2019. doi:10.1007/978-3-030-33720-9\_17
131. Lee YJ, Sun S, Kim YK, Jeoung JW, Park KH. Diagnostic ability of macular microvasculature with swept-source OCT angiography for highly myopic glaucoma using deep learning. *Scientific Reports* 2023 13:1. 2023;13(1):1-10. doi:10.1038/s41598-023-32164-9
132. Dosovitskiy A, Beyer L, Kolesnikov A, et al. An Image is Worth 16x16 Words: Transformers for Image Recognition at Scale. *ICLR 2021 - 9th International Conference on Learning Representations*. Published online October 22, 2020. Accessed January 20, 2024. <https://arxiv.org/abs/2010.11929v2>

133. Zhenzhen L, Miao J, Dong J, et al. Automatic Multilabel Classification of Multiple Fundus Diseases Based on Convolutional Neural Network With Squeeze-and-Excitation Attention. *Transl Vis Sci Technol*. 2023;12:22. doi:10.1167/tvst.12.1.22
134. Xu X, Guan yu, Li J, Zerui M, Zhang L, Li L. Automatic glaucoma detection based on transfer induced attention network. *Biomed Eng Online*. 2021;20. doi:10.1186/s12938-021-00877-5
135. Zhang Y, Luo L, Dou Q, Heng PA. Triplet attention and dual-pool contrastive learning for clinic-driven multi-label medical image classification. *Med Image Anal*. 2023;86:102772. doi:10.1016/j.media.2023.102772
136. García Pardo JG, Colomer A, Naranjo V. Glaucoma Detection from Raw SD-OCT Volumes: A Novel Approach Focused on Spatial Dependencies. *Comput Methods Programs Biomed*. 2020;200:105855. doi:10.1016/j.cmpb.2020.105855
137. Fan R, Alipour K, Bowd C, et al. Detecting Glaucoma from Fundus Photographs Using Deep Learning without Convolutions: Transformer for Improved Generalization. *Ophthalmology Science*. 2023;3(1):100233. doi:https://doi.org/10.1016/j.xops.2022.100233
138. Hwang E, Chen D, Han Y, Jia L, Shan J. Multi-Dataset Comparison of Vision Transformers and Convolutional Neural Networks for Detecting Glaucomatous Optic Neuropathy from Fundus Photographs. *Bioengineering*. 2023;10:1266. doi:10.3390/bioengineering10111266
139. D'Souza G, P C S, Pandya M. AlterNet-K: a small and compact model for the detection of glaucoma. *Biomed Eng Lett*. 2023;14. doi:10.1007/s13534-023-00307-6
140. Zia A, Mahum R, Ahmad N, Awais M, Alshamrani AM. Eye diseases detection using deep learning with BAM attention module. *Multimed Tools Appl*. Published online 2023. doi:10.1007/s11042-023-17839-9
141. Abbas Q, Albathan M, Altameem A, Almakki R, Hussain A. Deep-Ocular: Improved Transfer Learning Architecture Using Self-Attention and Dense Layers for Recognition of Ocular Diseases. *Diagnostics*. 2023;13:3165. doi:10.3390/diagnostics13203165
142. Rodríguez M, Al Marzouqi H, Liatsis P. Multi-Label Retinal Disease Classification Using Transformers. *IEEE J Biomed Health Inform*. 2022;PP. doi:10.1109/JBHI.2022.3214086
143. Li L, Xu M, Liu H, et al. A Large-Scale Database and a CNN Model for Attention-Based Glaucoma Detection. *IEEE Trans Med Imaging*. 2020;39(2):413-424. doi:10.1109/TMI.2019.2927226
144. Guo X, Li J, Lin Q, Tu Z, Hu X, Che S. Joint optic disc and cup segmentation using feature fusion and attention. *Comput Biol Med*. 2022;150. doi:10.1016/J.COMPBIOMED.2022.106094
145. Bhattacharya R, Hussain R, Chatterjee A, Paul D, Chatterjee S, Dey D. PY-Net: Rethinking Segmentation Frameworks with Dense Pyramidal Operations for Optic Disc and Cup segmentation from Retinal Fundus Images. *Biomed Signal Process Control*. 2023;85. doi:10.1016/j.bspc.2023.104895
146. Zhou W, Ji J, Jiang Y, Wang J, Qi Q, Yi Y. EARDS: EfficientNet and attention-based residual depth-wise separable convolution for joint OD and OC segmentation. *Front Neurosci*. 2023;17:1139181. doi:10.3389/fnins.2023.1139181
147. Sabharwal J, Hou K, Herbert P, et al. A deep learning model incorporating spatial and temporal information successfully detects visual field worsening using a consensus based approach. *Scientific Reports 2023 13:1*. 2023;13(1):1-9. doi:10.1038/s41598-023-28003-6

148. Hou K, Bradley C, Herbert P, et al. Predicting Visual Field Worsening with Longitudinal OCT Data Using a Gated Transformer Network. *Ophthalmology*. 2023;130(8):854-862. doi:10.1016/J.OPHTHA.2023.03.019
149. Hu X, Zhang LX, Gao L, et al. GLIM-Net: Chronic Glaucoma Forecast Transformer for Irregularly Sampled Sequential Fundus Images. *IEEE Trans Med Imaging*. 2023;PP:1. doi:10.1109/TMI.2023.3243692
150. Köhler T, Bock R, Hornegger J, Michelson G. Computer-Aided Diagnostics and Pattern Recognition: Automated Glaucoma Detection. In: *Teleophthalmology in Preventive Medicine*. ; 2015:93-104. doi:10.1007/978-3-662-44975-2\_9
151. Sreng S, Maneerat N, Hamamoto K, Win K. Deep Learning for Optic Disc Segmentation and Glaucoma Diagnosis on Retinal Images. *Applied Sciences*. 2020;10:4916. doi:10.3390/app10144916
152. Zilly J, Buhmann JM, Mahapatra D. Glaucoma detection using entropy sampling and ensemble learning for automatic optic cup and disc segmentation. *Computerized Medical Imaging and Graphics*. 2017;55:28-41. doi:https://doi.org/10.1016/j.compmedimag.2016.07.012
153. Marschall S, Sander B, Mogensen M, Jørgensen TM, Andersen PE. Optical coherence tomography—current technology and applications in clinical and biomedical research. *Analytical and Bioanalytical Chemistry* 2011 400:9. 2011;400(9):2699-2720. doi:10.1007/S00216-011-5008-1
154. Pardo JGG, del Amor R, Colomer A, Verdú-Monedero R, Morales-Sánchez J, Naranjo V. Circumpapillary OCT-focused hybrid learning for glaucoma grading using tailored prototypical neural networks. *Artif Intell Med*. 2021;118:102132. doi:10.1016/j.artmed.2021.102132
155. Cho H, Hwang Y, Chung J, et al. Deep Learning Ensemble Method for Classifying Glaucoma Stages Using Fundus Photographs and Convolutional Neural Networks. *Curr Eye Res*. 2021;46:1-9. doi:10.1080/02713683.2021.1900268
156. Rashidisabet H, Sethi A, Jindarak P, et al. Validating the Generalizability of Ophthalmic Artificial Intelligence Models on Real-World Clinical Data. *Transl Vis Sci Technol*. 2023;12:8. doi:10.1167/tvst.12.11.8
157. Hemelings R, Elen B, Schuster AK, et al. A generalizable deep learning regression model for automated glaucoma screening from fundus images. *NPJ Digit Med*. 2023;6(1):112. doi:10.1038/s41746-023-00857-0
158. Yu T, Min S, Yan L, Ava K, Tobias E, Mengyu W. FairSeg: A Large-Scale Medical Image Segmentation Dataset for Fairness Learning Using Segment Anything Model with Fair Error-Bound Scaling. In: *International Conference on Learning Representations (ICLR)*. ; 2024.
159. Maetschke S, Antony B, Ishikawa H, Wollstein G, Schuman J, Garnavi R. A feature agnostic approach for glaucoma detection in OCT volumes. *PLoS One*. 2019;14(7):e0219126-. https://doi.org/10.1371/journal.pone.0219126
160. Wu J, Fang H, Li F, et al. *GAMMA Challenge: Glaucoma GrAding from Multi-Modality ImAges*.; 2022.
161. Yan L, Min S, Yu T, Tobias E, Mengyu W. Harvard Glaucoma Detection and Progression: A Multimodal Multitask Dataset and Generalization-Reinforced Semi-Supervised Learning. In: *Proceedings of the IEEE/CVF International Conference on Computer Vision*. ; 2023.

162. Yan L, Yu T, Min S, et al. Harvard Glaucoma Fairness: A Retinal Nerve Disease Dataset for Fairness Learning and Fair Identity Normalization. In: *ArXiv Preprint ArXiv:2306.09264*. ; 2023.
163. Yan L, Yu T, Min S, Tobias E, Mengyu W. Harvard Eye Fairness: A Large-Scale 3D Imaging Dataset for Equitable Eye Diseases Screening and Fair Identity Scaling. In: ; 2023.
164. Parnami A, Lee M. Learning from Few Examples: A Summary of Approaches to Few-Shot Learning. Published online March 7, 2022. Accessed January 20, 2024. <https://arxiv.org/abs/2203.04291v1>
165. Wen J, Zhang Z, Lan Y, Cui Z, Cai J, Zhang W. A survey on federated learning: challenges and applications. *International Journal of Machine Learning and Cybernetics*. 2023;14(2):513-535. doi:10.1007/s13042-022-01647-y
166. Ran AR, Wang X, Chan PP, et al. Developing a privacy-preserving deep learning model for glaucoma detection: a multicentre study with federated learning. *British Journal of Ophthalmology*. Published online October 19, 2023:bjo-2023-324188. doi:10.1136/bjo-2023-324188
167. Gawlikowski J, Tassi CRN, Ali M, et al. A Survey of Uncertainty in Deep Neural Networks. *Artif Intell Rev*. 2021;56:1513-1589. doi:10.1007/s10462-023-10562-9
168. Olivier A, Shields MD, Graham-Brady L. Bayesian neural networks for uncertainty quantification in data-driven materials modeling. *Comput Methods Appl Mech Eng*. 2021;386:114079. doi:10.1016/J.CMA.2021.114079
169. Mehrtash A, Wells WM, Tempany CM, Abolmaesumi P, Kapur T. Confidence Calibration and Predictive Uncertainty Estimation for Deep Medical Image Segmentation. *IEEE Trans Med Imaging*. 2019;39(12):3868-3878. doi:10.1109/TMI.2020.3006437
170. Dwaracherla V, Wen Z, Osband I, Lu X, Asghari SM, Van Roy B. Ensembles for Uncertainty Estimation: Benefits of Prior Functions and Bootstrapping. Published online June 8, 2022. Accessed January 20, 2024. <https://arxiv.org/abs/2206.03633v1>
171. Chai Y, Bian Y, Liu H, Li J, Xu J. Glaucoma diagnosis in the Chinese context: An uncertainty information-centric Bayesian deep learning model. *Inf Process Manag*. 2021;58(2):102454. doi:https://doi.org/10.1016/j.ipm.2020.102454
172. Lee J, Kim YK, Park K, Jeoung JW. Diagnosing Glaucoma With Spectral-Domain Optical Coherence Tomography Using Deep Learning Classifier. *J Glaucoma*. 2020;29:1. doi:10.1097/IJG.0000000000001458
173. Jin K, Huang X, Zhou J, et al. FIVES: A Fundus Image Dataset for Artificial Intelligence based Vessel Segmentation. *Sci Data*. 2022;9(1):475. doi:10.1038/s41597-022-01564-3
174. Hassan T, Akram MU, Werghi N, Nazir MN. RAG-FW: A Hybrid Convolutional Framework for the Automated Extraction of Retinal Lesions and Lesion-Influenced Grading of Human Retinal Pathology. *IEEE J Biomed Health Inform*. 2021;25(1):108-120. doi:10.1109/JBHI.2020.2982914
175. Hassan T, Akram MU, Masood MF, Yasin U. Deep structure tensor graph search framework for automated extraction and characterization of retinal layers and fluid pathology in retinal SD-OCT scans. *Comput Biol Med*. 2019;105:112-124. doi:https://doi.org/10.1016/j.combiomed.2018.12.015
176. Li Z, Guo C, Lin D, et al. Deep learning for automated glaucomatous optic neuropathy detection from ultra-widefield fundus images. *Br J Ophthalmol*. 2021;105(11):1548-1554. doi:10.1136/BJOPHTHALMOL-2020-317327

177. Prabhakaran S, Gopi V, Ponnusamy P. Redundancy reduced depthwise separable convolution for glaucoma classification using OCT images. *Biomed Signal Process Control*. 2022;71:103192. doi:10.1016/j.bspc.2021.103192
178. Hemelings R, Elen B, Barbosa-Breda J, et al. Accurate prediction of glaucoma from colour fundus images with a convolutional neural network that relies on active and transfer learning. *Acta Ophthalmol*. 2019;98. doi:10.1111/aos.14193
179. Shamsan A, Senan E, Shatnawi H. Automatic Classification of Colour Fundus Images for Prediction Eye Disease Types Based on Hybrid Features. *Diagnostics*. 2023;13:1706. doi:10.3390/diagnostics13101706