

HEDI: First-Time Clinical Application and Results of a Biomechanical Evaluation and Visualisation Tool for Incisional Hernia Repair

Philipp D. Lösel^{1*†}, Jacob J. Relle^{2,3†}, Samuel Voß⁴, Ramesch Raschidi⁵, Regine Nessel⁶, Johannes Görich⁷, Mark O. Wielpütz^{8,9}, Thorsten Löffler¹⁰, Vincent Heuveline^{2,3}, Friedrich Kallinowski¹¹

¹Department of Materials Physics, Research School of Physics, The Australian National University; 60 Mills Rd, Acton ACT 2601, Australia.

²Engineering Mathematics and Computing Lab (EMCL), Interdisciplinary Center for Scientific Computing (IWR), Heidelberg University; Im Neuenheimer Feld 205, 69120 Heidelberg, Germany.

³Data Mining and Uncertainty Quantification (DMQ), Heidelberg Institute for Theoretical Studies (HITS); Schloss-Wolfsbrunnenweg 35, 69118 Heidelberg, Germany.

⁴Forschungscampus STIMULATE, Department of Fluid Dynamics and Technical Flows, Otto von Guericke University Magdeburg; Universitätsplatz 2, 39106 Magdeburg, Germany.

⁵Departement Chirurgie, Kantonsspital Graubünden; Spitalstrasse 5, 8880 Walenstadt, Switzerland.

⁶General, Visceral and Pediatric Surgery, Klinikum Am Gesundbrunnen; 74078 Heilbronn, Germany.

⁷Radiological Center, Kellereistrasse 32-34, 69412 Eberbach, Germany.

⁸Diagnostic and Interventional Radiology, Heidelberg University Hospital; Im Neuenheimer Feld 420, 69120 Heidelberg, Germany.

⁹Translational Lung Research Center (TLRC) Heidelberg, German Center for Lung Research (DZL); Im Neuenheimer Feld 130.3, 69120 Heidelberg, Germany.

¹⁰General and Visceral Surgery, GRN Hospital; Scheuerbergstrasse 3, 69412 Eberbach, Germany.

¹¹General, Visceral and Transplantation Surgery, Heidelberg University Hospital; Im Neuenheimer Feld 420, 69120 Heidelberg, Germany.

*Corresponding author: Philipp D. Lösel; Email: philipp.loesel@anu.edu.au

†These authors contributed equally to this work.

Abstract

Abdominal wall defects often lead to pain, discomfort, and recurrence of incisional hernias, resulting in significant morbidity and repeated surgical repairs worldwide. Mesh repair for large hernias is usually based on the defect area with a fixed overlap, neglecting biomechanical factors such as muscle activation, intra-abdominal pressure, tissue elasticity, and abdominal wall distension. To address this issue, we present a biomechanical approach to incisional hernia repair that takes into account the unstable abdominal wall. Additionally, we introduce HEDI, a tool that uses computed tomography with Valsalva maneuver to automatically detect and assess hernia size, volume, and abdominal wall instability. Our first clinical application of HEDI in the preoperative evaluation of 31 patients shows significantly improved success rates compared to reported rates, with all patients remaining pain-free and experiencing no hernia recurrence after three years of follow-up.

Introduction

Incisional hernia repair is often associated with chronic pain and high recurrence rates of 22-32%¹⁻³. This is mostly due to an insufficient mechanical strength at the mesh-tissue interface. Despite the availability of various mesh types⁴, surgical techniques⁵, and fixation methods, each with its own advantages and disadvantages^{1,6}, the success of the repair largely depends on the size and location

of the mesh used. If the mesh is too small or fixed under tension, it can lead to postoperative complications.

Preoperative manual assessment is commonly used to evaluate hernias and determine the risks of postoperative complications^{7,8}. However, this process is time-consuming, challenging, and observer-dependent^{9,10}.

Customising the mesh to the unstable area of the abdominal wall while accounting for cyclical loading is crucial for achieving a durable and biomechanically stable repair^{11,12}. It is important to note that the unstable area is often larger than the hernial orifice, and the hernia opening may not be centred within this area (Fig. 1 and 2). Using a mesh that only overlaps the defect area with a fixed margin can create weak spots, increasing the risk of recurrence (Fig. 1). Unfortunately, conventional approaches do not consider this factor, and there are currently no robust, fast, and automated preoperative evaluation techniques for hernias.

While pore size and mesh weight are considered critical factors, mesh size is typically selected to cover the defect area with a 5 to 7 cm overlap¹³. However, insufficient fixation of the mesh in unstable areas can lead to mesh sliding, shakedown, or ratcheting due to cyclic loading from external forces such as coughing or jumping. These forces transfer energy into the elastic-plastic structure of the composite material, ultimately leading to mesh failure^{14,15}. To prevent sliding, the mesh must a) cover the entire unstable abdominal wall area and all strain hotspots, and b) be securely fixed in areas of low displacement and distortion, or with reinforced fixation. The mesh-to-defect area ratio is also a critical factor in biomechanical approaches, such as the GRIP concept¹¹, where a lower ratio increases the risk of recurrence in elastic tissue. Tissue elasticity can be assessed through tissue distension, and greater elasticity, indicated by larger displacement under pulse loading, requires a larger mesh-to-defect area ratio or reinforced fixation for a successful repair. However, manual evaluation of CT scans is time-consuming and can impede preoperative assessment.

To address these issues, we developed HEDI (Hernia Evaluation, Detection, and Imaging). HEDI evaluates and visualises the unstable abdominal wall, hernia size, and hernia volume utilising abdominal computed tomography (CT) in combination with the Valsalva maneuver (Fig. 1). The Valsalva maneuver increases the size and volume of a hernia and induces strain, revealing weaknesses in the surrounding tissue¹⁶. In this study, we define the unstable abdominal wall as the area of displacement greater than 15 mm during the Valsalva maneuver. In our first-time clinical application of HEDI, all 31 patients with available follow-up data were pain-free and showed no evidence of hernia recurrence after three years (Fig. 3).

Results

Valsalva maneuver, segmentation, and registration of the unstable abdominal wall

The development of HEDI involved 141 patients (67 women and 74 men) with an average age of 62 ± 13 (\pm standard deviation) years. All patients underwent two consecutive CT scans: one in tidal expiration (at rest) and another during a forced Valsalva maneuver, using either the Siemens SOMATOM Emotion 16 or Siemens SOMATOM Force CT scanner (Fig. 1 and 4). All patients were evaluated manually¹¹. HEDI was not applicable in seven patients due to missing scans at rest or during the Valsalva maneuver, or different slice thicknesses between both scans. Additionally, 20 patients had flawed results due to scanning errors, such as different scaling, shift, or truncation of the abdomen (see “Inapplicable CT scans”, Fig. 5). For the remaining 114 patients, the peak kilovoltage (kVp) ranged from 80 to 130, with an average of 109 ± 5 kVp. The exposure times ranged from 500 to 600 ms, with an average of 593 ± 26 ms. The slices were 1 or 5 mm thick, and the pixel spacing

averaged 0.85 ± 0.1 mm in the X and Y directions. In both cases, Biomedisa's deep learning module^{17,22} was used to segment the four muscle regions, the abdominal cavity volume, and the hernia volume (see "Automatic segmentation", Fig. 1 and 2). Volumes and loss of domain ratios were calculated, and masks of the whole body were generated by thresholding the CT scans. These masks were used to determine the displacement field using symmetric diffeomorphic registration between the CT scans at rest and during the Valsalva maneuver (see "Symmetric diffeomorphic registration", Fig. 1, 2 and 6)¹⁸. For both instances, a 3D model of the abdominal surface was created, where areas with displacement greater than 15 mm were coloured in red, yellow, and white, while areas with displacement less than 15 mm were coloured in cyan and blue. Additionally, the Green-Lagrange strain tensor was calculated based on the displacement field. The magnitude of the displacement field and the maximum principal strain of each local strain tensor were visualised using ParaView 5.11 and annotated with hernia-related characteristics (Fig. 1).

HEDI integrates all methods into a single tool. Figure 4 illustrates the HEDI workflow. The final HEDI result is obtained by arranging screenshots of the individual steps alongside tomographic slices that display the largest area of the hernia sac (Fig. 1).

Clinical application

Between March 2019 and July 2020, 31 patients (13 women and 18 men, average age of 58 ± 12 years) of this study underwent surgery considering both the preoperative evaluation using HEDI and the GRIP concept, with three-year follow-up data available. The respective hernia related sizes were determined manually (at least by three observers) and with HEDI. Out of these 31 patients, 18 had primary repairs, and 13 had recurrent repairs, with a total of 55 risk factors for recurrence¹⁹. Six patients were immunosuppressed, and four were transplant recipients. Twenty-three patients had incisional hernias wider than 10 cm, and eight had hernias between 4 and 10 cm in width. The average clinically assessed defect area was 210 ± 136 cm² (median: 181 cm², average width: 13 cm, average length: 19 cm). The average unstable abdominal wall area determined by HEDI was 610 ± 488 cm² (median: 470 cm²). The average computation time was 5 minutes 32 seconds using an Intel® Core™ i7-13700K Processor and an NVIDIA GeForce RTX 4080. In all cases, a Dynamesh® CICAT hernia mesh was used for repair, placed in a retromuscular, preperitoneal position. The average mesh size used was 1009 ± 376 cm² (median: 1060 cm², width range: 15-49 cm, length range: 30-49 cm). The minimum mesh extension over the hernia orifice averaged at 6.2 ± 1.8 cm (median: 6 cm), but varied significantly depending on the hernia orifice's location within the unstable abdominal wall (Fig. 1). A posterior release was necessary in 29 cases. Three cases required a sandwich repair (two with a concomitant parastomal hernia and one for a 25 x 25 cm² opening with a 93% loss of domain). The mesh-defect area ratio was 6 ± 2.5 (median: 5.5). Strain values for each patient were graphically depicted from the HEDI result, and hotspots were identified and addressed using fixation elements (average number of points: 127 ± 69 , median: 115). Pain scores were collected from all patients before surgery and at increasing intervals up to three years after surgery. All 31 patients reported no pain and showed no evidence of hernia recurrence after three years of follow-up (Fig. 3).

Discussion

The study highlights the effectiveness of using HEDI to enhance preoperative evaluations for incisional hernia repair, providing a more comprehensive understanding of the biomechanical support required for a stable repair.

From a surgical perspective, HEDI introduces novel possibilities for tailoring mesh fixation to individual patient characteristics.

First and foremost, conventional approaches often determine mesh size and placement based solely on the hernia opening with a fixed overlap, represented by magenta ellipses in Fig. 1. However, our results emphasise the need for a substantially larger mesh to effectively cover the patient's entire unstable abdominal wall and strain hotspots, as indicated by green ellipses in Fig. 1.

Secondly, it's crucial to recognize that the hernia opening may not necessarily align with the centre of the unstable abdominal wall, as illustrated in Fig. 2. Relying solely on hernia opening coverage is insufficient, as this could position the mesh in unstable regions, making it vulnerable to destabilisation over time, particularly under cyclic loading conditions like coughing or jumping.

Lastly, customising mesh placement and fixation elements is crucial. In regions experiencing high strain, increasing the number of fixation elements and favouring running sutures over single sutures are critical adjustments. When abdominal wall loading varies significantly, a uniform fixation approach, such as "single crown", may not be appropriate. Instead, localization should consider specific local displacements and distortions, particularly in areas with the highest strain. Recognizing the importance of energy dissipation, we frequently employ continuous running sutures as robust support along the steep tissue shifts highlighted in red in the leftmost images of Fig. 1.

In summary, our reconstruction decisions are guided by the insights gained through HEDI's imaging process. Mesh placement, type, size, fixation elements, and overlap are all derived from visualised data. We attribute the reduced pain levels and lower recurrence rate to the enhanced visualisation and quantification capabilities now available to surgeons.

Although HEDI offers a first step in visualising the local displacement and strain of abdominal wall structures, it should be noted that the surgeon's judgement remains crucial. In addition, the study's findings are limited by the small sample size and short follow-up period. Future research should consider larger sample sizes, longer follow-up periods, and additional biomechanical aspects and advanced imaging techniques that complement the 14 research questions already formulated²⁰. Additionally, HEDI results are influenced by errors in the image acquisition process. If the image data at rest and during Valsalva are not properly aligned (see "Inapplicable CT scans", Fig. 5) or contain artificial shifts (Fig. 1a,b), this can lead to (locally) incorrect results, which must be interpreted with caution. Moreover, the study was restricted to patients with large hernias treated by only three surgeons, and further investigation is needed to determine the optimal value for the instability threshold. Given that the exact displacement of the abdominal wall at which the mesh becomes unstable is still uncertain, we chose a relatively low threshold in this study to ensure that the mesh covers all unstable areas.

Our choice of a fixed 15 mm displacement threshold was initially based on literature data¹⁹, which demonstrated its efficacy in distinguishing between healthy and herniated or IPOM-repaired abdominal walls. Moreover, empirical evidence indicates that the mesh configuration becomes irreversibly altered when displacement exceeds approximately 15 mm. Additionally, we opted for an absolute value due to its simplicity and ease of comprehension. However, we acknowledge the potential for variability in this threshold among patients due to differences in abdominal wall characteristics, including tissue texture and elasticity. Consequently, we strongly encourage further investigations in this area. To account for such variability, HEDI offers flexibility by allowing users to set their own threshold based on their understanding of the individual patient's anatomy when starting the program.

Notably, while our primary focus is on large hernias, our smaller patient subgroup with available follow-up data outperforms reported literature statistics, including chronic pain and high recurrence rates across all hernia types, regardless of their size. Therefore, we are confident that our approach will potentially yield positive results when applied to a larger cohort. However, to further solidify our findings and establish a proper control group, we plan to employ propensity score matching (PSM) with the HERNIAMED[®] registry once we gather a larger cohort.

HEDI's application demonstrated feasibility and calculation reproducibility when applied to the CT data of our 141 patients, except for 27 special cases detailed in the "Inapplicable CT Scans" section of the Methods. During the development of HEDI, we compared different registration algorithms, with a specific focus on those capable of accommodating significant deformations and proven success in medical applications. Two methods were evaluated: one utilising B-splines²⁴ and the other employing symmetric diffeomorphic registration²³. Both approaches yielded similar and comparable results in our dataset. The ultimate decision to use symmetric diffeomorphic registration from the DIPY package was based on both performance and licensing considerations.

However, assessing intra-patient variability remains challenging due to the limited frequency of patient scans, necessitated by the need to minimise radiation exposure. The robustness of unstable abdominal wall detection under repetition requires further investigation, ideally utilising non-invasive techniques such as MRI or laser scanning.

In conclusion, HEDI visualises the effects of load on the abdominal wall, and the resulting displacement and distortion, enabling determination of the required mesh support for a successful repair and providing a patient-specific solution to individual biomechanical requirements for durability. HEDI is practical for routine clinical use, enabling surgeons to assess the hernia size, hernia volume, and area of unstable abdominal wall within minutes using only abdominal CT scans as input. The integration of HEDI into the surgical workflow led to excellent clinical outcomes in three German hospitals, including low recurrence rates and reduced pain levels after three years.

Materials and Methods

Automatic segmentation

CT scans from 35 patients (10 women and 25 men, including 22 from the follow-up group) during shallow expiration and forced Valsalva maneuver were manually segmented twice by a clinical expert using FIJI²¹, resulting in 140 annotated CT scans (Fig. 1c,d). For evaluation, Biomedisa's deep neural network was trained on image and label data from 21 patients using its standard configuration (version 24.5.23)²². The network was validated on 7 patients during training and tested on 7 patients after training. Data augmentation techniques, including horizontal flipping and random rotations between ± 5 degrees, improved the Dice score for hernia volume segmentation by 15%. The neural network achieved average Dice scores of 0.93 ± 0.01 for abdominal cavity volume, 0.79 ± 0.04 for lateral muscle structure, 0.78 ± 0.04 for abdominal muscles, and 0.55 ± 0.22 for hernia volume, with mean absolute volume errors of $365 \pm 283 \text{ mm}^3$, $71 \pm 56 \text{ mm}^3$, $27 \pm 20 \text{ mm}^3$, and $117 \pm 106 \text{ mm}^3$, respectively. Hernia volume segmentation performed better on the CT scans during the Valsalva maneuver (Dice score of 0.64) compared to the CT scans at rest (Dice score of 0.49). For optimal performance, the network ultimately used in production was trained on 28 patients, including the 7 validation patients, and validated on the 7 test patients during training. This approach achieved an average Dice score improvement of 1.8% across all segments and 5.6% for hernia volume compared to the evaluation network, demonstrating the significant benefit of using more training data. The lower accuracy in hernia volume segmentation results from the substantial variability in hernia characteristics, including size, location, and internal structure, as well as the challenge of accurately delineating it from the surrounding abdominal region in training and test data. We expect that expanding the training dataset will improve the segmentation performance in the future. As a precaution, HEDI users should visually assess hernia volume segmentation before using the measured statistics for post-processing or decision-making.

Symmetric diffeomorphic registration

The symmetric diffeomorphic registration was performed using the DIPY 1.7.0 package in Python²³, following a previously described method²⁴. Image data was resampled to a voxel size of $1 \times 1 \times 1 \text{ mm}^3$ and downsampled by a factor of 3 to speed up calculations. This factor balanced accuracy and computation time but can be adjusted individually when using HEDI. The two CT scans, taken at rest and during Valsalva, were converted into abdominal masks with the patient table removed using a threshold, resulting in a body outline. A three-dimensional displacement field was then calculated, transforming the rest mask into the Valsalva mask using symmetric diffeomorphic registration¹⁸. The resulting vectors indicate the movement from a source voxel at rest to its corresponding location during the Valsalva maneuver. Both masks were converted into surface meshes and color-coded based on the magnitude of the displacement vectors connecting each pair of points.

Evaluation of Registration

The displacement calculated with HEDI was evaluated using data from three patients who underwent clinical examination at Heidelberg University Hospital, representing small, medium, and large displacements. For each patient, electrodes were placed on a regular grid with 5 cm spacing (Fig. 6), for a total of 30, 30 and 35 electrodes, respectively. These electrodes were manually identified in the image data and used as landmarks. The distances between instances at rest and Valsalva were measured and compared to the corresponding displacement values from HEDI. The average absolute errors were $1.6 \pm 1.6 \text{ mm}$, and the normalized errors with respect to the maximum displacement of the electrodes averaged $4.6 \pm 4.3\%$. Given an average pixel size of $0.81 \times 0.81 \text{ mm}^2$ and a slice thickness of 1 or 2 mm, these errors fall within the expected range of human error for landmark placement.

Inapplicable CT scans

Proper execution and reconstruction of CT scans are critical for accurate symmetric diffeomorphic registration. Maintaining the same patient table position for both acquisitions is essential. In obese patients with large hernias, the displacement of the abdominal wall may reach the edge of the field of view, which should be considered when planning the scan. Both CT scans should start and end on the same abdominal section for each patient, with identical slice number, thickness, increment, and field of view. Missing slices or differences in scaling (Fig. 5d) or shifts (Fig. 5c) between corresponding slices result in inaccurate displacement calculations. Truncation of CT scans (Fig. 5a) can also cause errors. To prevent scanning errors, any shift or scaling applied to one scan must also be applied to the other. Additionally, objects or body parts, such as arms (Fig. 5b), in the field of view can alter the surface and skew the calculated displacements.

Data availability

Patients participating in this study did not provide written consent for their data to be shared publicly. Therefore, the tomographic data of this study is not available to the public. Further data will be made available from the corresponding author upon reasonable request.

Code availability

The source code is available as part of the HEDI and Biomedisa open source projects. They have been developed and tested for Windows 10 and Ubuntu 22.04 LTS. The source code can be

downloaded from <https://github.com/biomedisa/hernia-repair/> and installed according to the installation instructions.

Acknowledgements

We acknowledge the support by the Heidelberg Foundation of Surgery (grant numbers 2018/215, 2019/288, 2020/376, and 2021/444), and the Informatics for Life project funded by the Klaus Tschira Foundation. P.D.L. has received funding from the Australian Research Council via the ARC Training Centre for Multiscale 3D Imaging, Modelling, and Manufacturing (M3D Innovation, project IC 180100008).

Author contributions

P.D.L., J.J.R., R.N., V.H., & F.K. conceived and designed the study. P.D.L. & J.J.R. developed HEDI and carried out the evaluation. S.V. developed registration and strain tensor approach. R.R. segmented the training data and analysed the data. J.G. & M.O.W. performed original CT scans. F.K., T.L., & R.N. evaluated HEDI results, carried out hernia repair and follow-up evaluation. P.D.L. & F.K. supervised the project. P.D.L. & J.J.R. wrote the first draft of the manuscript. All authors contributed to the writing and discussion.

Competing financial interests

The authors declare no competing financial interests.

Materials & Correspondence

Correspondence should be addressed to P.D.L.

Ethical Committee

The studies were reviewed and approved by the Ethics Committee of the Heidelberg University vote S-522/2020. The patients/participants provided their written informed consent to participate in this experimental study using non-certified procedures and software. The results were applied clinically by fully qualified, board certified surgeons using routine clinical procedures adapted to dimensionless measures of the stability towards dynamic intermittent strain.

References

1. Brown, C. N. & Finch, J. G. Which mesh for hernia repair? *Ann R Coll Surg Engl* **92**, 272–278 (2010).
2. Hoffmann, H. *et al.* Analysis of 4,015 recurrent incisional hernia repairs from the Herniated registry: risk factors and outcomes. *Hernia* **25**, 61–75 (2021).
3. Köckerling, F. *et al.* How Long Do We Need to Follow-Up Our Hernia Patients to Find

- the Real Recurrence Rate? *Front. Surg.* **2**, (2015).
4. Klosterhalfen, B., Junge, K. & Klinge, U. The lightweight and large porous mesh concept for hernia repair. *Expert Review of Medical Devices* **2**, 103–117 (2005).
 5. Luijendijk, R. W. *et al.* A Comparison of Suture Repair with Mesh Repair for Incisional Hernia. *N Engl J Med* **343**, 392–398 (2000).
 6. Wang See, C., Kim, T. & Zhu, D. Hernia Mesh and Hernia Repair: A Review. *Engineered Regeneration* **1**, 19–33 (2020).
 7. Sabbagh, C. *et al.* Peritoneal volume is predictive of tension-free fascia closure of large incisional hernias with loss of domain: a prospective study. *Hernia* **15**, 559–565 (2011).
 8. Tanaka, E. Y. *et al.* A computerized tomography scan method for calculating the hernia sac and abdominal cavity volume in complex large incisional hernia with loss of domain. *Hernia* **14**, 63–69 (2010).
 9. Xu, Z. *et al.* Quantitative CT Imaging of Ventral Hernias: Preliminary Validation of an Anatomical Labeling Protocol. *PLoS ONE* **10**, e0141671 (2015).
 10. Kallinowski, F., Nessel, R., Görich, J., Grimm, A. & Löffler, T. CT Abdomen with Valsalva's maneuver facilitates grip-based incisional hernia repair. *J Abdom Wall Reconstr* **2**, 1006 (2020).
 11. Kallinowski, F. *et al.* The Grip Concept of Incisional Hernia Repair—Dynamic Bench Test, CT Abdomen With Valsalva and 1-Year Clinical Results. *Front. Surg.* **8**, 602181 (2021).
 12. Kallinowski, F. *et al.* Biomechanical Influences on Mesh-Related Complications in Incisional Hernia Repair. *Front. Surg.* **8**, 763957 (2021).
 13. LeBlanc, K. Proper mesh overlap is a key determinant in hernia recurrence following laparoscopic ventral and incisional hernia repair. *Hernia* **20**, 85–99 (2016).
 14. König, J. A. *Shakedown of elastic-plastic structures*. (Elsevier, 1987).
 15. Paul, S. K. A critical review of experimental aspects in ratcheting fatigue: microstructure

- to specimen to component. *Journal of Materials Research and Technology* **8**, 4894–4914 (2019).
16. Bellio, G., Cipolat Mis, T., Del Giudice, R. & Munegato, G. Preoperative Abdominal Computed Tomography at Rest and During Valsalva's Maneuver to Evaluate Incisional Hernias. *Surg Innov* **26**, 519–527 (2019).
 17. Lösel, P. D. *et al.* Introducing Biomedisa as an open-source online platform for biomedical image segmentation. *Nat Commun* **11**, 5577 (2020).
 18. Avants, B., Epstein, C., Grossman, M. & Gee, J. Symmetric diffeomorphic image registration with cross-correlation: Evaluating automated labeling of elderly and neurodegenerative brain. *Medical Image Analysis* **12**, 26–41 (2008).
 19. Köckerling, F. *et al.* The reality of general surgery training and increased complexity of abdominal wall hernia surgery. *Hernia* **23**, 1081–1091 (2019).
 20. Scrimgeour, D. S. G. *et al.* A modified Delphi process to establish research priorities in hernia surgery. *Hernia* **26**, 751–759 (2022).
 21. Schindelin, J. *et al.* Fiji: an open-source platform for biological-image analysis. *Nat Methods* **9**, 676–682 (2012).
 22. Lösel, P. D. *et al.* Natural variability in bee brain size and symmetry revealed by micro-CT imaging and deep learning. *PLoS Comput Biol* **19**, e1011529 (2023).
 23. Garyfallidis, E. *et al.* Dipy, a library for the analysis of diffusion MRI data. *Front. Neuroinform.* **8**, (2014).
 24. Voß, S. *et al.* Automated incisional hernia characterization by non-rigid registration of CT images – a pilot study. *Current Directions in Biomedical Engineering* **6**, 91–94 (2020).

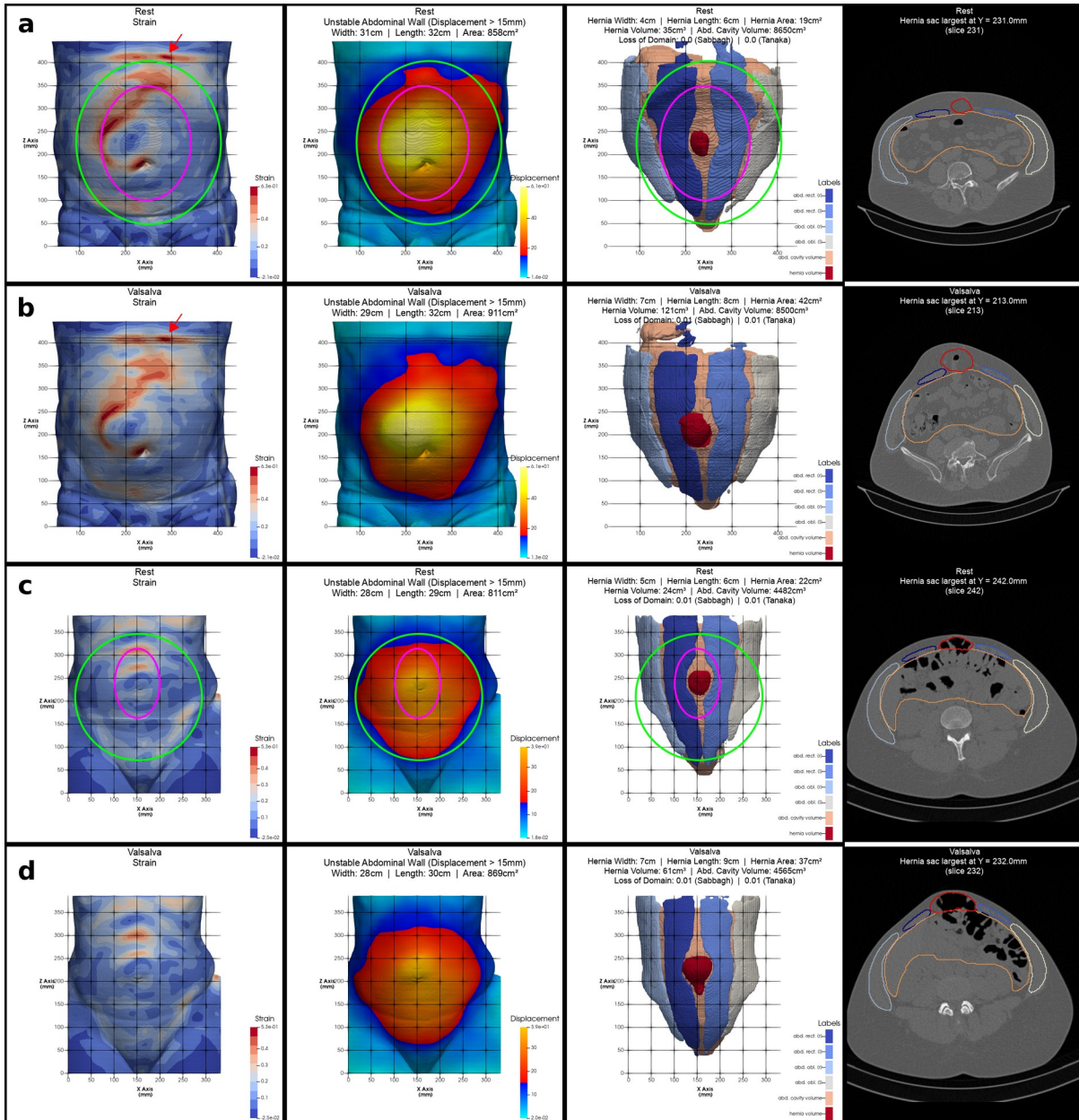

Fig. 1 HEDI results for two patients. **a, b** HEDI result of a male patient with an intraoperatively measured defect area of 220 cm², a mesh size of 1060 cm² used, and an unstable abdominal wall of 858 cm² detected with HEDI. **c, d** HEDI result of a female patient with an intraoperatively measured defect area of 35 cm², a mesh size of 401 cm² used, and an unstable abdominal wall of 811 cm² detected with HEDI. Each result includes images of the patient at rest (**a, c**) and during the Valsalva maneuver (**b, d**), displaying strain, displacement with the unstable abdominal wall, automatic segmentation, and CT cross-sections (from left to right). The segmentation includes the volume of the abdominal cavity (beige), the muscle structures of the rectus (middle) and three-layered lateral muscles (shades of blue), and the hernia volume (red). Magenta ellipses illustrate a mesh covering only the defect area with a fixed overlap, while green ellipses illustrate a mesh covering the entire unstable area and strain hotspots. The strain hotspots in the first patient (**a, b**) at the top (indicated by red arrows) are caused by artificial shifts in the image data. The first patient (**a, b**) was not among the 35 manually annotated patients used for training and validating the automatic segmentation. In contrast, data from the second patient (**c, d**) were included in the training set.

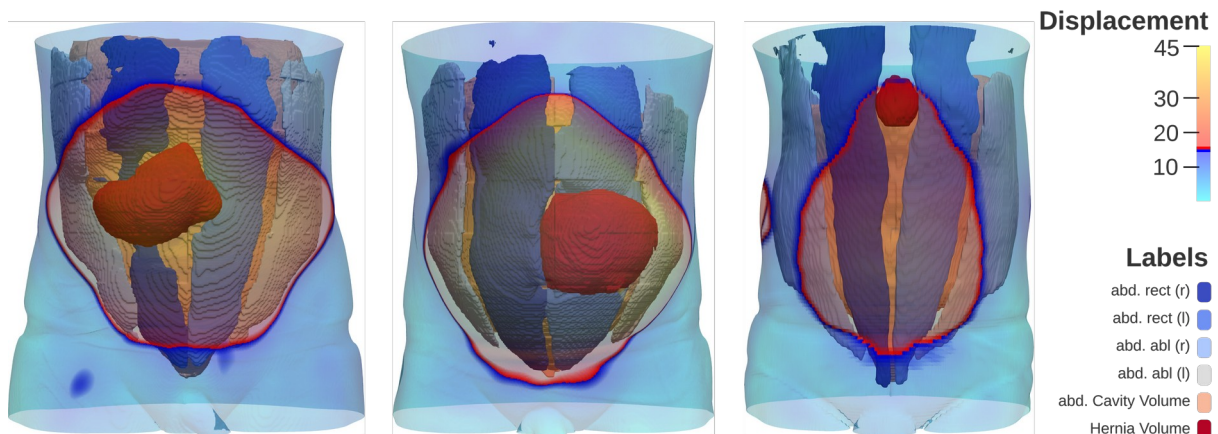

Fig. 2 Overlay of the unstable abdominal wall on the segmentation results. Asymmetrical hernia openings within the unstable area of the abdominal wall highlight the need for individual consideration and customised repair design, as fixed overlaps are insufficient.

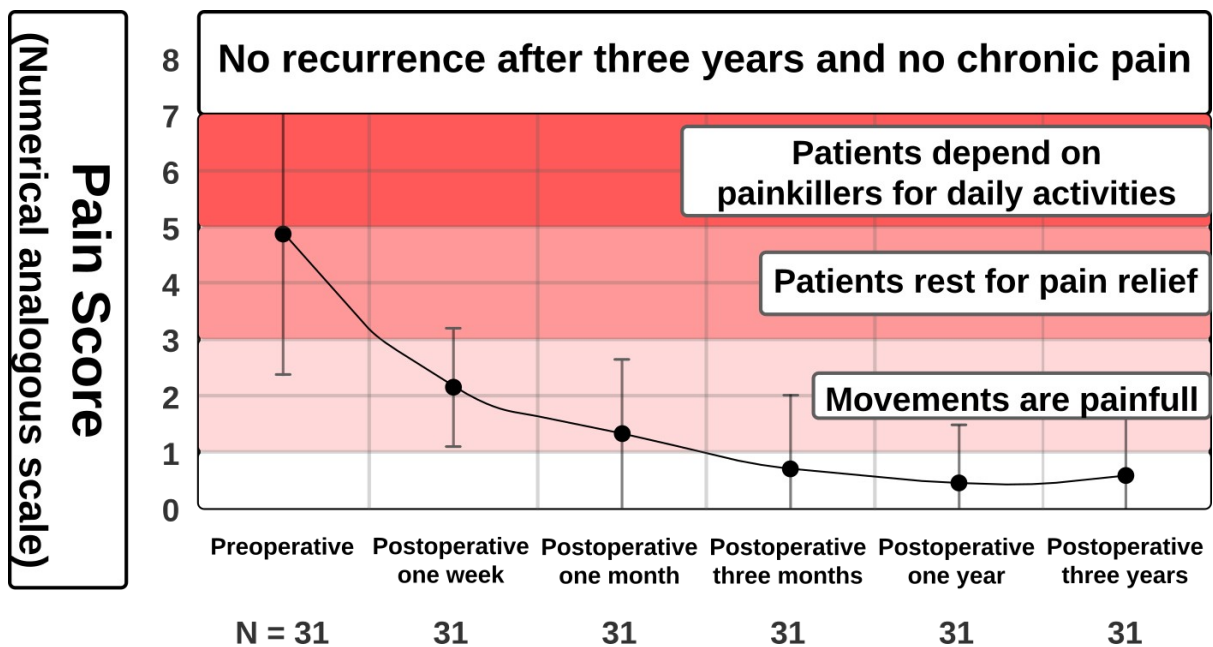

Fig. 3 Pain score of patients with incisional hernia repair. Follow-up data from 31 patients is presented, with pain scores recorded on a numeric analogue scale of 0 to 10 before surgery and at increasing intervals up to three years after surgery. Mean pain scores are shown with error bars indicating standard deviation. In our first-time clinical application, all 31 patients remained pain-free, and showed no evidence of hernia recurrence after three years of follow-up.

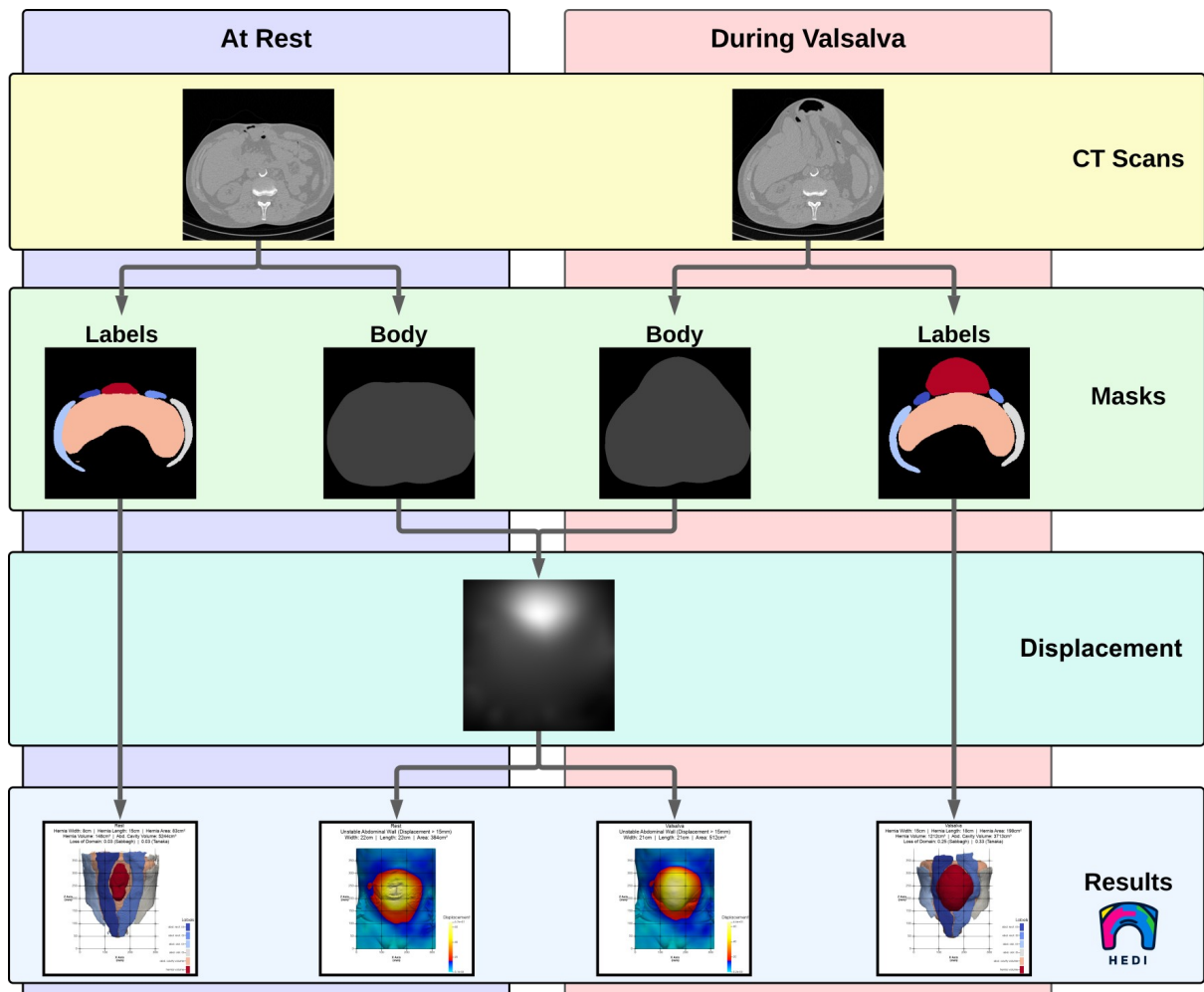

Fig. 4 Flow chart of the HEDI workflow. From top to bottom: CT Scans at rest and during the Valsalva maneuver, generated masks of the labels and body outline, magnitude of the displacement field, and HEDI results with segmentation and displacement values mapped on the body surfaces.

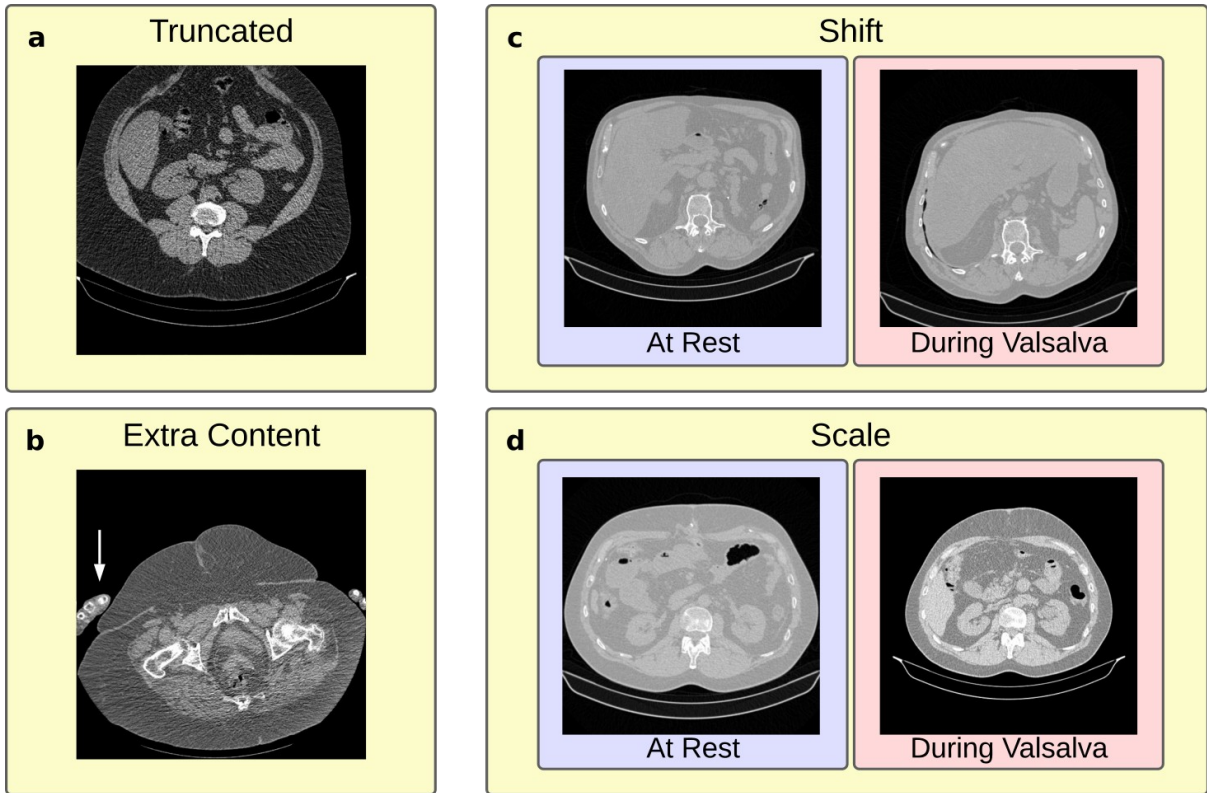

Fig. 5 Examples of inapplicable CT scans. **a** Truncation of the content. **b** Objects such as arms included in the CT scan (white arrow). **c** Shift between CT scans at rest and during the Valsalva maneuver. **d** Different scaling between CT scans at rest and during the Valsalva maneuver.

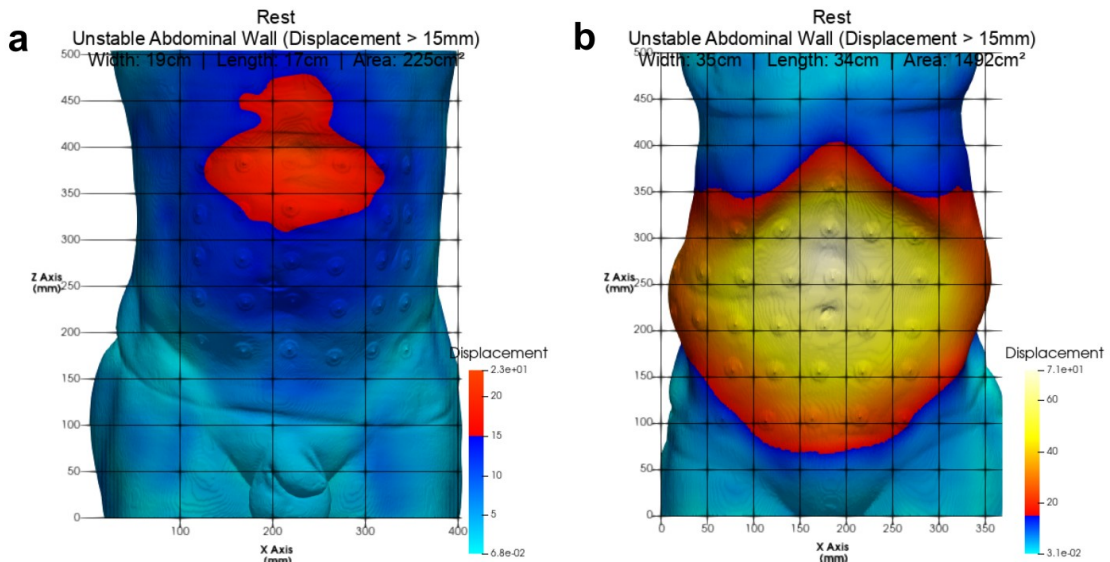

Fig. 6 HEDI results illustrating electrode use for evaluating the registration process. **a** Patient at rest with a small maximum displacement of 23 mm and an unstable abdominal wall area of 225 cm². **b** Patient at rest with a large maximum displacement of 71 mm and an unstable abdominal wall area of 1492 cm². Both Patients had 30 electrodes placed on the abdominal surface in a 5 cm spaced grid. Comparing manual measurements of electrode displacement with HEDI results showed an average absolute error of 1.6 mm and averaged normalized error with respect to the maximum displacement of the electrodes of 4.6%.