

POCOVID-Net: AUTOMATIC DETECTION OF COVID-19 FROM A NEW LUNG ULTRASOUND IMAGING DATASET (POCUS)

Jannis Born^{*,1}, Gabriel Brändle², Manuel Cossio³, Marion Disdier, Julie Goulet⁵, Jérémie Roulin, and Nina Wiedemann⁶

¹Department of Biosystems Science and Engineering, ETH Zurich

²Pediatric Emergencies Department, Hirslanden Clinique des Grangettes, Geneva

³Biomedical Research Institute August Pi i Sunyer, Barcelona

⁵Physik Department and Bernstein Center for Computational Neuroscience, Technische Universität München

⁶Department of Computer Science, ETH Zurich

Abstract

With the rapid development of COVID-19 into a global pandemic, there is an ever more urgent need for cheap, fast and reliable tools that can assist physicians in diagnosing COVID-19. Medical imaging such as CT can take a key role in complementing conventional diagnostic tools from molecular biology, and, using deep learning techniques, several automatic systems were demonstrated promising performances using CT or X-ray data. Here, we advocate a more prominent role of point-of-care ultrasound imaging to guide COVID-19 detection. Ultrasound is non-invasive and ubiquitous in medical facilities around the globe.

Our contribution is threefold. **First, we gather a lung ultrasound (POCUS) dataset** consisting of (currently) 1103 images (654 COVID-19, 277 bacterial pneumonia and 172 healthy controls), sampled from 64 videos. While this dataset was assembled from various online sources and is by no means exhaustive, it was processed specifically to feed deep learning models and is intended to serve as a starting point for an open-access initiative.

Second, we train a deep convolutional neural network (POCOVID-Net) on this 3-class dataset and achieve an accuracy of 89% and, by a majority vote, a video accuracy of 92%. For detecting COVID-19 in particular, the model performs with a sensitivity of 0.96, a specificity of 0.79 and F1-score of 0.92 in a 5-fold cross validation.

Third, we provide an open-access web service (POCOVIDScreen) that is available at: <https://pocovidscreen.org>. The website deploys the predictive model, allowing to perform predictions on ultrasound lung images. In addition, it grants medical staff the option to (bulk) upload their own screenings in order to contribute to the growing public database of pathological lung ultrasound images.

Dataset and code are available from: https://github.com/jannishorn/covid19_pocus_ultrasound

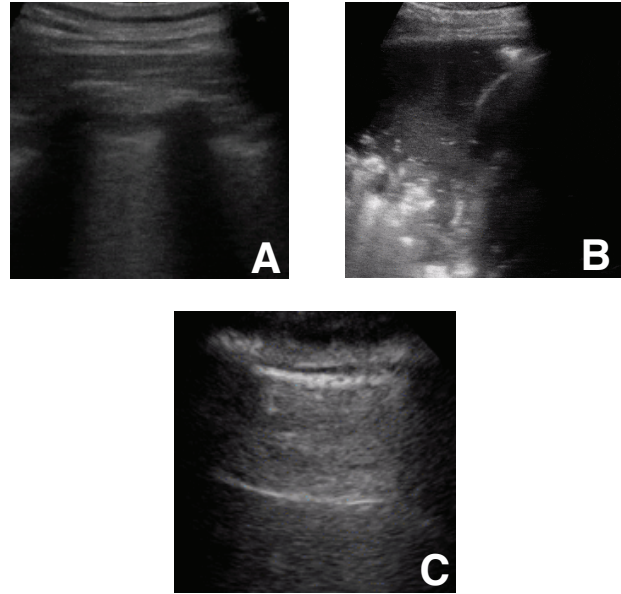

Figure 1: **Example lung ultrasound images of the database.** **A:** A typical COVID-19 infected lung, showing small subpleural consolidation and pleural irregularities. **B:** A pneumonia infected lung, with dynamic air bronchograms surrounded by alveolar consolidation. **C:** Healthy lung. The lung is normally aerated with horizontal A-lines. All images were scraped from publicly available sources.

Author contributions

J.B.: Developed & deployed model, analyzed results, wrote manuscript.

G.B.: Developed idea, approved data, reviewed manuscript.

M.C.: Developed idea (medical application), analyzed results, wrote manuscript.

M.D.: Data collection & processing and contribution in the writing.

J.G.: Contributed to the background orientation, data collection, the interpretation of the statistical analysis of the model and the writing.

J.R.: Developed the web application and the architecture of the project.

N.W.: Analyzed results, deployed model, pre-processed data, wrote manuscript.

*jborn@ethz.ch

1 Introduction

To date, SARS-CoV-2 has infected several millions and killed hundreds of thousands around the globe. Due to its long incubation time, fast, accurate and reliable techniques for early disease diagnosis are key in successfully fighting the spread [1]. The standard genetic test, reverse transcription polymerase chain reaction (RT-PCR), is characterized by high reliability (at least in most countries) but a relatively long processing time (more than an hour). Alternatively, fast serology tests are in early stages of development, and are based on antibodies that the immune system only produces in an advanced stage of the disease. It is of great concern, however, that several publications have reported the problem of false negatives thrown by molecular genetics and immunological tests [2, 3, 4, 5]. Overall, global containment efforts suffer from bottlenecks in diagnosis due to partially unreliable tests and lacking availability of the necessary testing equipment; a situation exacerbated by often asymptomatic, yet infected patients that are not properly managed due to the lack of precision around the global process [2].

Biomedical imaging. In this context, biomedical imaging techniques have great potential to complement the conventional diagnostic techniques of COVID-19 such as molecular biology (RT-PCR) and immune (IGM/G) assays. Specifically, imaging can be a viable tool in the detection process by providing a fast assessment of patients in order to guide the selection of subsequent molecular and immunological tests. Indeed, it was reported in two studies that CT scans can detect COVID-19 at higher sensitivity rate (98, respectively 88%) compared to RT-PCR (71% and 59%) in cohorts of 51 [6] and 1014 patients [7]. Note that sensitivity of RT-PCR varies heavily across countries, ranging from 65% [5] to 96% [8]. While CT scans are the gold standard for pneumonia detection [9], X-ray scans are still the first line examination, despite their low specificity and sensitivity [10, 11], whereas ultrasound (US) has only received growing attention in the last few years [12] and achieved promising results [13]. In this contribution, we emphatically make the case for a more prominent role of the latter, based on clear evidence for the diagnostic value of lung ultrasound (US), which is provided in much detail in a comparison of CT, X-ray and US in [section 2](#).

Lung point-of-care ultrasound (POCUS). Note first that lung ultrasound is already an established method for monitoring pneumonia and related lung diseases [12, 14, 15]. It has been suggested as the preferred diagnosis technique for lung infections, especially in resource limited settings such as emergency situations or low-income countries [16] and it has started to replace X-ray as first-line examination [9, 13, 17, 18]. Although literature on the applicability of ultrasound for COVID-19 is still scarce, a growing body of evidence for disease-specific patterns in US has lead to advocacy for an amplified role of US in the research community [19, 20, 21, 22].

The strengths of POCUS are numerous and include its simplicity of execution, its ease of repeatability, its non-invasiveness, its execution without relocation and its ease of disinfection at the bedside. The devices are small and portable and can be wrapped in single-use plastics to reduce the risk of contamination and promoting sterilization procedures. Moreover, US is very cost-effective, with an estimated \$140 for an US examination compared to \$370 for chest X-ray [23] and \$675 – \$8600 for chest CT [24]. The low price of the device itself, starting from \$2000, facilitates the distribution to hospitals and primary care centers [25]. The diagnostic routine can be accelerated by connecting the device to a cloud service and uploading the recordings automatically. As a tool that is ubiquitously available even in sparsely equipped medical facilities and that can serve not only for diagnosis but also for monitoring disease evolution on a daily basis, POCUS is the ideal biomedical imaging tool in the current crisis.

The growing expectations of POCUS are perhaps best exemplified by the NIH’s recently launched large-scale initiative on "Point Of Care UltraSonography (POCUS) for risk stratification of COVID-19 patients" (accessible at: <https://clinicaltrials.gov/ct2/show/NCT04338100>). However, this initiative is launched without the availability of an automatic tool that can assist in COVID-19 detection and patient stratification. Therefore, there is an evident need for an open-source framework that pools COVID-19 ultrasound scans from worldwide sources and exploits the power of deep learning to develop a system that can complement the work of physicians in a timely manner.

Automatic detection. In the last months, a myriad of preprints attempting to use machine learning for biomedical image analysis for COVID-19 has appeared, but to the best of our knowledge they exclusively focus on X-ray or CT (for reviews see [26, 27, 28, 29]) and neither a publication nor a preprint has used ultrasound data for automatic COVID-19 detection. Here, we aim to close this gap with a first approach of training a deep learning model to detect COVID-19 on POCUS images. It is crucial to note that medical doctors must be trained thoroughly to reliably differentiate COVID-19 from pneumonia and that the relevant patterns are hard to discern for the human eye [30]. Therefore, automatic detection is highly relevant as it has been shown to reduce the time doctors invest to make a diagnosis [31].

Our contribution. In this work, we propose the first framework for automatized detection of COVID-19 on US images. Our study is in line with others demonstrating that deep learning can be a promising tool to detect COVID-19 from CT [32] or X-ray [33]. Our contributions can be summarized in the following three steps:

1. We publish the first dataset of lung POCUS recordings of COVID-19, pneumonia and healthy patients. The collected data is heterogeneous, but was pre-processed

manually to remove artifacts and checked by a medical doctor for its quality.

2. We trained a convolutional neural network (that we dub POCOVID-Net) on the available data and evaluated it in 5-fold cross validation. We report a classification accuracy of 89% and a sensitivity to detect COVID-19 of 96%. The model demonstrates the diagnostic value of the collected data and the applicability of deep learning for US images.
3. We offer a free web service that first promotes clinical data collection by giving users the possibility to upload data, and secondly provides an interface to our trained model.

2 Related work

To outline the background of the application of biomedical imaging techniques for COVID-19 diagnosis, we first compare the information content of the three main methods, and then report of previous attempts to automatize the detection.

2.1 Biomedical imaging for COVID-19

Three biomedical imaging sources are considered of interest for screening, diagnostics and management of COVID-19:

Chest X-Ray. Although chest X-rays were traditionally heavily used for diagnosing lung conditions, they are not well suited to detect COVID-19 at early stages [34], for example [11] found that 89% of 493 COVID-19 patients had normal or only mildly abnormal X-ray scans. Instead, it is a reliable tool to evidence bilateral multifocal consolidation, partially fused into massive consolidation with small pleural effusions and "white lung"[35]. However, multiple studies demonstrated the superiority of ultrasound imaging in detecting pneumonia and related lung conditions [9, 18, 36, 37].

Computed tomography (CT). CT presents a more viable technique for early COVID-19 detection and has been the most promoted screening tool so far [38, 39]. Reviews report high detection rates among symptomatic individuals [38, 40], as CT can unveil air space consolidation, traction bronchiectasis, paving appearance and bronchovascular thickening [41, 42]. Also, (multifocal) ground glass opacities (GGO) were observed especially frequently, often bilateral and with consolidations and prominent peripherally subpleural distribution [43]. GGO are zones of increased attenuation that usually appear in several interstitial and alveolar processes with conservation of the bronchial and vascular margins [44]. However, CT involves evident practical downsides such as exposing the patient to excessive radiation, high cost, the availability of sophisticated equipment (only ~30,000 machines exist globally [45]), the need for extensive sterilization [46, 8] and patient mobilisation.

Ultrasound. Ultrasound can evidence pleural and interstitial thickening, subpleural consolidation and other physiological phenomena linked to changes in lung structure when the infection is in early stages [19]. Studies report abnormalities in bilateral B-lines (hydroaeric comet-tail artifacts arising from the pleural line), as well as identifiable lesions in the bilateral lower lobes as the main characteristics to enable COVID-19 detection [47, 48]. In Figure 1 an example of B-lines visible in the US image of a COVID-19 patient is shown. In a review, [46] observed great agreement between ultrasound and CT when monitoring COVID-19 patients (especially between B-lines in ultrasound and GGOs in CT [49]) and concluded a high potential for ultrasound in evaluating early lung patients, especially to guide subsequent testing in triage situations. Others reported concordance between US and chest recordings in 7/8 monitored adolescents with COVID-19, while the last patient had a normal radiography despite irregular US [22]. For a review on the timeline of US findings in relation to CT see [50].

2.2 Automatic detection of COVID-19

While to the best of our knowledge no work has been published so far on the detection on ultrasound images, various work exists on automatic inference on CT and X-Ray scans.

Data collection initiatives. Perhaps the most significant initiative is from Cohen et. al. [51] who started building an open-access database of X-ray (now also CT images) that, to date, contains ~150 COVID-19 images: Using deep convolutional neural networks, many have claimed strong performances on the X-ray data of Cohen et al, ranging from 91% up to 98% [52, 53, 54, 55, 56, 57, 58]. Besides that, the COVID-Net open source initiative presented the COVIDx dataset of chest radiography (X-ray) data [33] that was assembled from [51] and other sources, resulting in 183 COVID-19 images across a total of 13k samples. While the authors report 92 % accuracy [33], others reported higher numbers with more refined models [59, 60]. Regarding CT imaging, [61] published a database of 275 COVID-19 CT scans and reported an accuracy of 85%. In light of these seemingly convincing performances, it needs to be emphasized that these databases still contain rather limited number of samples with suboptimal quality. [62] review 13 models proposed for the detection of COVID-19 on CT scans, and conclude that most are at high risk of bias due to qualitative and quantitative pitfalls in their data. Since at the same time the amount of proprietary samples is rising quickly, we encourage all responsible hospitals and decision makers to contribute their data to open-access initiatives.

Reports on proprietary data. Further preprints gathered their CT data independently and reported accuracy between 80% and 90% on 400-2700 slices [63, 64, 65] or even accuracy up to 95% on ~2000 or more slices [66, 67, 68]. Apart from simple classification models, also segmentation technique were employed to identify infected

Data source	Data selected	Website description
Grepmed	10 COVID-19, 9 pneumonia and 2 healthy videos	GrepMed is a community-sourced, searchable medical image repository for referencing clinically relevant medical images
Butterfly	19 COVID-19 and 2 healthy videos	Butterfly is a healthtech company that launched a portable US a device needing only a single probe usable on the whole body that connects to a smartphone (can reproduce the work of various probes such as linear and convex)
ThePocusAtlas	8 COVID-19, 3 pneumonia and 3 healthy videos	The PocusAtlas is a Collaborative Ultrasound Education Platform

Table 1: **Data sources.** Overview of the most important data sources.

areas and infer disease progression state to accelerate inspection time of doctors [31, 69]. Similarly, [32] collected a dataset of 4,356 chest CT scans from 3,322 patients and trained a deep convolutional neural network (COVNet) that could differentiate COVID-19 from community-acquired pneumonia and regular scans with a ROC-AUC of 0.96 (sensitivity 90%, specificity 96%). However, to date, the data underlying all these efforts remain unavailable to the public.

3 A lung US dataset for COVID-19 detection

We assembled and pre-processed a dataset of a total of 64 lung POCUS video recordings, divided into 39 videos of COVID-19, 14 videos of (typical bacterial) pneumonia and 11 videos of healthy patients. Note that despite the novelty of the disease, COVID-19 images account for 60% of our dataset. So far, we have restricted ourselves to convex ultrasound probes. Linear and convex probes are the most standard ones in medical services, and we are focusing on the latter because more data was available. The linear probe is a higher frequency probe and gives better resolution images, but with less tissue penetration and therefore more superficial images. The convex probe is more suitable for deep organs (abdomen, fetal ultrasound, etc.) or in obese patients. Usually, linear probes are preferred for lung ultrasound, but in practice, most medical facilities are equipped with a curved probe than can be used for everything, which explains why more convex probe images and videos were found online. However, available linear probes were collected as well, such that the model can be trained on both types of images once data availability is increased.

Table 1 gives an overview of our sources, comprising community platforms, open medical repositories, health-tech companies and other scientific literature. Main sources of data were [grepmed.com](https://www.grepmed.com), thepocusatlas.com, butterfly-network.com, radiopaedia.org, while individual samples were retrieved from everydayultrasound.com, and nephropocus.com amongst others. We provide more details on the dataset in an extensive list in Appendix A: First, the exact source url is given for each single video / image file. Second, technical details are listed, comprising image resolution, the frame rate and the number of frames for each video after processing. Importantly, all samples of our database were observed by a medical doctor and

notes on the visible patterns in each video (e.g. B-Lines or consolidations) were added. They confirm that in all collected videos of COVID-19 and pneumonia disease-specific patterns are visible. However, in order to train a machine learning model, a larger dataset of images instead of videos was required.

Data processing. Since the 64 videos were taken from various sources, the format and illumination differ significantly. In order to generate a diverse and still sufficiently large data set, images were selected from the videos with a frame rate of 3Hz and a maximum of 30 frames per video. This resulted in an average of 17 ± 6 frames per video and a total of 1103 images (654 COVID-19, 277 bacterial pneumonia, 172 healthy). To homogenize the dataset, we cropped the images with a quadratic window excluding measure bars and texts visible on the sides or top of the videos. Five videos were manually processed with Adobe After Effect in order to remove measure scales and other artifacts that were overlaying the US recording. Examples of the cropped images are shown in Figure 1. We are however aware that the heterogeneity of the data is still problematic, and we are constantly searching for more data to prevent the model from over fitting on the specific properties of the available recordings.

4 Classification with POCOVID-Net

4.1 Methods

We propose a convolutional neural network that we name POCOVID-Net to tackle the present computer vision task. First, we use the convolutional part of VGG-16 [70], an established deep convolutional neural network that has been demonstrated to be successful on various image types. It is followed by one hidden layer of 64 neurons with ReLU activation, dropout of 0.5 [71] and batch normalization [72]; and further by the output layer with softmax activation. The model was pre-trained on Imagenet to extract image features such as shapes and textures. All images are resized to 224×224 and fed through the convolutional layers of the model. During training, only the weights of the last three layers were fine-tuned, while the other ones were frozen to the values from pre-training. This results in a total of 2,392,963 trainable and 12,355,008 non-trainable parameters. The model is trained with a the cross entropy

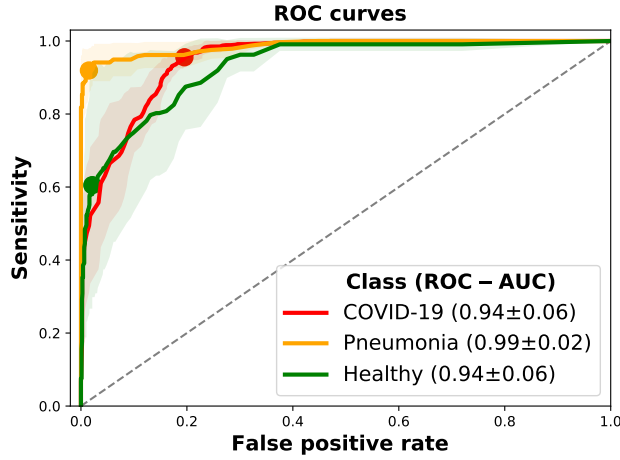

Figure 2: **Class-wise performances of POCOVID-Net.** Multi-class ROC curves of COVID-19 detection models from ultrasound images are depicted as averages across a 5-fold cross-validation. The shaded area shows the standard deviation of scores across folds. Pneumonia is detected reliably, while the ROC-AUC for COVID-19 is 0.94 and the scores for the healthy class vary significantly. The point of highest accuracy is visualized as a coloured circle for each class.

loss function on the softmax outputs, and optimized with Adam [73] with an initial learning rate of $1e-4$.

Furthermore, we use data augmentation techniques to diversify the dataset. In explanation, the Keras ImageDataGenerator is used, which applies a series of random transformations on each image when generating a batch (in-place augmentation). Here, we allow transformations of the following types: Rotations of up to 10 degrees, horizontal and vertical flips, and shifts of up to 10% of the image height or width respectively. As such transformations can naturally occur with diverse ultrasound devices and recording parameters, augmentation adds valuable and realistic diversity that helps to prevent overfitting.

4.2 Results

All reported results were obtained with 5-fold cross validation. It was ensured that the frames of a single video are present within a single fold only, such that train and test data are completely disjoint recordings.²

As mentioned above, the model was trained to classify frames as COVID-19, pneumonia or healthy. When splitting the data, it was assured that the number of samples per class is similar in all folds. The performance of the proposed model on the frame-wise classification task is visualized in Figure 2, depicting the ROC curve for each class.

Clearly, the model learns to classify the images, with all ROC-AUC scores above or equal to 0.94. Pneumonia seems to appear very distinctive, whereas the performance

²As a consequence though, the sizes of each fold vary, for example with 110 COVID-19 images in the smallest and 183 in the largest split.

on COVID-19 and regular images is lower, and varies across folds. Nevertheless, the ROC-AUC score of COVID-19 detection is 0.94. Figure 2 also depicts where the accuracy is maximal for each class. It can be observed that the rate of false positives at the maximal-accuracy point is larger for COVID-19 than for pneumonia and healthy patients. In a clinical setting where false positives are less problematic than false negatives, this property is desired.

Furthermore, Figure 3 provides more details on the predictions in the form of three confusion matrices: one with absolute values and two normalized along each axis.

Most importantly, 628 out of 654 COVID-19 images were classified correctly, leading to a sensitivity or recall of 96%. From the confusion matrices it becomes clear that pneumonia can be distinguished best with a sensitivity of 93% and precision of 95%. Note that only three frames of pneumonia were classified as healthy patients, showing - at the very least - the model’s ability to recognize strong irregularities in lung images. Nevertheless, it is clear that further work is necessary to improve the false negative rate of COVID-19, as 75 images are classified as healthy lungs. We believe that a main reason for that is the low number of lung POCUS recordings of healthy subjects compared to the number of COVID-19 images. Thus, model performance might be improved significantly with more data being collected, for example in the form of collaborations with ultrasound companies or hospitals.

To demonstrate the effectiveness of the proposed model, we compare the results to the performance of a model called COVID-Net that has recently been proposed for the classification of X-Ray images [33]. Training COVID-Net on our data, it achieves an accuracy of 81% (averaged across all folds), whereas our model has 89% accuracy. Factoring in the balanced accuracy score over the three classes (82% vs 63%), POCOVID-Net clearly outperforms COVID-Net. Apart from the COVID-Net model, we also tested an architecture following [32] on our data. The authors employ Res-Net [74] instead of VGG-16. In our experiments we observed that using Res-Net or NasNet [75] (a more recent pretrained model) resulted in significantly worse results.

Furthermore, Table 2 breaks down the comparison between COVID-Net and our model in more detail. An explanation for the low balanced accuracy of COVID-Net is given by the apparent inability of the model to deal with unbalanced data, leading to rarely any healthy-classifications. We were not able to obtain any better results when training the model on our data with the implementation provided by the authors. Although the model is able to differentiate between COVID and pneumonia to some extent (specificity of 0.98 for pneumonia), our model is superior in all scores except for sensitivity of COVID-19, resulting in a much higher false positive rate though. In the future, it might be beneficial though to combine several different models with ensemble methods.

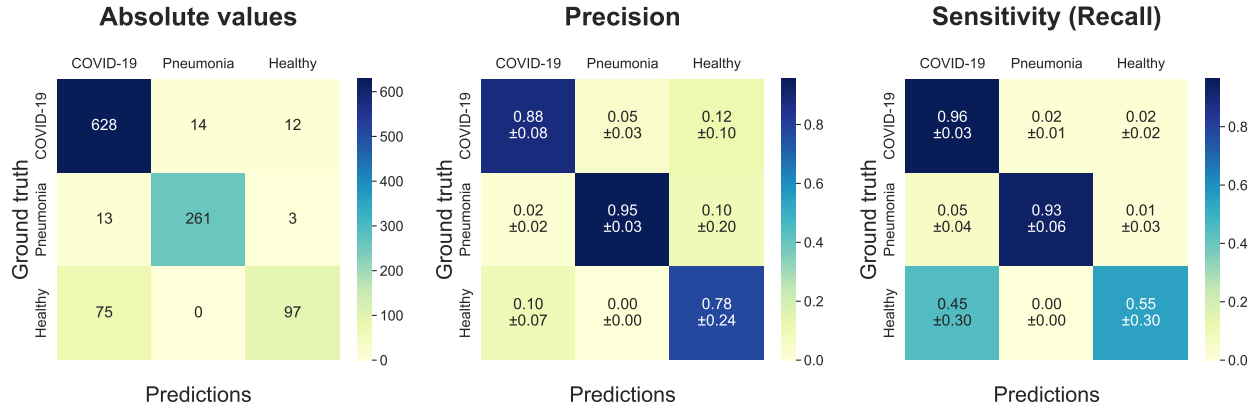

Figure 3: **Confusion matrices of POCOVID-Net on lung ultrasound images.** *Left:* Absolute number of predictions. *Middle:* Relative values normalized by the number of predictions, such that precision scores can be read off the diagonal. *Right:* Normalized by the number of ground truth members of each class, where the diagonal depicts sensitivity. Most importantly, the sensitivity of recognizing COVID-19 is 96%.

	Class	Sensitivity	Specificity	Precision	F1-score	Frames	Videos/Images
POCOVID-Net Acc.: 0.89 Bal. Acc.: 0.82	COVID-19	0.96	0.79	0.88	0.92	654	39
	Pneumonia	0.93	0.98	0.95	0.94	277	14
	Healthy	0.55	0.98	0.78	0.62	172	11
COVID-Net Acc.: 0.81 Bal. Acc.: 0.63	COVID-19	0.98	0.57	0.77	0.86	654	39
	Pneumonia	0.89	0.98	0.95	0.92	277	14
	Healthy	0.01	1.00	0.20	0.01	172	11

Table 2: **Performance comparison.** Comparison of both classification models on 5-fold cross validation for each class. Acc. abbreviates accuracy and Bal. Acc. abbreviates balanced accuracy. The proposed model outperforms COVID-Net with respect to F1-scores. In particular, COVID-Net fails to handle unbalanced classes (sensitivity for healthy patients is zero), leading to a lower specificity for COVID-19.

Finally, in an eventual clinical deployment of POCOVID-Net it would actually be desired to classify a video instead of single frames. We therefore summarized the frame-wise scores to determine the video class, employing two different methods: First, a majority vote of the predicted classes was taken, and secondly we average the class probabilities as predicted by the network, and then select the class with the highest average probability. Both methods achieved the same accuracy of 92% videos that were correctly classified, and a balanced video accuracy of 84%.

In summary, POCOVID-Net is able to learn frame-wise classification into COVID-19, pneumonia and healthy, where sensitivity for COVID-19 is already very high at 96%. It was demonstrated that the proposed architecture outperforms COVID-Net, and aggregating the frame-wise predictions into video classification yields a general classification performance of 92% accuracy. Last, it was argued that further work is required to reduce the number of false positive predictions of healthy lungs as COVID-19.

5 Web service (POCOVIDScreen)

The dataset and proposed model constitute a very preliminary first step toward the detection of COVID-19 from ultrasound data. Envisioning an interface that simplifies data sharing processes for medical practitioners thus attempting to foster collaborations with data scientists in order to serve the global need for rapid development of tools to alleviate the COVID-19 crisis, we have decided to build a web platform accessible at: <https://pocovidscreen.org>.

The platform (see preview in Figure 4) is open-access and was designed for two purposes: First, users can contribute to the open-access dataset by uploading their US recordings (i.e. images or videos from COVID-19, pneumonia or healthy controls). The collected lung ultrasound data will be continuously reviewed and approved by medical doctors, carefully processed and then integrated into our database on GitHub. This strategy is chosen in order to simplify the data sharing process as much as possible. Secondly, users can access our trained model to perform a rapid screening of their own (unlabeled) data. Best performance is to be expected if the image is cropped to a

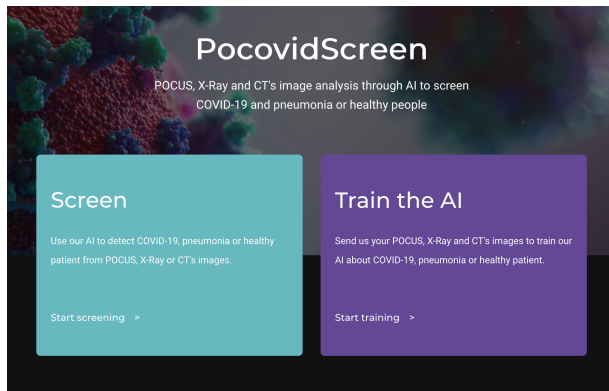

Figure 4: **Preview of our web-service POCVIDScreen.** Users can upload images or videos to contribute to the dataset, or test the model POCVID-Net on their own images.

quadratic section of the relevant part, similarly to our data. Subsequently, the prediction is performed by evaluating all five models trained during cross validation. The output scores are averaged and the predicted class, in conjunction with a probability, is displayed to the user.

In short, we hope that this tool can serve as a starting point which will lead to the development of better prediction models. Our web-service facilitates the process of data collection thus transforming the task into a community effort. Additionally it gives users the opportunity to use our model to infer the class of their own data, so far of course with a preliminary model whose outputs should not be considered of any clinical significance.

6 Discussion

In the current global pandemic, it is as relevant as hardly ever before that the research community pools its expertise to provide solutions in the near future. Our contribution is the exploration of automatizing COVID-19 detection from lung ultrasound imaging in order to provide a quick assessment of the possibility of a person to be infected with COVID-19.

Summary Our first step towards this goal is to release a collection of POCUS images and videos, that were gathered and pre-processed from the referenced sources. The videos are reliably labeled and can be split to generate a dataset of more than a thousand images. We would like to invite researchers to contribute to our database, e.g by pointing to new publications or by making lung ultrasound recordings available. We will constantly update this dataset on: https://github.com/jannisborn/covid19_pocus_ultrasound.

Second, the proposed machine learning model, POCVID-Net, is intended as a proof-of-concept showing the predictive power of the data, as well as the capabilities of a computer vision model to recognize certain patterns in US data as they appear in COVID-19

and pneumonia. Our model, based on a pre-trained convolutional network, was demonstrated a detection accuracy of 89% and a video accuracy of 92%. With a high sensitivity rate of 96% for the COVID-19 class (specificity 79%), we provide evidence that automatic detection of COVID-19 is a promising future endeavour. Despite these encouraging results, readers are reminded that we have presented very preliminary results herein and that we do not claim any diagnostic performance. We also do not consider the detection on US data as a replacement for other test methods and neither as an alternative to extensive training of doctors in the usage of ultrasound for the detection task.

Last, with the presented web service we provide an interface that makes our model publicly available to researchers and hospitals around the world. Most importantly, this interface resembles a user-friendly way to contribute lung ultrasound data to our open-access initiative.

Conclusion

We believe that POCUS can provide a quick, easy and low-cost method to assess the possibility of a SARS-CoV-2 infection. We hope to have opened a branch for automatic detection of COVID-19 from ultrasound data and envision our method as a first step toward an auxiliary tool that can assist medical doctors. In case of a positive first-line examination, further testing is required for corroboration (e.g. CT scan or RT-PCR). Lung ultrasound may not only take a key role in disease diagnosis, but can be utilized to monitor disease evolution through regular checks performed non-invasively and without the need of relocation.

Regarding the patient journey, we envision POCVID-Net as a preliminary test for random screening and a step toward a complementary test to PCR for COVID-19 suspicions. If a patient is suspected of COVID-19, POCUS could be used to assess the presence of lung lesion that might not have clinical repercussions and thus help detecting people at risk of lung complications which would allow to focus in a more dedicated manner on high-risk patients. For random screening, if POCVID-Net identifies the patient with COVID-19 lung symptoms, further tests such as RT-PCR, CT-scan and medical check-up should be conducted. As POCUS devices are easily transportable, this test could take place in a primary care center where a physician or technical specialist can go to perform several screenings and avoid contamination in hospitals. It should be noted that with one device, it is possible to perform 4 to 5 lung screenings per hour, taking into account the time needed for installation and cleaning.

From the machine learning perspectives several improvements to POCVID-Net are possible and should be considered, given more data becomes available. First, an evident improvement of the framework would be to perform inference directly on the videos (e.g. temporal CNNs) instead of the current frame based image analysis. While we did not perform this herein explicitly (due to the lack of sufficient data), we report a promising indication, namely that

the video classification based on a frame-based majority vote improved the error rate by more than 25% (from 89% to 92% accuracy). Secondly, the benefit of pre-training the network on large image databases could be improved by training the model on (non lung) ultrasound samples instead of using ImageNet, a database of real life objects. This pre-training may help detecting ultrasound specific patterns such as B-Lines. In addition, to exploit the higher availability of CT or X-ray scans, transfer learning strategies could be adopted as in [76, 77]. Furthermore, generative models could help to complement the scarce data about COVID-19 as recently proposed in [78].

We aim to extend the functionality of the website in the future, to further encourage the community effort of researchers, doctors and companies to build a dataset of POCUS images that can leverage the predictive power of automatic detection systems, and thereby also the value of ultrasound imaging for COVID-19 in general. If the approach turns out to be successful, we plan to build an app as suggested in [79] that can enable medical doctors to draw inference from their ultrasound images with unprecedented ease, convenience and speed.

Acknowledgements

We would like to thank Jasmin Frieden for help in data processing and Moritz Gruber and J. Leo van Hemmen for feedback on the manuscript.

License

The example images in Figure 1 are available via creative commons license (CC BY-NC 4.0) from: thepocusatlas.com (access date: 17.04.2020).

References

- [1] Qun Li, Xuhua Guan, Peng Wu, Xiaoye Wang, Lei Zhou, Yeqing Tong, Ruiqi Ren, Kathy SM Leung, Eric HY Lau, Jessica Y Wong, et al. Early transmission dynamics in wuhan, china, of novel coronavirus-infected pneumonia. *New England Journal of Medicine*, 2020.
- [2] Zhengtu Li, Yongxiang Yi, Xiaomei Luo, Nian Xiong, Yang Liu, Shaoqiang Li, Ruilin Sun, Yanqun Wang, Bicheng Hu, Wei Chen, et al. Development and clinical application of a rapid igm-igg combined antibody test for sars-cov-2 infection diagnosis. *Journal of medical virology*, 2020.
- [3] Soyoun Kim, Dong-Min Kim, and Baekseung Lee. Insufficient sensitivity of rna dependent rna polymerase gene of sars-cov-2 viral genome as confirmatory test using korean covid-19 cases. 2020.
- [4] Dabiao Chen, Wenxiong Xu, Ziyang Lei, Zhanlian Huang, Jing Liu, Zhiliang Gao, and Liang Peng. Recurrence of positive sars-cov-2 rna in covid-19: A case report. *International Journal of Infectious Diseases*, 2020.
- [5] Jeffrey P Kanne, Brent P Little, Jonathan H Chung, Brett M Elicker, and Loren H Ketani. Essentials for radiologists on covid-19: an update—radiology scientific expert panel, 2020.
- [6] Yicheng Fang, Huangqi Zhang, Jicheng Xie, Minjie Lin, Lingjun Ying, Peipei Pang, and Wenbin Ji. Sensitivity of chest ct for covid-19: comparison to rt-pcr. *Radiology*, page 200432, 2020.
- [7] Tao Ai, Zhenlu Yang, Hongyan Hou, Chenao Zhan, Chong Chen, Wenzhi Lv, Qian Tao, Ziyong Sun, and Liming Xia. Correlation of chest ct and rt-pcr testing in coronavirus disease 2019 (covid-19) in china: a report of 1014 cases. *Radiology*, page 200642, 2020.
- [8] Mahmud Mossa-Basha, Carolyn C Meltzer, Danny C Kim, Michael J Tuite, K Pallav Kolli, and Bien Soo Tan. Radiology department preparedness for covid-19: radiology scientific expert panel. *Radiology*, page 200988, 2020.
- [9] Jean-Eudes Bourcier, Julie Paquet, Mickael Seinger, Emeric Gallard, Jean-Philippe Redonnet, Fouad Cheddadi, Didier Garnier, Jean-Marie Bourgeois, and Thomas Geeraerts. Performance comparison of lung ultrasound and chest x-ray for the diagnosis of pneumonia in the ed. *The American journal of emergency medicine*, 32(2):115–118, 2014.
- [10] Michael S Niederman, Lionel A Mandell, Antonio Anzueto, John B Bass, William A Broughton, G Douglas Campbell, Nathan Dean, Thomas File, Michael J Fine, Peter A Gross, et al. Guidelines for the management of adults with community-acquired pneumonia: diagnosis, assessment of severity, antimicrobial therapy, and prevention. *American journal of respiratory and critical care medicine*, 163(7):1730–1754, 2001.
- [11] MB Weinstock, A Echenique, JW Russell, et al. Chest x-ray findings in 636 ambulatory patients with covid-19 presenting to an urgent care center: a normal chest x-ray is no guarantee. *J Urgent Care Med*, (14 (7)):13–18, 2020.
- [12] O Gehmacher, G Mathis, A Kopf, and M Scheier. Ultrasound imaging of pneumonia. *Ultrasound in medicine & biology*, 21(9):1119–1122, 1995.
- [13] M Gazon, N Eboumbou, MO Robert, P Branche, S Duperret, and JP Viale. Agreement between lung ultrasonography and chest radiography in the intensive care unit. In *Annales francaises d’anesthesie et de reanimation*, volume 30, pages 6–12, 2011.
- [14] Antonio Pagano, Fabio Giuliano Numis, Giuseppe Visone, Concetta Pirozzi, Mario Masarone, Marinella Olibet, Rodolfo Nasti, Fernando Schiraldi, and Fiorella Paladino. Lung ultrasound for diagnosis of pneumonia in emergency department. *Internal and emergency medicine*, 10(7):851–854, 2015.

- [15] Miguel A Chavez, Navid Shams, Laura E Ellington, Neha Naithani, Robert H Gilman, Mark C Steinhoff, Mathuram Santosham, Robert E Black, Carrie Price, Margaret Gross, et al. Lung ultrasound for the diagnosis of pneumonia in adults: a systematic review and meta-analysis. *Respiratory research*, 15(1):50, 2014.
- [16] Yogendra Amatya, Jordan Rupp, Frances M Russell, Jason Saunders, Brian Bales, and Darlene R House. Diagnostic use of lung ultrasound compared to chest radiograph for suspected pneumonia in a resource-limited setting. *International journal of emergency medicine*, 11(1):8, 2018.
- [17] Daniel Lichtenstein, Ivan Goldstein, Eric Mourgeon, Philippe Cluzel, Philippe Grenier, Jean-Jacques Rouby, et al. Comparative diagnostic performances of auscultation, chest radiography, and lung ultrasonography in acute respiratory distress syndrome. *ANESTHESIOLOGY-PHILADELPHIA THEN HAGERSTOWN-*, 100(1):9–15, 2004.
- [18] Jean-Eudes Bourcier, Sergiu Braga, and Didier Garnier. Lung ultrasound will soon replace chest radiography in the diagnosis of acute community-acquired pneumonia. *Current infectious disease reports*, 18(12):43, 2016.
- [19] Danilo Buonsenso, Davide Pata, and Antonio Chiaretti. Covid-19 outbreak: less stethoscope, more ultrasound. *The Lancet Respiratory Medicine*, 2020.
- [20] Gino Soldati, Adrea Smargiassi, Riccardo Inchingolo, Danilo Buonsenso, Tiziano Perrone, Domenica Federica Briganti, Stefano Perlini, Elena Torri, Alberto Mariani, Elisa Eleonora Mossolani, et al. Is there a role for lung ultrasound during the covid-19 pandemic? *Journal of ultrasound in medicine: official journal of the American Institute of Ultrasound in Medicine*, 2020.
- [21] MJ Smith, SA Hayward, SM Innes, and A Miller. Point-of-care lung ultrasound in patients with covid-19—a narrative review. *Anaesthesia*, 2020.
- [22] Soccorsa Sofia, Andrea Boccatonda, Marco Montanari, Michele Spampinato, Damiano D’Ardes, Giulio Cocco, Esterita Accogli, Francesco Cipollone, and Cosima Schiavone. Thoracic ultrasound and sars-covid-19: a pictorial essay. *Journal of Ultrasound*, 04 2020.
- [23] Brittany Pardue Jones, Ee Tein Tay, Inna Elikashvili, Jennifer E Sanders, Audrey Z Paul, Bret P Nelson, Louis A Spina, and James W Tsung. Feasibility and safety of substituting lung ultrasonography for chest radiography when diagnosing pneumonia in children: a randomized controlled trial. *Chest*, 150(1):131–138, 2016.
- [24] New Choice Health. How much does a ct scan cost? <https://www.newchoicehealth.com/ct-scan/cost>, 2018.
- [25] Gino Soldati, Andrea Smargiassi, Riccardo Inchingolo, Danilo Buonsenso, Tiziano Perrone, Domenica Federica Briganti, Stefano Perlini, Elena Torri, Alberto Mariani, Elisa Eleonora Mossolani, et al. Proposal for international standardization of the use of lung ultrasound for covid-19 patients; a simple, quantitative, reproducible method. *Journal of Ultrasound in Medicine*, 2020.
- [26] Feng Shi, Jun Wang, Jun Shi, Ziyang Wu, Qian Wang, Zhenyu Tang, Kelei He, Yinghuan Shi, and Dinggang Shen. Review of artificial intelligence techniques in imaging data acquisition, segmentation and diagnosis for covid-19. *arXiv preprint arXiv:2004.02731*, 2020.
- [27] Anwaar Ulhaq, Asim Khan, Douglas Gomes, and Manoranjan Pau. Computer vision for covid-19 control: A survey. *arXiv preprint arXiv:2004.09420*, 2020.
- [28] Roman Kalkreuth and Paul Kaufmann. Covid-19: A survey on public medical imaging data resources. *arXiv preprint arXiv:2004.04569*, 2020.
- [29] Quoc-Viet Pham, Dinh C Nguyen, Won-Joo Hwang, Pubudu N Pathirana, et al. Artificial intelligence (ai) and big data for coronavirus (covid-19) pandemic: A survey on the state-of-the-arts. 2020.
- [30] Ming-Yen Ng, Elaine YP Lee, Jin Yang, Fangfang Yang, Xia Li, Hongxia Wang, Macy Mei-sze Lui, Christine Shing-Yen Lo, Barry Leung, Pek-Lan Khong, et al. Imaging profile of the covid-19 infection: radiologic findings and literature review. *Radiology: Cardiothoracic Imaging*, 2(1):e200034, 2020.
- [31] Fei Shan+, Yaozong Gao+, Jun Wang, Weiya Shi, Nannan Shi, Miaofei Han, Zhong Xue, Dinggang Shen, and Yuxin Shi. Lung infection quantification of covid-19 in ct images with deep learning. *arXiv preprint arXiv:2003.04655*, 2020.
- [32] Lin Li, Lixin Qin, Zeguo Xu, Youbing Yin, Xin Wang, Bin Kong, Junjie Bai, Yi Lu, Zhenghan Fang, Qi Song, et al. Artificial intelligence distinguishes covid-19 from community acquired pneumonia on chest ct. *Radiology*, page 200905, 2020.
- [33] Linda Wang and Alexander Wong. Covid-net: A tailored deep convolutional neural network design for detection of covid-19 cases from chest radiography images. *arXiv preprint arXiv:2003.09871*, 2020.
- [34] Nanshan Chen, Min Zhou, Xuan Dong, Jieming Qu, Fengyun Gong, Yang Han, Yang Qiu, Jingli Wang, Ying Liu, Yuan Wei, et al. Epidemiological and clinical characteristics of 99 cases of 2019 novel coronavirus pneumonia in wuhan, china: a descriptive study. *The Lancet*, 395(10223):507–513, 2020.
- [35] Chinese Medical Association et al. Radiological diagnosis of new coronavirus infected pneumonitis: expert recommendation from the chinese society of radiology. *Chin J Radiol*, 54(00):E001–E001, 2020.
- [36] Francesca Reali, Giuseppe Francesco Sferazza Papa, Paolo Carlucci, Paola Fracasso, Fabiano Di Marco,

- Marzia Mandelli, Simone Soldi, Enrica Riva, and Stefano Centanni. Can lung ultrasound replace chest radiography for the diagnosis of pneumonia in hospitalized children? *Respiration*, 88(2):112–115, 2014.
- [37] Anne-Sophie Claes, Philippe Clapuyt, Renaud Menten, Nicolas Michoux, and Dana Dumitriu. Performance of chest ultrasound in pediatric pneumonia. *European journal of radiology*, 88:82–87, 2017.
- [38] Cuiping Bao, Xuehuan Liu, Han Zhang, Yiming Li, and Jun Liu. Covid-19 computed tomography findings: A systematic review and meta-analysis. *Journal of the American College of Radiology*, 2020.
- [39] Elaine YP Lee, Ming-Yen Ng, and Pek-Lan Khong. Covid-19 pneumonia: what has ct taught us? *The Lancet Infectious Diseases*, 20(4):384–385, 2020.
- [40] Sana Salehi, Aidin Abedi, Sudheer Balakrishnan, and Ali Gholamrezanezhad. Coronavirus disease 2019 (covid-19): a systematic review of imaging findings in 919 patients. *American Journal of Roentgenology*, pages 1–7, 2020.
- [41] Dawei Wang, Bo Hu, Chang Hu, Fangfang Zhu, Xing Liu, Jing Zhang, Binbin Wang, Hui Xiang, Zhen-shun Cheng, Yong Xiong, et al. Clinical characteristics of 138 hospitalized patients with 2019 novel coronavirus-infected pneumonia in wuhan, china. *Jama*, 323(11):1061–1069, 2020.
- [42] Feng Pan, Tianhe Ye, Peng Sun, Shan Gui, Bo Liang, Lingli Li, Dandan Zheng, Jiazheng Wang, Richard L Hesketh, Lian Yang, et al. Time course of lung changes on chest ct during recovery from 2019 novel coronavirus (covid-19) pneumonia. *Radiology*, page 200370, 2020.
- [43] Jeffrey P Kanne. Chest ct findings in 2019 novel coronavirus (2019-ncov) infections from wuhan, china: key points for the radiologist, 2020.
- [44] Tomás Franquet. Imaging of pulmonary viral pneumonia. *Radiology*, 260(1):18–39, 2011.
- [45] M Castillo. The industry of ct scanning, 2012.
- [46] Matthew J Fiala. A brief review of lung ultrasound in covid-19: Is it useful? *Annals of Emergency Medicine*, 2020.
- [47] Yi Huang, Sihan Wang, Yue Liu, Yaohui Zhang, Chuyun Zheng, Yu Zheng, Chaoyang Zhang, Weili Min, Huihui Zhou, Ming Yu, et al. A preliminary study on the ultrasonic manifestations of peripulmonary lesions of non-critical novel coronavirus pneumonia (covid-19). Available at SSRN 3544750, 2020.
- [48] Qian-Yi Peng, Xiao-Ting Wang, Li-Na Zhang, Chinese Critical Care Ultrasound Study Group, et al. Findings of lung ultrasonography of novel coronavirus pneumonia during the 2019–2020 epidemic. *Intensive Care Medicine*, page 1, 2020.
- [49] Erika Poggiali, Alessandro Dacrema, Davide Bastoni, Valentina Tinelli, Elena Demichele, Pau Mateo Ramos, Teodoro Marcianò, Matteo Silva, Andrea Vercelli, and Andrea Magnacavallo. Can lung us help critical care clinicians in the early diagnosis of novel coronavirus (covid-19) pneumonia? *Radiology*, page 200847, 2020.
- [50] MJ Fiala. Ultrasound in covid-19: a timeline of ultrasound findings in relation to ct. *Clinical Radiology*, 2020.
- [51] Joseph Paul Cohen, Paul Morrison, and Lan Dao. Covid-19 image data collection. *arXiv 2003.11597*, 2020.
- [52] Eduardo Luz, Pedro Lopes Silva, Rodrigo Silva, and Gladston Moreira. Towards an efficient deep learning model for covid-19 patterns detection in x-ray images. *arXiv preprint arXiv:2004.05717*, 2020.
- [53] Lawrence O Hall, Rahul Paul, Dmitry B Goldgof, and Gregory M Goldgof. Finding covid-19 from chest x-rays using deep learning on a small dataset. *arXiv preprint arXiv:2004.02060*, 2020.
- [54] Ali Narin, Ceren Kaya, and Ziyne Pamuk. Automatic detection of coronavirus disease (covid-19) using x-ray images and deep convolutional neural networks. *arXiv preprint arXiv:2003.10849*, 2020.
- [55] Ali Mohammad Alqudah, Shoroq Qazan, Hiam Alquran, Isam Abu Qasmieh, and Amin Alqudah. Covid-2019 detection using x-ray images and artificial intelligence hybrid systems.
- [56] Jianpeng Zhang, Yutong Xie, Yi Li, Chunhua Shen, and Yong Xia. Covid-19 screening on chest x-ray images using deep learning based anomaly detection. *arXiv preprint arXiv:2003.12338*, 2020.
- [57] Asmaa Abbas, Mohammed M Abdelsamea, and Mohamed Medhat Gaber. Classification of covid-19 in chest x-ray images using detrac deep convolutional neural network. *arXiv preprint arXiv:2003.13815*, 2020.
- [58] Syed Usama Khalid Bukhari, Syed Safwan Khalid Bukhari, Asmara Syed, and SYED SAJID HUSSAIN SHAH. The diagnostic evaluation of convolutional neural network (cnn) for the assessment of chest x-ray of patients infected with covid-19. *medRxiv*, 2020.
- [59] Muhammad Farooq and Abdul Hafeez. Covid-resnet: A deep learning framework for screening of covid19 from radiographs. *arXiv preprint arXiv:2003.14395*, 2020.
- [60] Parnian Afshar, Shahin Heidarian, Farnoosh Naderkhani, Anastasia Oikonomou, Konstantinos N Plataniotis, and Arash Mohammadi. Covid-caps: A capsule network-based framework for identification of covid-19 cases from x-ray images. *arXiv preprint arXiv:2004.02696*, 2020.
- [61] Jinyu Zhao, Yichen Zhang, Xuehai He, and Pengtao Xie. Covid-ct-dataset: A ct scan dataset about covid-19. *arXiv preprint arXiv:2003.13865*, 2020.

- [62] Laure Wynants, Ben Van Calster, Marc MJ Bonten, Gary S Collins, Thomas PA Debray, Maarten De Vos, Maria C Haller, Georg Heinze, Karel GM Moons, Richard D Riley, et al. Prediction models for diagnosis and prognosis of covid-19 infection: systematic review and critical appraisal. *bmj*, 369, 2020.
- [63] Shuai Wang, Bo Kang, Jinlu Ma, Xianjun Zeng, Mingming Xiao, Jia Guo, Mengjiao Cai, Jingyi Yang, Yaodong Li, Xiangfei Meng, et al. A deep learning algorithm using ct images to screen for corona virus disease (covid-19). *medRxiv*, 2020.
- [64] Xiaowei Xu, Xiangao Jiang, Chunlian Ma, Peng Du, Xukun Li, Shuangzhi Lv, Liang Yu, Yanfei Chen, Junwei Su, Guanqing Lang, et al. Deep learning system to screen coronavirus disease 2019 pneumonia. *arXiv preprint arXiv:2002.09334*, 2020.
- [65] Feng Shi, Liming Xia, Fei Shan, Dijia Wu, Ying Wei, Huan Yuan, Huiting Jiang, Yaozong Gao, He Sui, and Dinggang Shen. Large-scale screening of covid-19 from community acquired pneumonia using infection size-aware classification. *arXiv preprint arXiv:2003.09860*, 2020.
- [66] Ying Song, Shuangjia Zheng, Liang Li, Xiang Zhang, Xiaodong Zhang, Ziwang Huang, Jianwen Chen, Huiying Zhao, Yusheng Jie, Ruixuan Wang, et al. Deep learning enables accurate diagnosis of novel coronavirus (covid-19) with ct images. *medRxiv*, 2020.
- [67] Yu-Huan Wu, Shang-Hua Gao, Jie Mei, Jun Xu, Deng-Ping Fan, Chao-Wei Zhao, and Ming-Ming Cheng. Jcs: An explainable covid-19 diagnosis system by joint classification and segmentation. *arXiv preprint arXiv:2004.07054*, 2020.
- [68] Ophir Gozes, Maayan Frid-Adar, Hayit Greenspan, Patrick D Browning, Huangqi Zhang, Wenbin Ji, Adam Bernheim, and Eliot Siegel. Rapid ai development cycle for the coronavirus (covid-19) pandemic: Initial results for automated detection & patient monitoring using deep learning ct image analysis. *arXiv preprint arXiv:2003.05037*, 2020.
- [69] Jun Chen, Lianlian Wu, Jun Zhang, Liang Zhang, Dexin Gong, Yilin Zhao, Shan Hu, Yonggui Wang, Xiao Hu, Biqing Zheng, et al. Deep learning-based model for detecting 2019 novel coronavirus pneumonia on high-resolution computed tomography: a prospective study. *medRxiv*, 2020.
- [70] Karen Simonyan and Andrew Zisserman. Very deep convolutional networks for large-scale image recognition. In *International Conference on Learning Representations*, 2015.
- [71] Nitish Srivastava, Geoffrey Hinton, Alex Krizhevsky, Ilya Sutskever, and Ruslan Salakhutdinov. Dropout: a simple way to prevent neural networks from overfitting. *The journal of machine learning research*, 15(1):1929–1958, 2014.
- [72] Sergey Ioffe and Christian Szegedy. Batch normalization: Accelerating deep network training by reducing internal covariate shift. *arXiv preprint arXiv:1502.03167*, 2015.
- [73] Diederik P Kingma and Jimmy Ba. Adam: A method for stochastic optimization. *arXiv preprint arXiv:1412.6980*, 2014.
- [74] Kaiming He, Xiangyu Zhang, Shaoqing Ren, and Jian Sun. Deep residual learning for image recognition. In *Proceedings of the IEEE conference on computer vision and pattern recognition*, pages 770–778, 2016.
- [75] Barret Zoph, Vijay Vasudevan, Jonathon Shlens, and Quoc V Le. Learning transferable architectures for scalable image recognition. In *Proceedings of the IEEE conference on computer vision and pattern recognition*, pages 8697–8710, 2018.
- [76] Md Zahangir Alom, MM Shaifur Rahman, Mst Shamima Nasrin, Tarek M Taha, and Vijayan K Asari. Covid_mtnet: Covid-19 detection with multi-task deep learning approaches. *arXiv*, pages arXiv–2004, 2020.
- [77] Ioannis D Apostolopoulos and Tzani A Mpesiana. Covid-19: automatic detection from x-ray images utilizing transfer learning with convolutional neural networks. *Physical and Engineering Sciences in Medicine*, page 1, 2020.
- [78] Mohamed Loey, Florentin Smarandache, and Nour Eldeen M Khalifa. Within the lack of covid-19 benchmark dataset: A novel gan with deep transfer learning for corona-virus detection in chest x-ray images. 2020.
- [79] Xin Li and Dongxiao Zhu. Covid-xpert: An ai powered population screening of covid-19 cases using chest radiography images. *arXiv preprint arXiv:2004.03042*, 2020.

Appendices

A Details on the dataset

We would like to acknowledge the following contributions from US videos from [Radiopaedia](#) (access date: 17.04.2020):

- ‘Pneumonia - ultrasound’ from Dr. David Carroll
- ‘Normal anterior lung (ultrasound)’ from Dr. David Carroll

The following table presents details of the utilized videos, including source, meta information (length, size, frame rate) and comments from medical experts.

Filename	URL (Video Name)	Comments from web site	Comments from our MDs	Frame rate	Resolution	Length (frames)
Cov-Butterfly-Skip Lesion.mp4	https://www.butterflynetwork.com/covid19/covid-19-ultrasound-gallery (Skip Lesion (44sec) -Category :Other)		no effusion, pleural irregularities, B-lines and areas without either B-lines nor A-lines : those areas are not properly consolidated yet but are no normal lung anymore	30.0	498x542	1306
Cov-Butterfly-COVID Lung 1.mp4	https://www.butterflynetwork.com/covid19/covid-19-ultrasound-gallery (Confluent B Lines (27 sec))		B-lines	30.0	496x484	818
Cov-Atlas+(44).gif	http://www.thepocusatlas.com/covid19-1/m2ra6cg22od32eryxmdr7im3qgw714	Confluent B lines associated with thickening and irregularity of the pleural line. A thin parapneumonic effusion can also be appreciated	consolidated	10.0	145x145	41
Cov-Atlas+(45).gif	http://www.thepocusatlas.com/covid19-1/3ytz1el5hly8cq6jigpy0y4irdmy1v	Patchy B lines associated with thickening and irregularity of the pleural line	Pleural irregularities	10.0	180x180	21
Cov-Atlas-Day+2.gif	http://www.thepocusatlas.com/covid19 (Day2)	small bilateral pleural effusion, thickened pleural line and basal b lines	moderate effusion, B-lines, still cannot be sure about consolidation	10.0	142x142	83
Cov-Atlas-Day+4.gif	http://www.thepocusatlas.com/covid19 (Day4)	Right side on resolution, left side a more thickened pleural line+2 subpleural consolidations	Minimal to moderate effusion, pleural thickening, probably some underlying consolidation	10.0	230x230	40
Cov-clarius.gif	https://clarius.com/clinical-utility-and-technique-for-lung-ultrasound-in-covid-19-cases/ (first video on this website, video from Twitter)	B lines with variable appearance, including focal, multifocal, and confluent	B-lines	10.0	313x313	104
Cov-Butterfly-Confluent B Lines.mp4	https://www.butterflynetwork.com/covid19/covid-19-ultrasound-gallery (Confluent B Lines (23 sec)-deleted from the website)		Minimal effusion, pleural irregularities, lots of B-lines	30.0	484x604	700
Cov-grepmed-bliness-pocus-.mp4	https://www.grepmed.com/images/7415	Scanning COVID-19 everyday.. but not all the B-lines confirm and not all the asymptomatic positives have no pneumonia	minimal effusion, lots of B-lines, no consolidation, fast breathing	20.0	395x359	206
Cov-grepmed2.mp4	https://www.grepmed.com/images/7410	Here's an example from an intensivist caring for COVID-19 patients. Note the B-lines and areas of spared pleura.	minimal effusion, lots of B-lines, no consolidation, fast breathing (if the video is real time)	33.0	256x228	295
Cov-clarius3.mp4	https://clarius.com/clinical-utility-and-technique-for-lung-ultrasound-in-covid-19-cases/ (third video on this website, video from Twitter)	Larger consolidations with occasional air bronchograms	consolidated	25.0	1080x1080	295
Pneu-Atlas-pneumonia.gif	http://www.thepocusatlas.com/ (Classic Findings in Pneumonia)		pleural effusion, a delimited area of consolidation in the middle and B-lines on the right side of the image	10.0	208x208	59
pneu-everyday.gif	https://everydayultrasound.com/blog/category/Pneumonia	In the clip, you can see liver parenchyma to the R of the screen and consolidated lung to the left.	Heavily consolidated, pleural effusion, really deep field of view. Quality of images different than most of the others	10.0	372x372	62
pneu-grep-6.gif	https://www.grepmed.com/images/5721/airbronchogram-pulmonary-pneumonia-clinical-pocus-lung		Consolidated	8.0	197x197	45
Pneu-grep-pneumonia1.mp4	https://www.grepmed.com/images/6903	Here there is consolidation in the distribution of large bronchi, and subtle dynamic air bronchograms	Consolidated	25.0	202x221	150
Pneu-grep-pneumonia2.mp4	https://www.grepmed.com/images/6876	When lung looks like liver, it's never a good thing. Multiple air bronchograms seen	Low-fi consolidation	30.0	311x321	418
Pneu-grep-pneumonia4.mp4	https://www.grepmed.com/images/6431	Pneumonia with irregular step ladder or "shred sign" on Lung Ultrasound	Low-fi consolidation	33.0	317x302	149
pneu-radiopaedia.mp4	https://radiopaedia.org/cases/pneumonia-ultrasound-1		Consolidated	30.0	221x236	223
Reg-Atlas-lungcurtain.gif	http://www.thepocusatlas.com/ (Lung Curtain)		Normal lung + Interface with liver	10.0	212x212	60
Reg-Atlas.gif	http://www.thepocusatlas.com/ (Improve Lung Sliding Visualization)		Normal lung	10.0	250x250	59
Reg-bcpocus.gif	https://www.bcpocus.ca/organscans/pneumonia/		I approve the classification made on the website	10.0	374x374	61

Reg-Butterfly-Normal Lung A lines.mp4	https://www.butterflynetwork.com/covid19/covid-19-ultrasound-gallery (Normal Lung A lines)			30.0	490x536	733
Reg-NormalLungs.mp4	https://radiopaedia.org/cases/normal-anterior-lung-ultrasound-1		Normal lung	25.0	148x141	131
Reg-Youtube.mp4	https://www.youtube.com/watch?v=VzgX9ihnmec		1'20 normal lung, 1'33 B lines (but non-Covid related), 1'50 à G noraml, à D B-lines, 3'44 lignes B. We used 1'20 normal lung video	30.0	864x664	172
Cov-Atlas-(43).gif	http://www.thepocusatlas.com/covid19-1/ru6w5sgju1zn21jraypm2pfm0h6uf	Confluent B lines associates with a small subpleural consolidation	Pleural irregularities, lots of B-lines	10.0	163x163	39
Cov-Atlas-Day+1.gif	http://www.thepocusatlas.com/covid19 (Day1)	No lung US abnormalities	No effusion, clear consolidation in one part of the lung. We can see the limits of the pneumonia (consolidated) surrounded by healthy lung!	10.0	408x408	33
Cov-Atlas-Day+3.gif	http://www.thepocusatlas.com/covid19 (Day3)	small bilateral pleural effusion, thickened pleural line and basal B lines	moderate effusion, probable consolidation	10.0	240x240	40
Pneu-Atlas-pneumonia-AirBronch.gif	http://www.thepocusatlas.com/ (Dynamic Air Bronchograms in Pneumonia)		consolidated	10.0	341x341	40
pneu-grep-7.gif	https://www.grepmed.com/images/1304/airbronchograms-pneumonia-sonostuff-clinical-effusion-pocus-lung	Pneumonia with Air Bronchograms, Effusion	heavily consolidated	16.0	118x118	48
Pneu-grep-pneumonia3.mp4	https://www.grepmed.com/images/6439		Low-fi consolidation	33.0	342x354	112
Reg-Atlas-alines.gif	http://www.thepocusatlas.com/ (A-Lines-Normal Lung)			10.0	165x165	60
Reg-Grep-Alines.mp4	https://www.grepmed.com/images/7408	Normal Pleural Lines on Lung Ultrasound	Low quality image: poorly executed echography	25.0	421x355	85
Reg-Grep-Normal.gif	https://www.grepmed.com/images/5325	Normal horizontal repetitive artifacts	Normal lung	10.0	391x391	33
Reg-nephropocus.mp4	https://nephropocushome.files.wordpress.com/2019/07/a-lines-titled.gif		Low resolution, bad quality	23.0	302x256	73
Pneu-Atlas-pneumonia2.gif	http://www.thepocusatlas.com/lung/air-bronchograms	Dynamic air bronchograms represent air bubbles moving up and down airways surrounded by alveolar consolidation	consolidated	10.0	327x327	40
Pneu-grep-shredsign-consolidation.mp4	https://www.grepmed.com/images/7583	Shred sign in patient with non-translobar consolidation. Phased array probe used	Consolidation, at the end of the clip, we can see the hearth in the background	24.0	1080x1080	240
Pneu-grep-bacterial-hepatization-clinical.mp4	https://www.grepmed.com/images/7582	"Hepaticization" with fluid bronchograms and dynamic air bronchograms in patient with lobar consolidation due to bacterial pneumonia	Consolidation	24.0	1080x1080	240
Pneu-grep-pulmonary-pneumonia.mp4	https://www.grepmed.com/images/6952	Pneumonia with fluid and dynamic air bronchograms on Lung POCUS	Consolidation	24.0	1080x1080	144
Cov-grep-7543.mp4	https://www.grepmed.com/images/7543	2 zones looked like this, the rest A-lines. Dx infectious and with Hx covid suspect. Subpleural consolidation and B-lines in posterior L upper lung field and R mid axillary	Mostly normal lung, some B lines	24.0	1080x1080	72
Cov-grep-7525.mp4	https://www.grepmed.com/images/7525	POCUS in primary care in Madrid - Making decisions with lung ultrasound in COVID19 patients with auscultation and normal oxygen saturation. Change attitude if there is lung involvement	B lines, pleura irregularity, pleural thickening	24.0	1080x1080	72
Cov-grep-7511.mp4	https://www.grepmed.com/images/7511	B-Lines and Thickened Pleura and Subpleural Consolidations	Agree with the website description	24.0	1080x1080	192
Cov-grep-7510.mp4	https://www.grepmed.com/images/7510	B-Lines and Pleural Thickening	Poor image, high compression artefact. But I agree with the description	24.0	1080x1080	192
Cov-grep-7507.mp4	https://www.grepmed.com/images/7507	Initially PCR negative with compatible symptoms, normal xray. Clinically worsened in 48h and repeat PCR positive	B lines, pleura irregularity, pleural thickening	24.0	1080x1080	120
Cov-grep-7505.mp4	https://www.grepmed.com/images/7505		B lines, pleural effusion, pleural thickening	24.0	1080x1080	144

Cov-grep-7453.mp4	https://www.grepmed.com/images/7453	Normal pleura adjacent to thickened pleura with focal B lines and a small subpleural consolidation	Normal pleura adjacent to thickened pleura with focal B lines. Not sure about the consolidation but poor technique	24.0	1080x1080	240
Cov-Atlas-suspectedCovid.gif	http://www.thepocusatlas.com/covid19-1/lung-us-findings-in-hypoxic-patient-with-suspected-covid19	Lung US in Hypoxic Patient with suspected Covid-19	Minimal pleural thickening, few B-lines	24.0	1080x1080	96
Reg-Butterfly-Normal Lung_Example 2.mp4	https://www.butterflynetwork.com/covid-19#lungfindings (Normal Lung example 2)		normal	24.0	1080x1080	96
Cov-Butterfly-Coalescing B lines.mp4	https://www.butterflynetwork.com/covid19/covid-19-ultrasound-gallery (name in video name)		B-lines and pleural irregularities	24.0	1080x1080	72
Cov-Butterfly-Confluent B lines_Example 2.mp4	https://www.butterflynetwork.com/covid19/covid-19-ultrasound-gallery (name in video name)		B-lines	24.0	1080x1080	96
Cov-Butterfly-Consolidation with Air Bronchograms.mp4	https://www.butterflynetwork.com/covid19/covid-19-ultrasound-gallery (name in video name)		B-lines	24.0	1080x1080	504
Cov-Butterfly-Consolidation.mp4	https://www.butterflynetwork.com/covid19/covid-19-ultrasound-gallery (name in video name)		consolidation and pleural thickening pleural lines and pleural irregularities	24.0	1080x1080	144
Cov-Butterfly-Consolidation_Example 2.mp4	https://www.butterflynetwork.com/covid19/covid-19-ultrasound-gallery (name in video name)		Consolidation	24.0	1080x1080	120
Cov-Butterfly-Consolidation_Example 3.mp4	https://www.butterflynetwork.com/covid19/covid-19-ultrasound-gallery (name in video name)		consolidation and pleural thickening pleural lines and pleural irregularities	24.0	1080x1080	96
Cov-Butterfly-Consolidation_Example 5.mp4	https://www.butterflynetwork.com/covid19/covid-19-ultrasound-gallery (name in video name)		With the breathing movement, the lung moves and we see in the middle of the video more healthy lung than sick lung	24.0	1080x1080	120
Cov-Butterfly-Irregular Pleura and Coalescent B-lines.mp4	https://www.butterflynetwork.com/covid19/covid-19-ultrasound-gallery (name in video name)		B-lines and pleural irregularities	24.0	1080x1080	120
Cov-Butterfly-Irregular Pleura with Confluent B-lines.mp4	https://www.butterflynetwork.com/covid19/covid-19-ultrasound-gallery (name in video name)		B-lines and pleural irregularities	24.0	1080x1080	96
Cov-Butterfly-Irregular Pleura with Multiple B lines.mp4	https://www.butterflynetwork.com/covid19/covid-19-ultrasound-gallery (name in video name)		B-lines and pleural irregularities	24.0	1080x1080	552
Cov-Butterfly-Irregular Pleura with Trace Effusion.mp4	https://www.butterflynetwork.com/covid19/covid-19-ultrasound-gallery (name in video name)		Pleural irregularities	24.0	1080x1080	96
Cov-Butterfly-Irregular Pleural Line.mp4	https://www.butterflynetwork.com/covid19/covid-19-ultrasound-gallery (name in video name)		B lines and pleural irregularities	24.0	1080x1080	96
Cov-Butterfly-Irregular Pleural Line_Example 2.mp4	https://www.butterflynetwork.com/covid19/covid-19-ultrasound-gallery (name in video name)		B lines and pleural irregularities	24.0	1080x1080	96
Cov-Butterfly-Patchy B lines with Sparing.mp4	https://www.butterflynetwork.com/covid19/covid-19-ultrasound-gallery (name in video name)		B-lines	24.0	1080x1080	120
Cov-Butterfly-Subpleural Basal Consolidation.mp4	https://www.butterflynetwork.com/covid19/covid-19-ultrasound-gallery (name in video name)		B-lines	24.0	1080x1080	120
Cov-Butterfly-Subpleural Basal Consolidation_Example 2.mp4	https://www.butterflynetwork.com/covid19/covid-19-ultrasound-gallery (name in video name)		B-lines	24.0	1080x1080	96